MPO STAINING DEMONSTRATES MYELOBLAST



DIRECTED BY M.AZAD



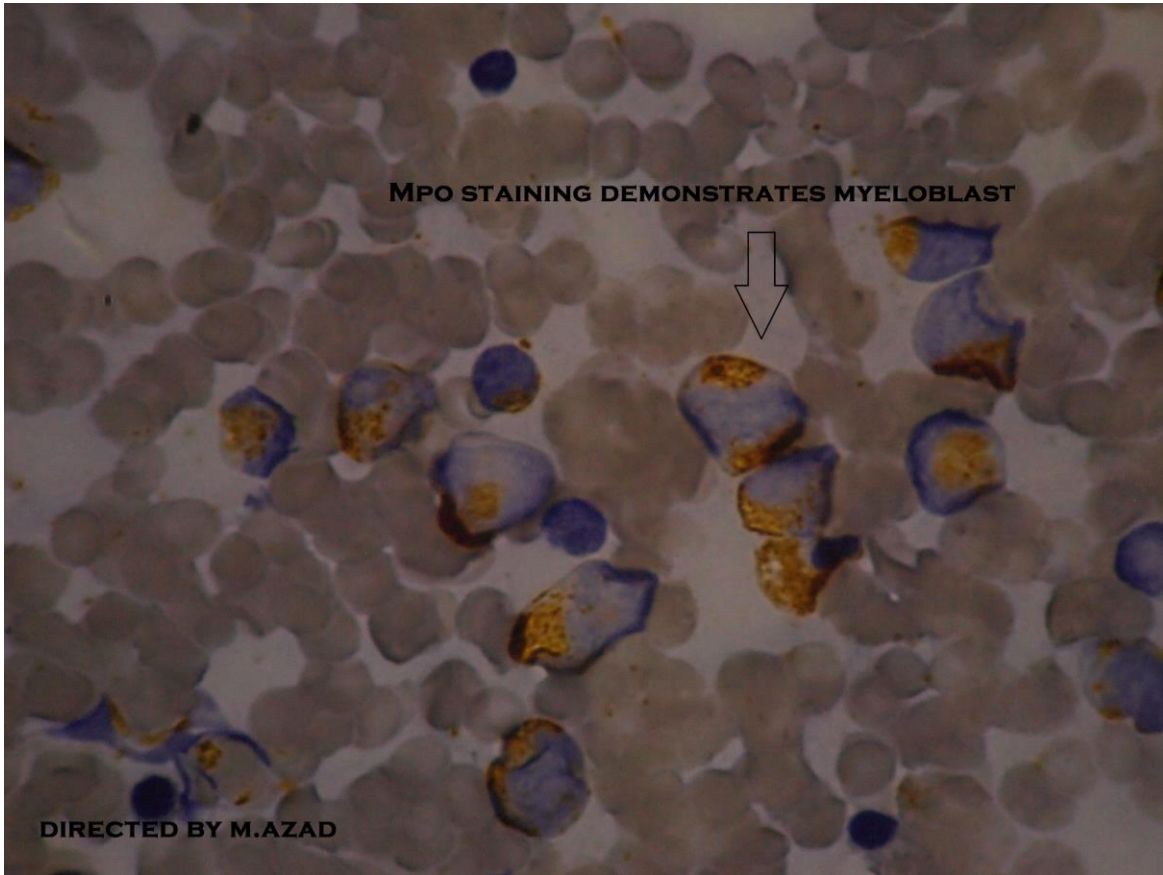

**NON-SPECIFIC STERASE STAINING
DEMONSTRATES MONOBLAST**

DIRECTED BY M.AZAD

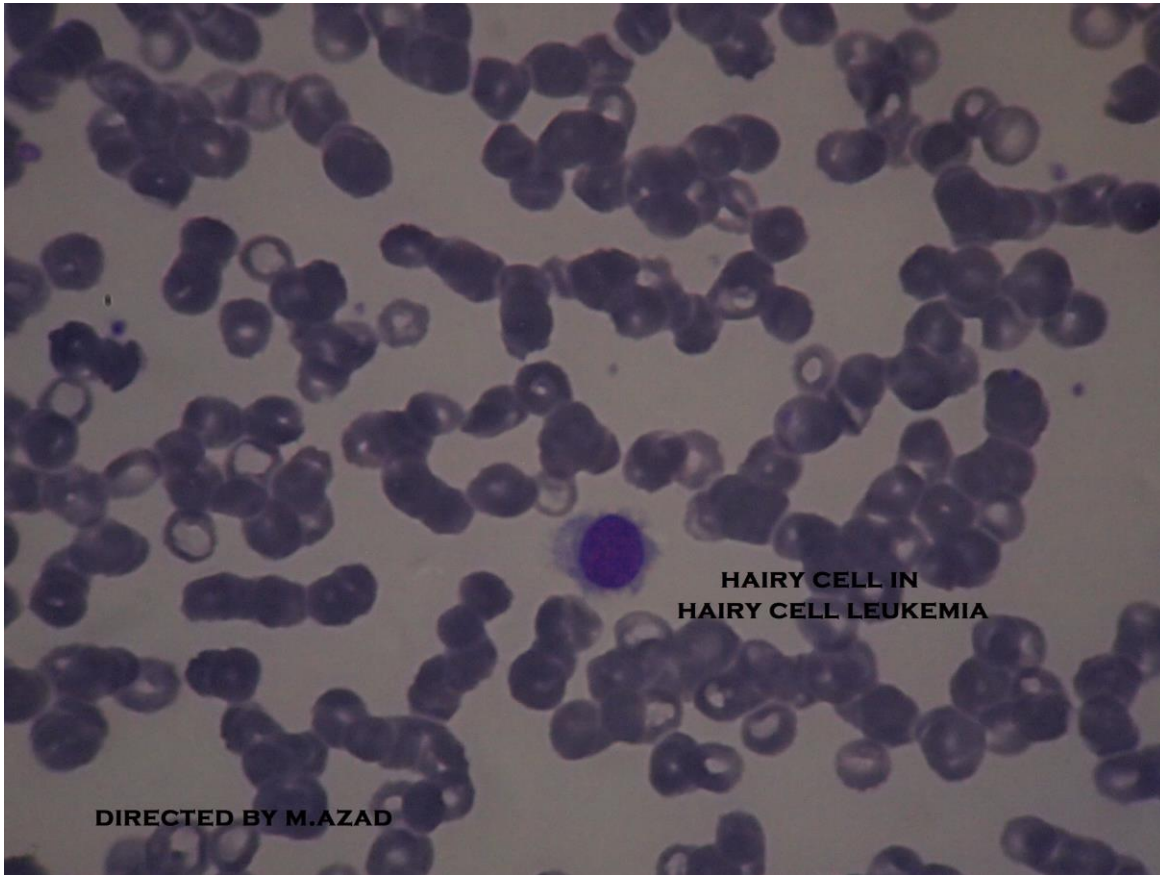

**HAIRY CELL IN
HAIRY CELL LEUKEMIA**

DIRECTED BY M.AZAD







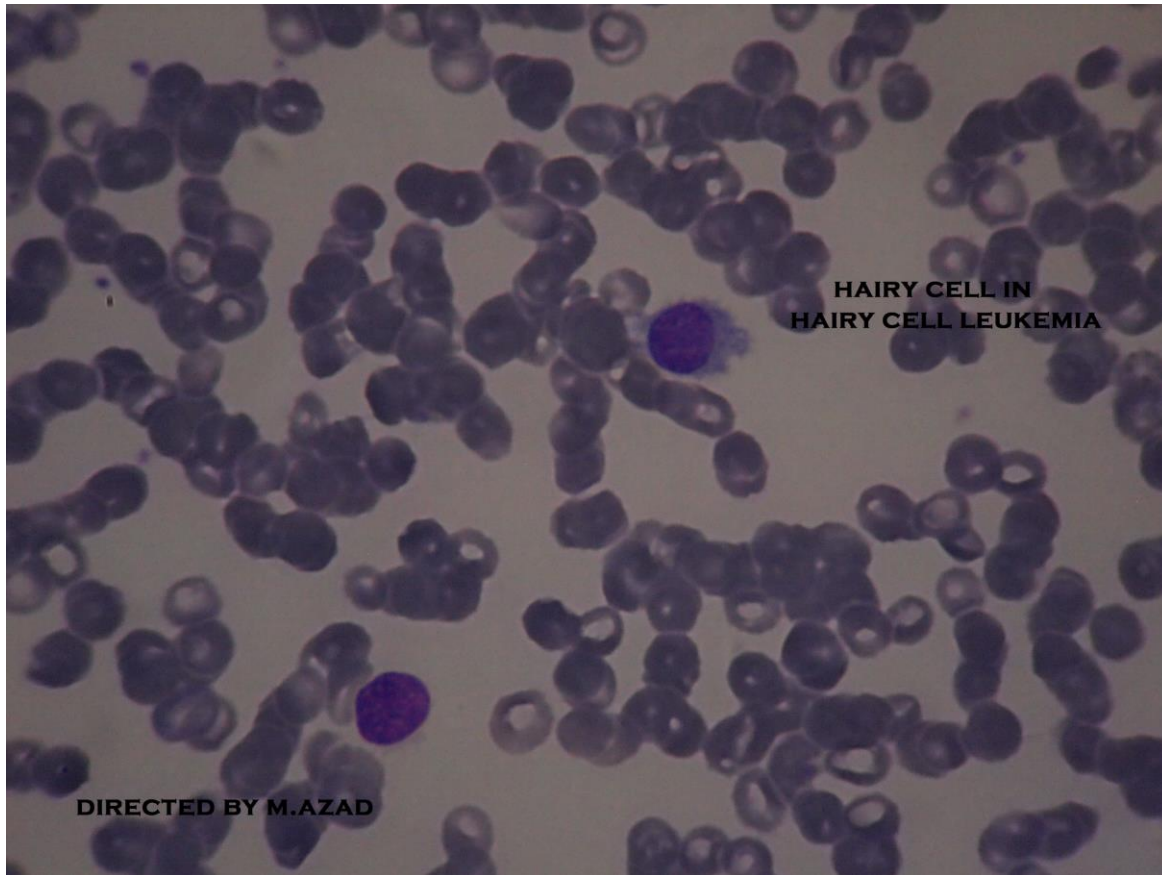

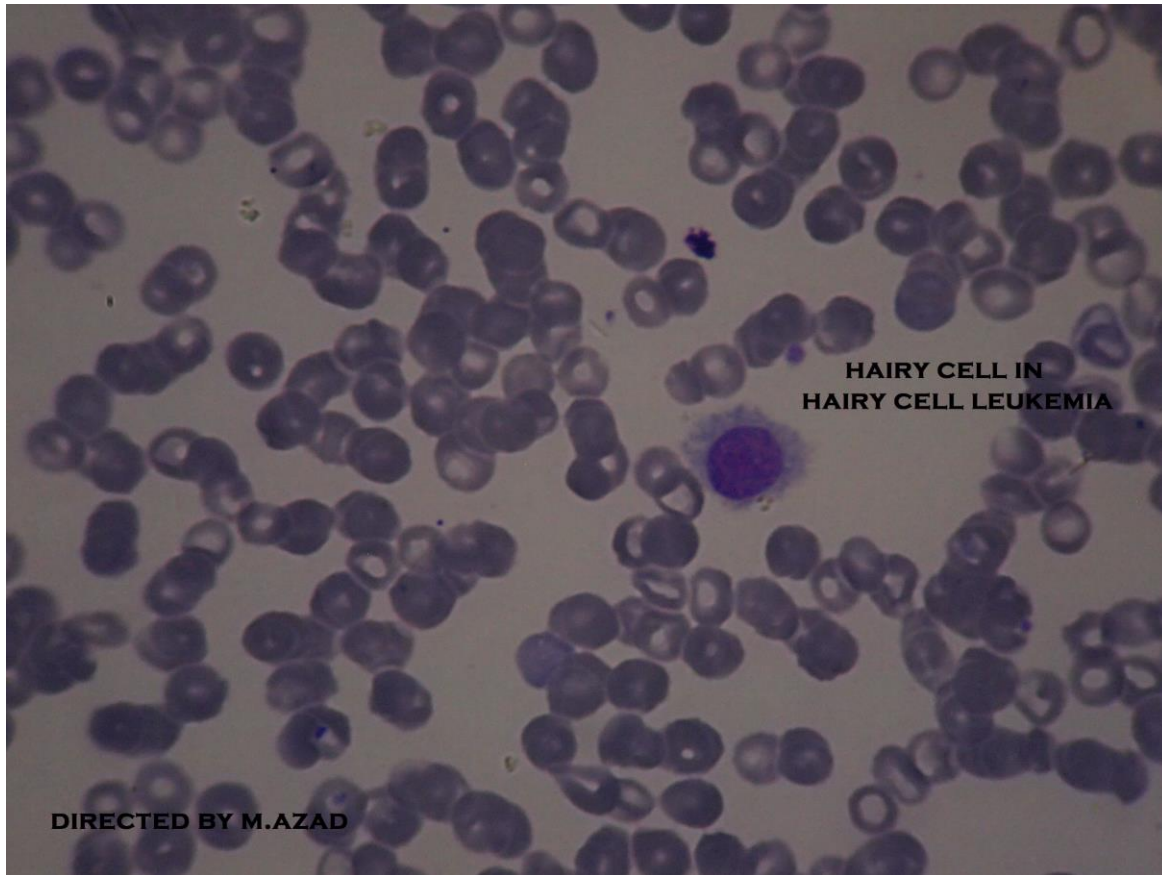

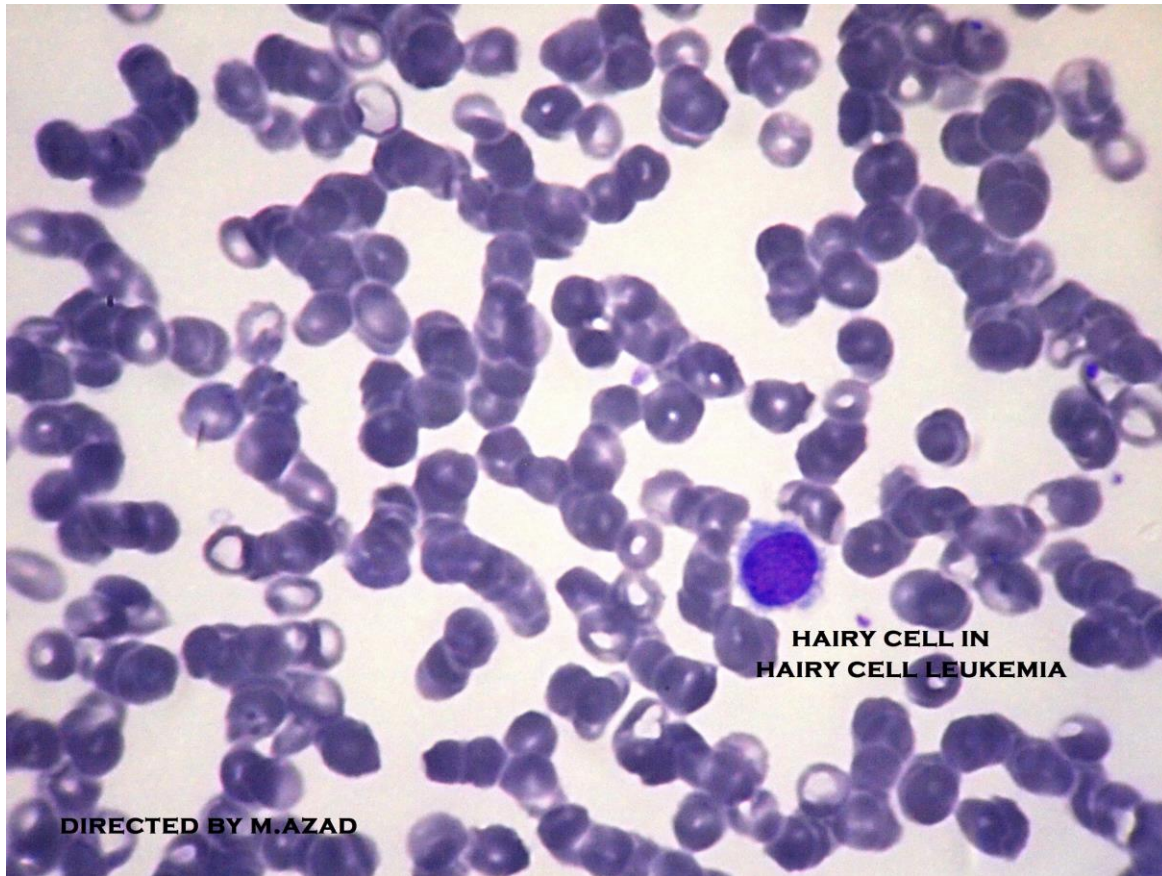

**HAIRY CELL IN
HAIRY CELL LEUKEMIA**

DIRECTED BY M.AZAD

**HAIRY CELL IN
HAIRY CELL LEUKEMIA**



DIRECTED BY M.AZAD

**MEGAKARIOBLAST
WITH BLEB IN M7**



DIRECTED BY M.AZAD

**M7 PREPERAL
BLOOD SMEAR**

