

BASKET CELL IN ALL PATIENT

DIRECTED BY M.AZAD

**NORMOBLAST
ORTHOCHROMATOPHILIC**

**ATYPICAL
LYMPHOCYTE**

DIRECTED BY M.AZAD





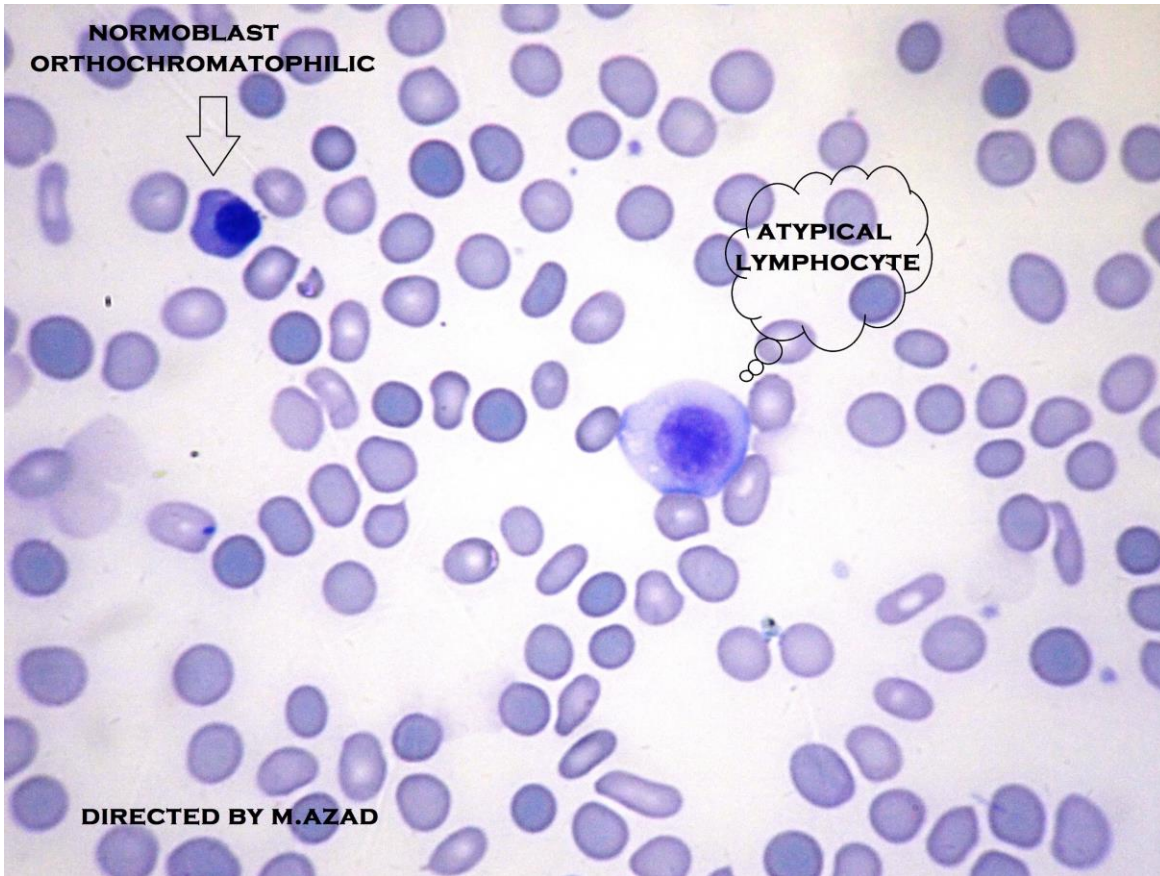

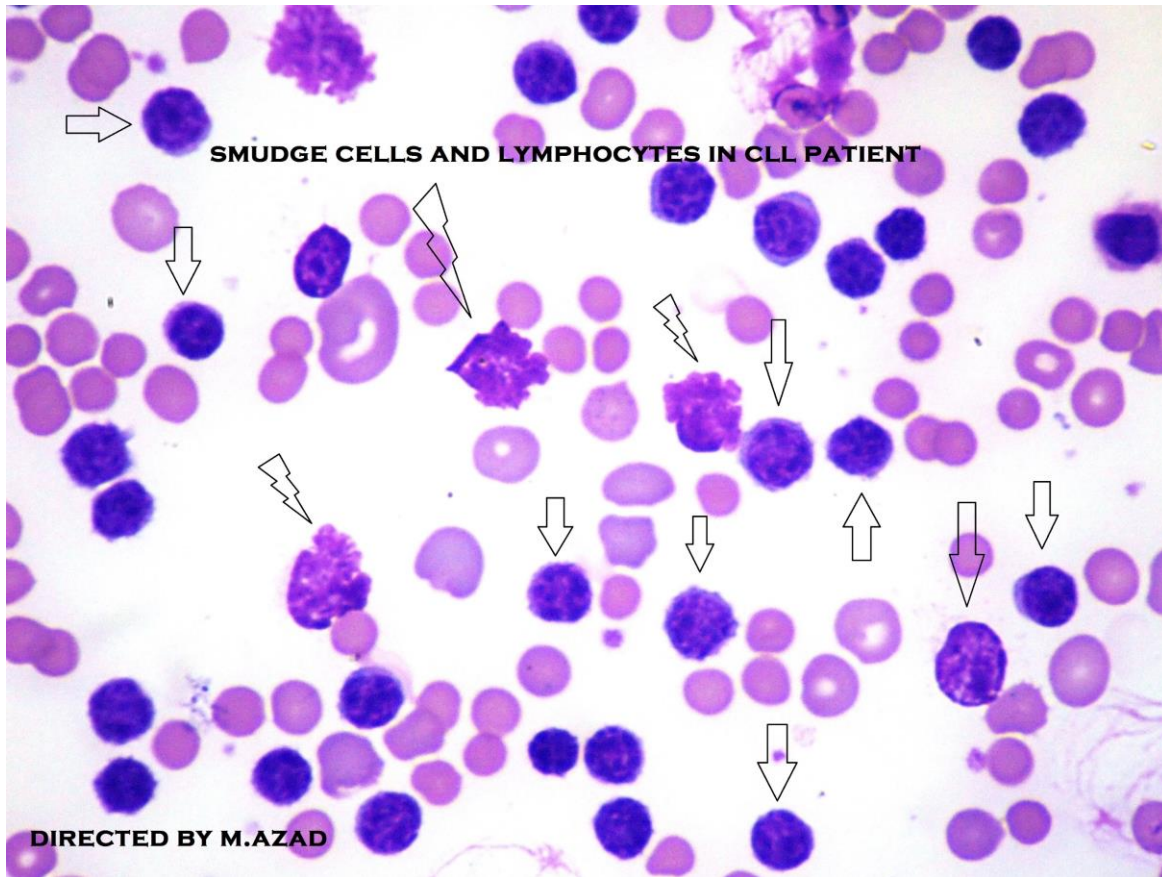

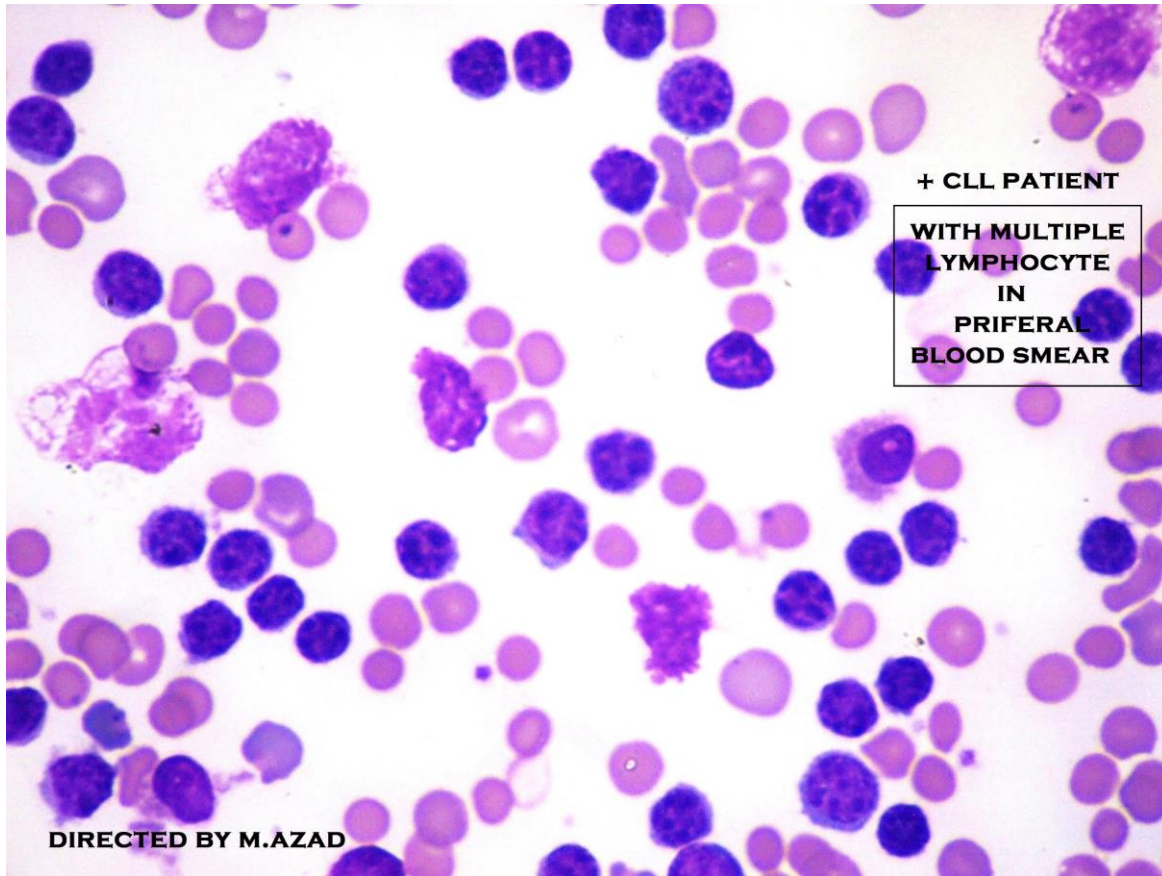

+ CLL PATIENT

**WITH MULTIPLE
LYMPHOCYTE
IN
PRIFERAL
BLOOD SMEAR**

DIRECTED BY M.AZAD

**PLASMA CELL IN
PREPHERAL BLOOD SMEAR**



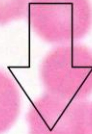

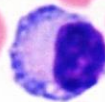

DIRECTED BY M.AZAD

**PLASMA CELL IN
PREPERAL BLOOD SMEAR**



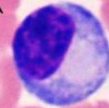

DIRECTED BY M.AZAD

PLASMA CELL LEUKEMIA

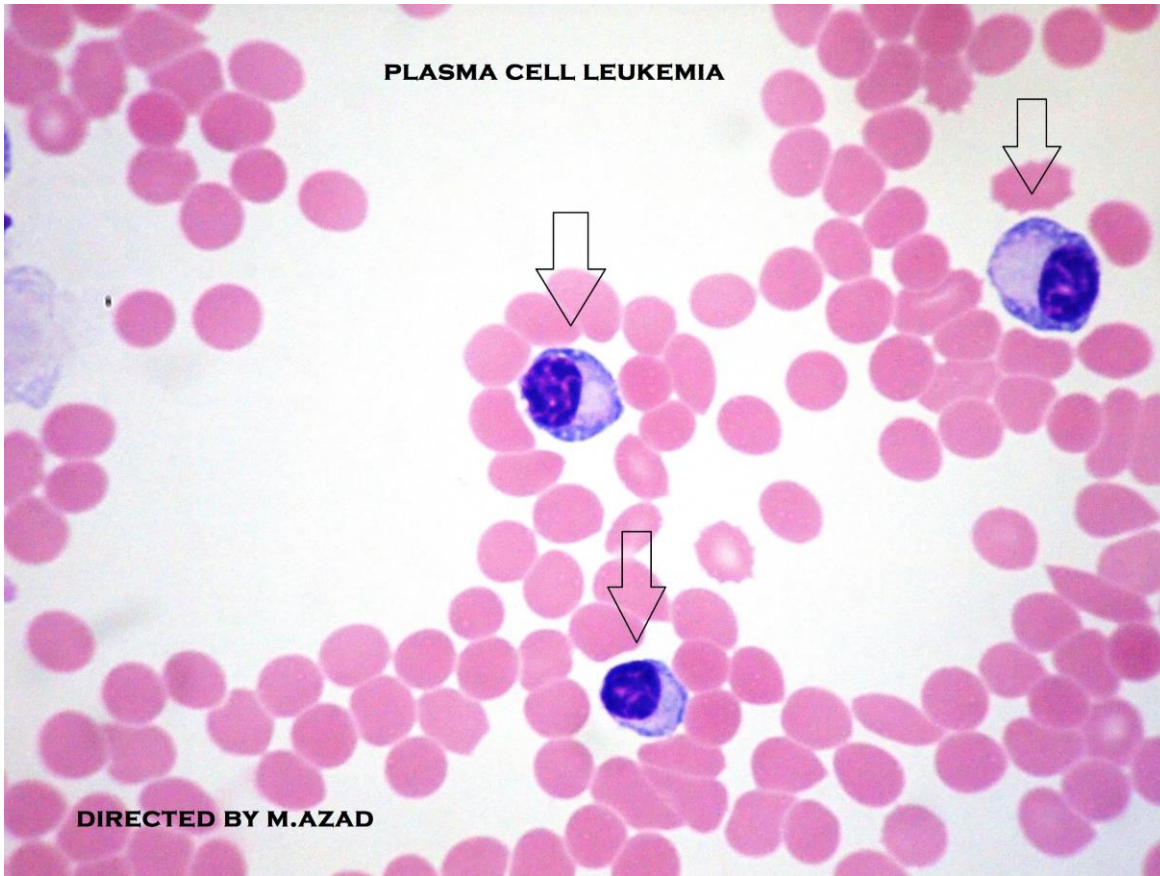

DIRECTED BY M.AZAD

**DIS MORPHOUS PLASMA CELLS
(MYELOMA CELLS)
IN MULTIPLE MYELOMA**



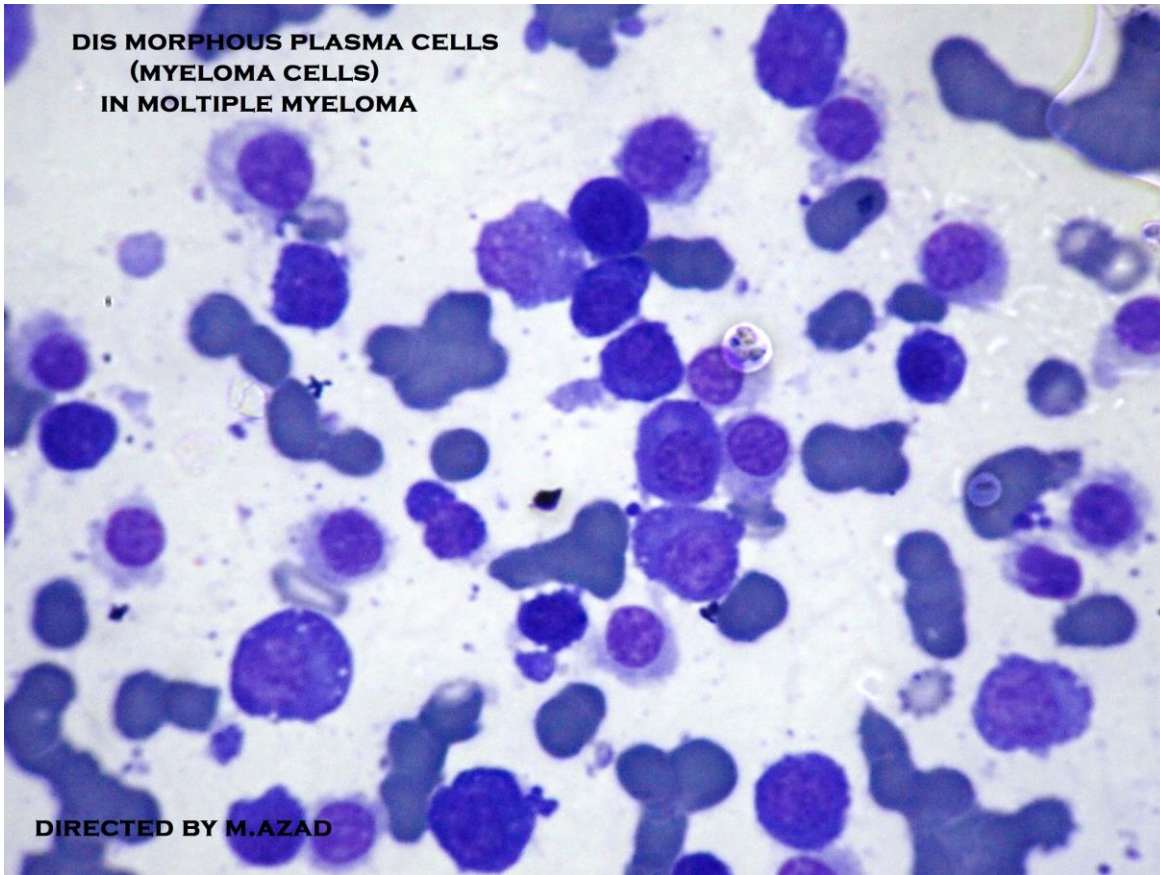

DIRECTED BY M.AZAD



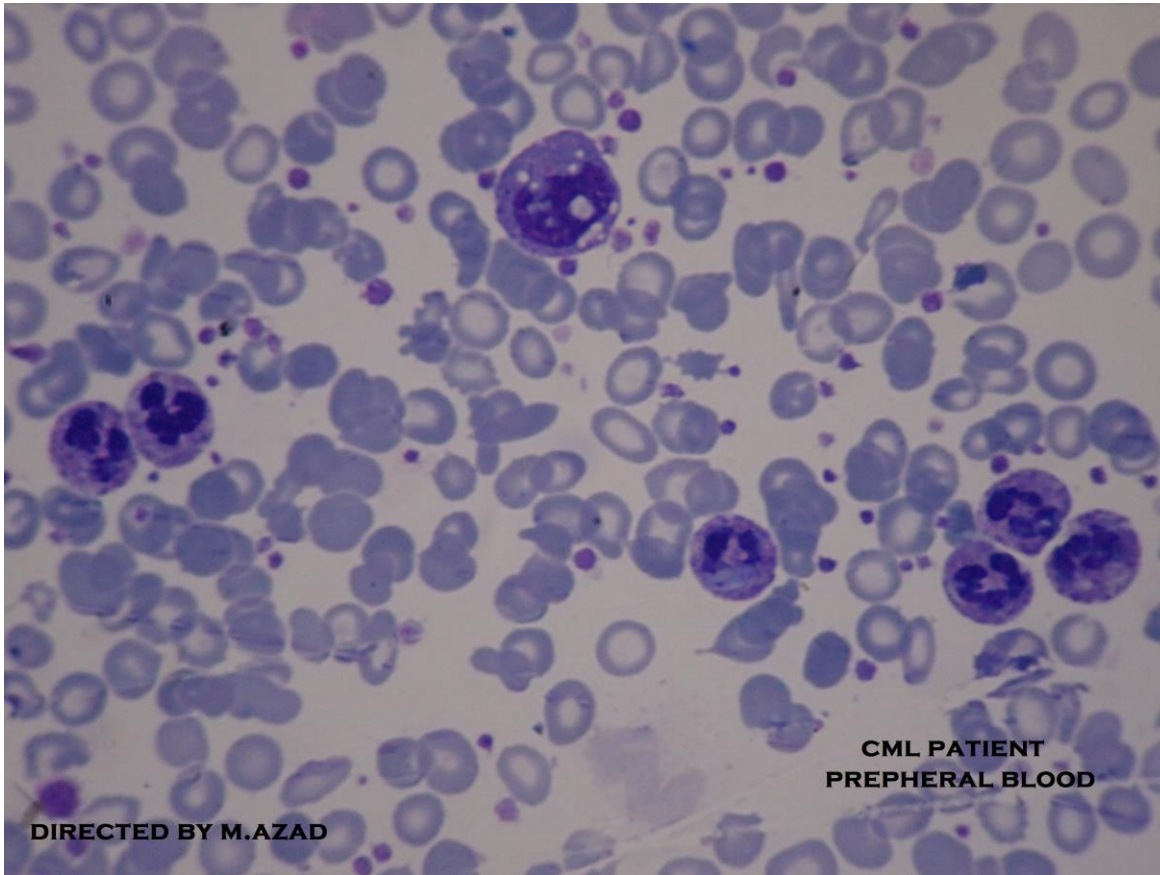

**CML PATIENT
PREIPHERAL BLOOD**

DIRECTED BY M.AZAD

Sickle Cell Disease



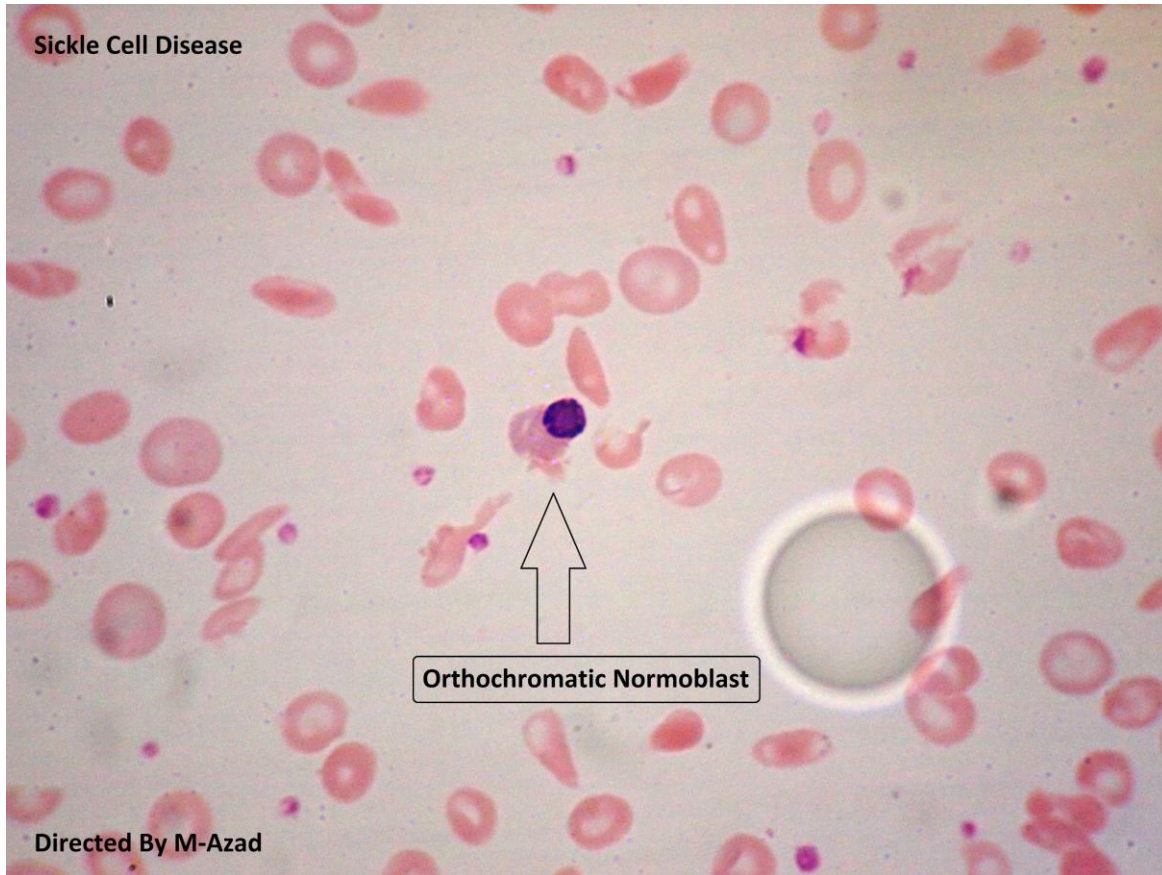

Orthochromatic Normoblast

Directed By M-Azad