Directed By M-A



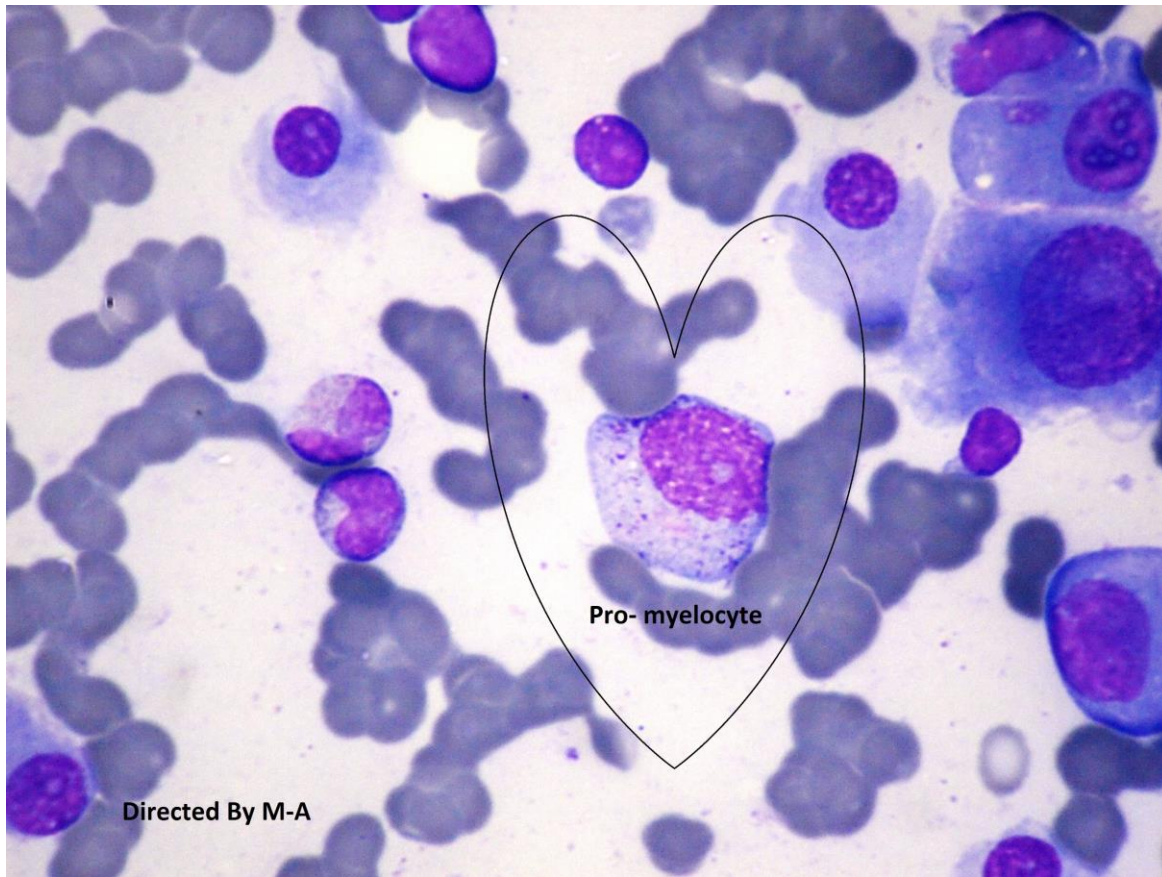

Directed By M-A



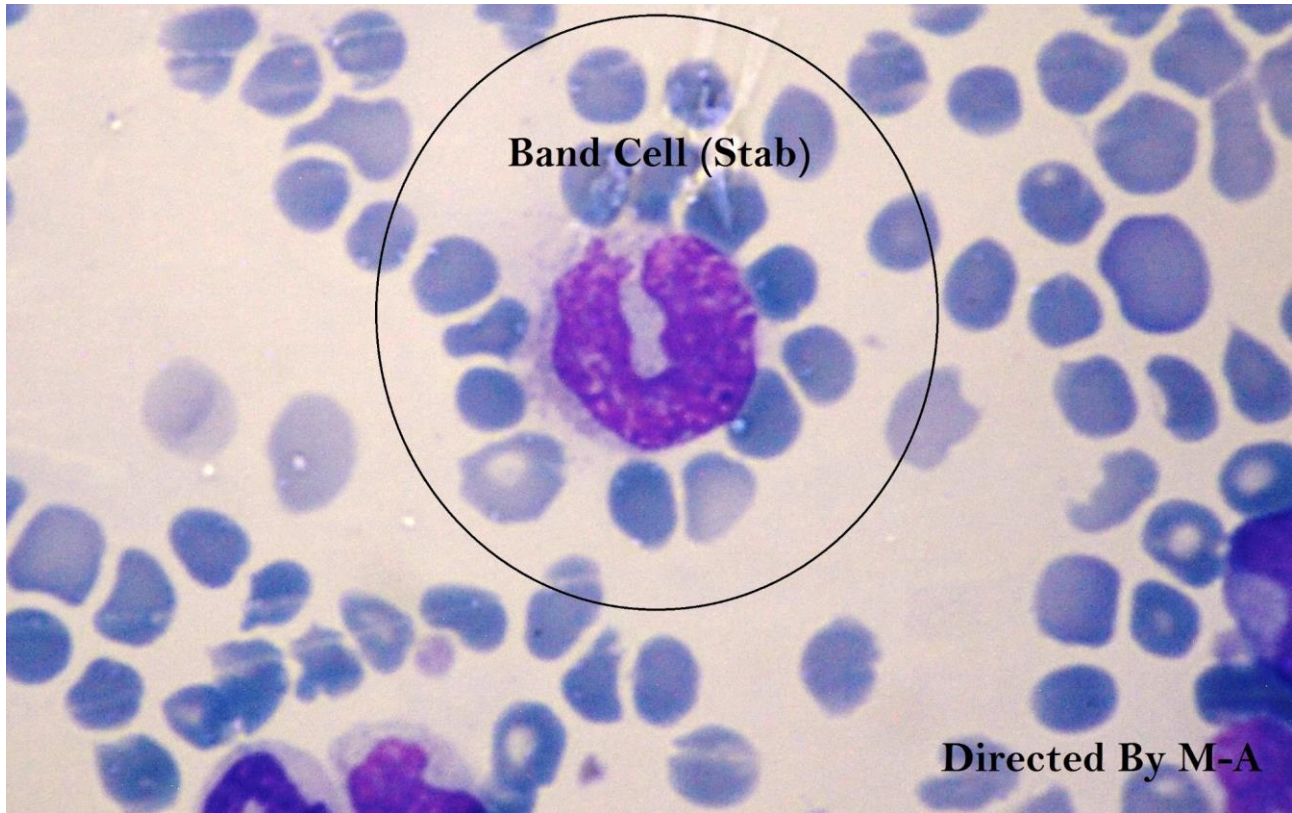

**Band Cell (Stab)**

**Directed By M-A**



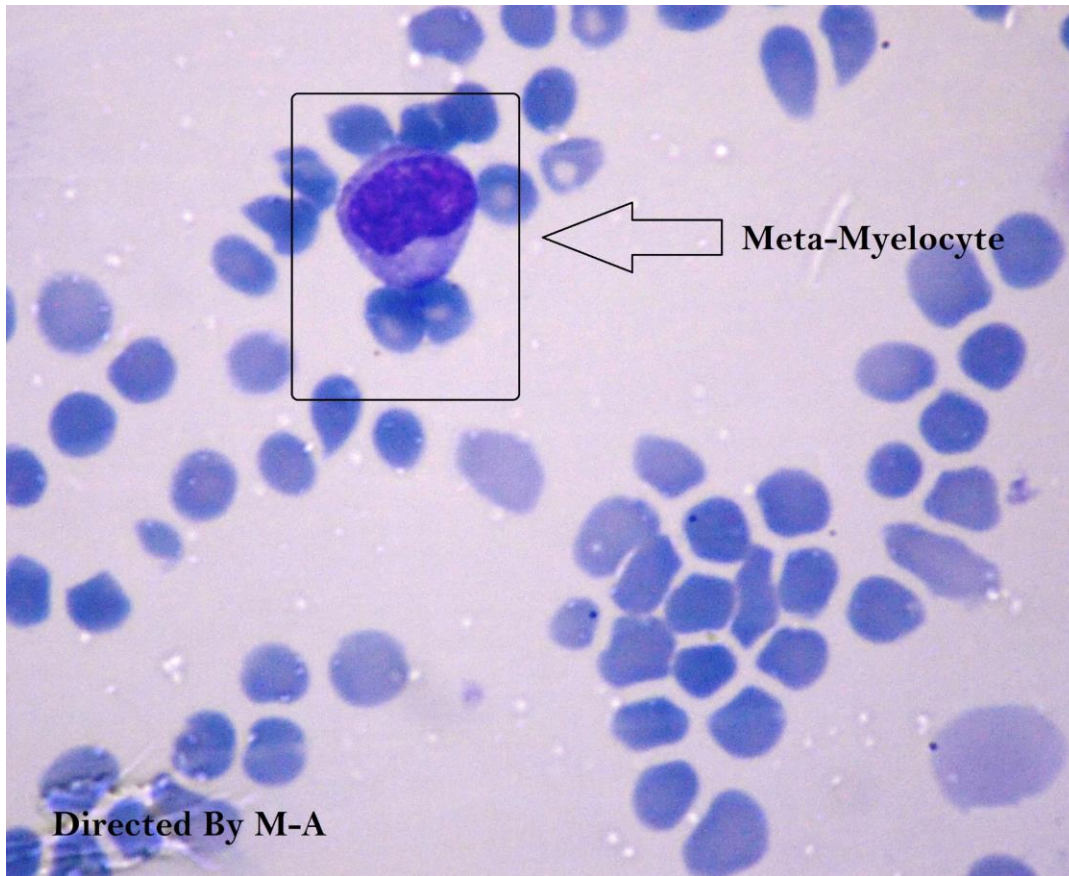

Directed By M-A







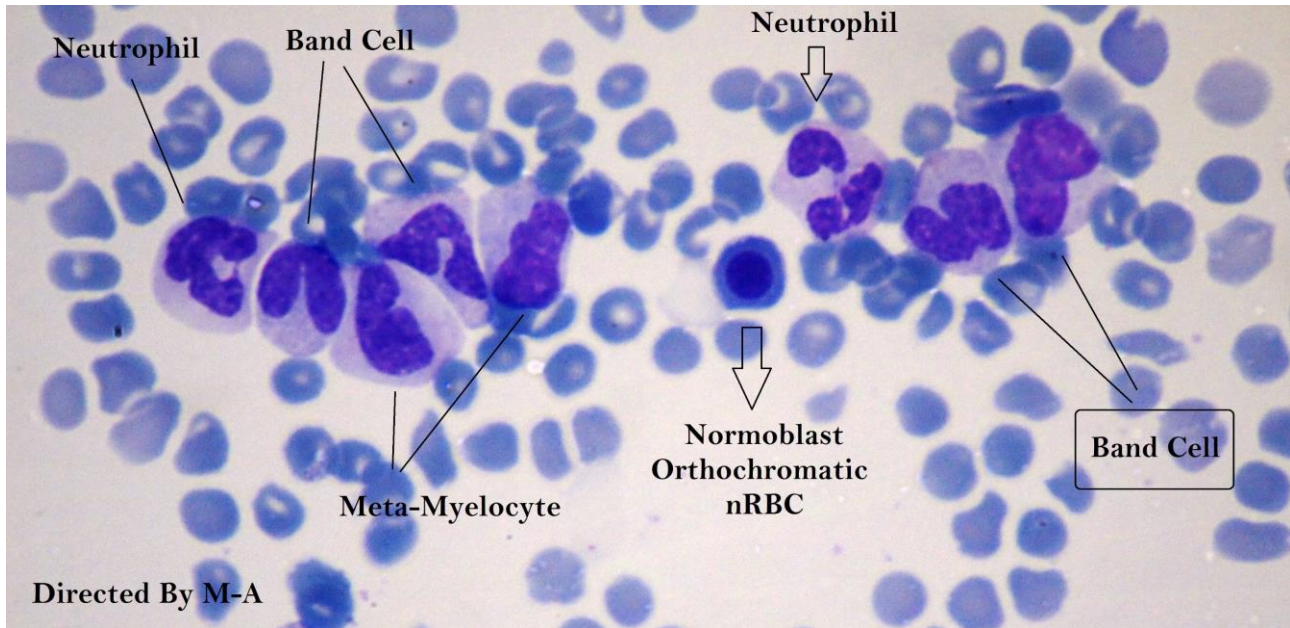

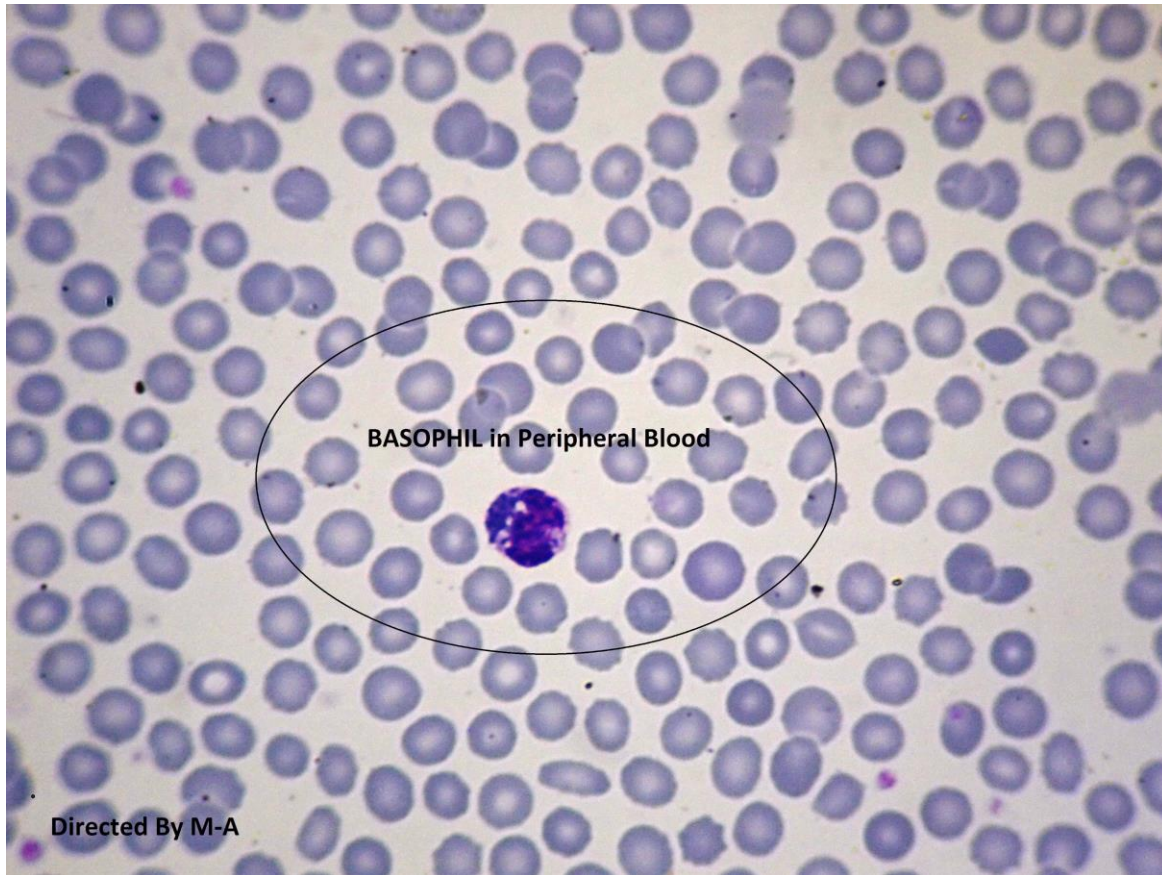

**High Quality Staining**



**Plasma Cell in Peripheral Blood  
(Suspected to Plasma Cell Leukemia)**

This is a microscopic image of a peripheral blood smear. The field is populated with numerous red blood cells, which appear as uniform, pinkish-red discs. A single plasma cell is highlighted with a black rectangular box. This cell is characterized by a large, eccentric, dark blue nucleus and a prominent, lighter blue, foamy or vacuolated cytoplasm. The overall staining quality is high, with clear contrast between the cellular components and the background.

**Directe By M-A**

High Quality Staining

Plasma Cell in Peripheral Blood  
(Suspected to Plasma Cell Leukemia)

Directed By M-A



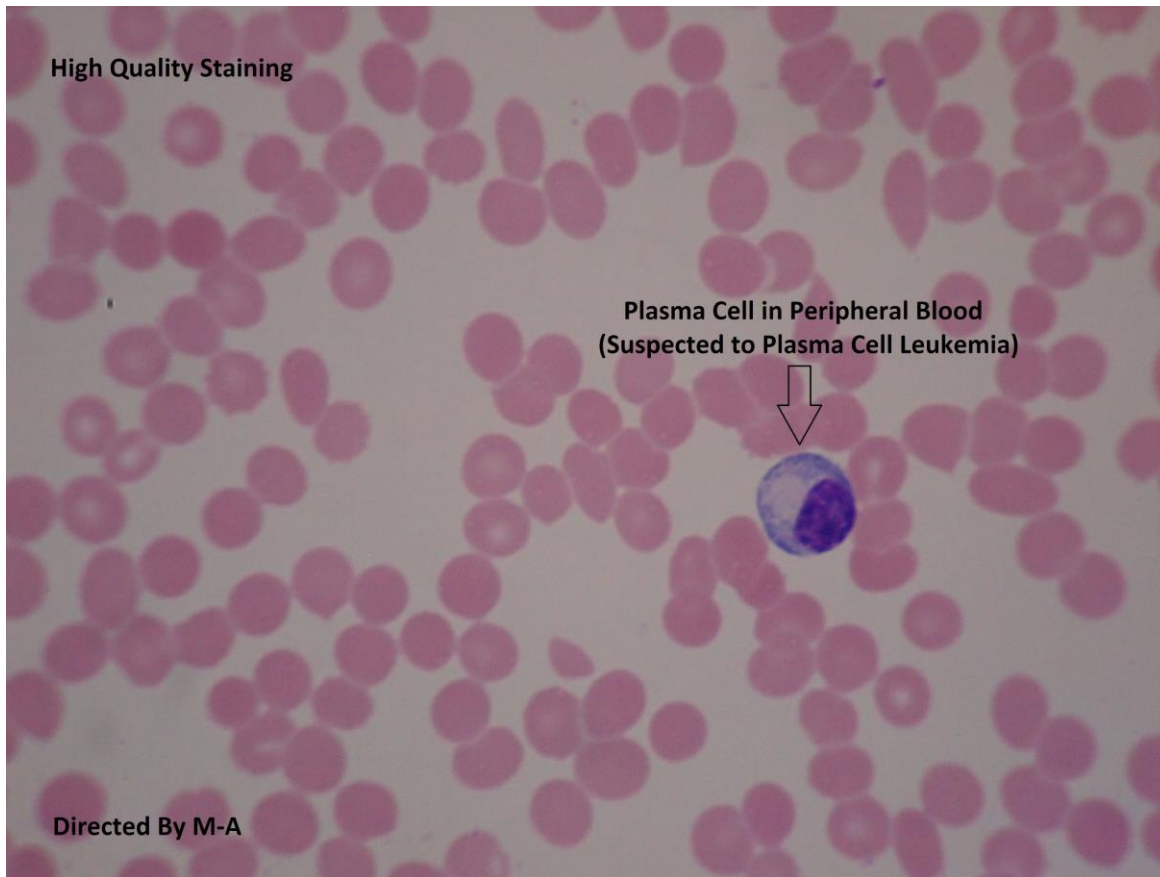

# **Peripheral Blood in CLL Patient**

Lymphocytes and Basket Cells



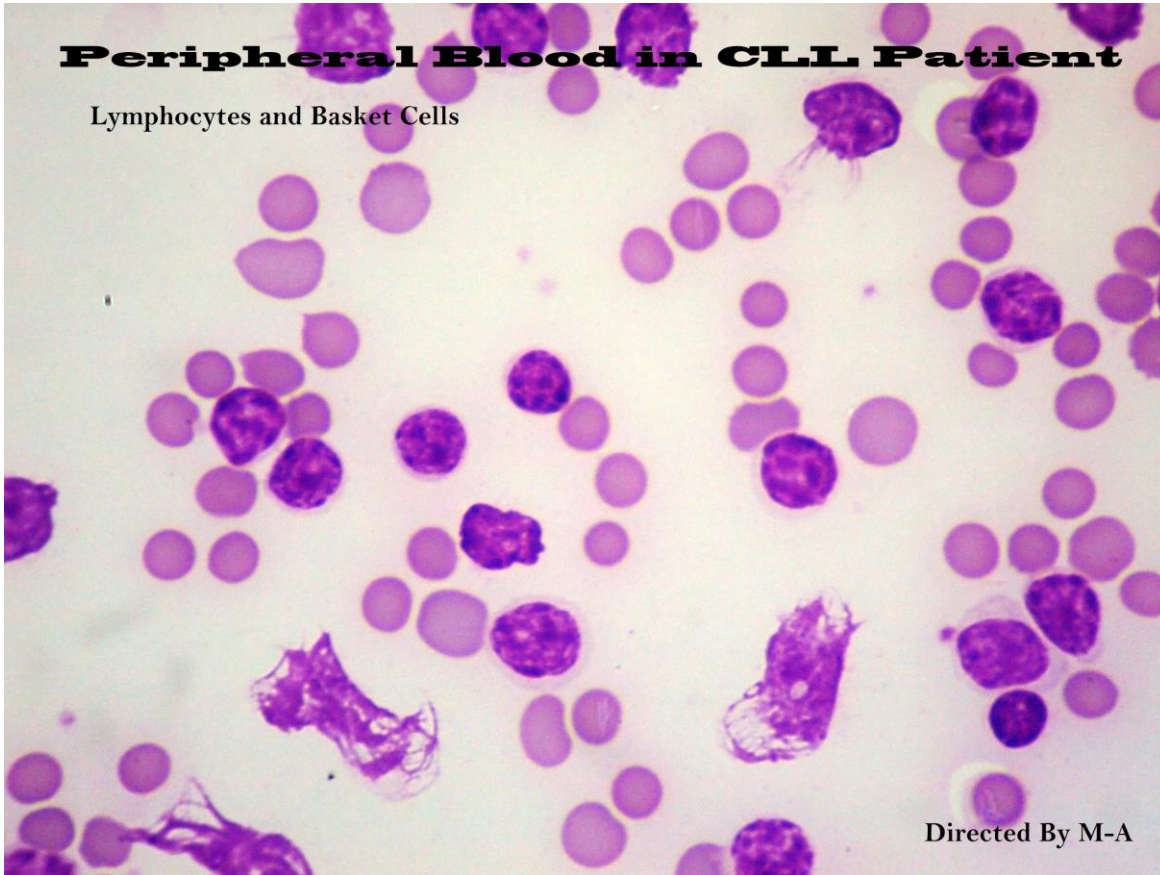

Directed By M-A