**Myeloblast in M2 Patient**



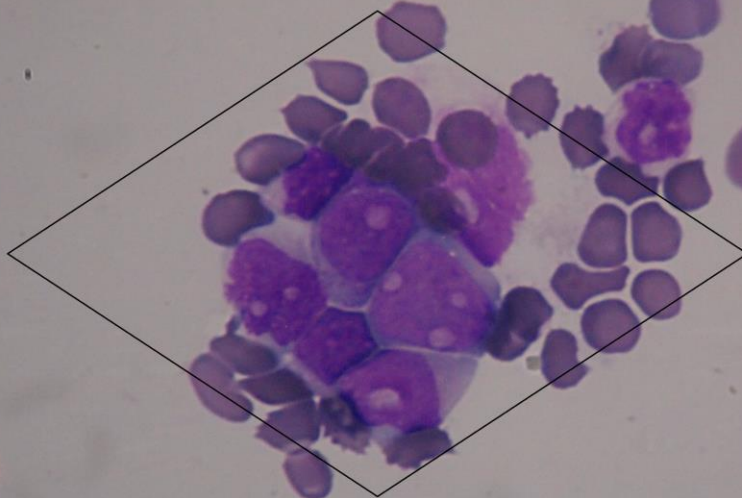

**Directed By M-A**



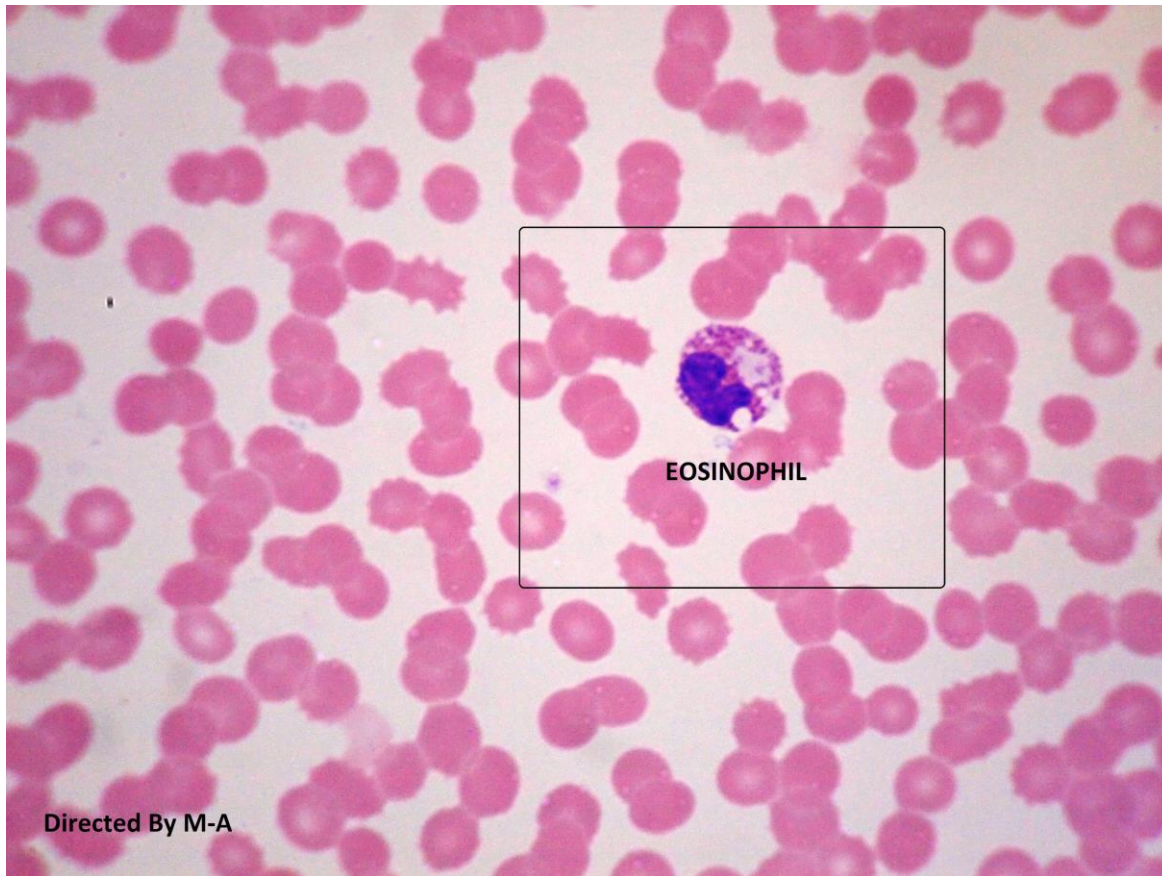

Directed By M-A



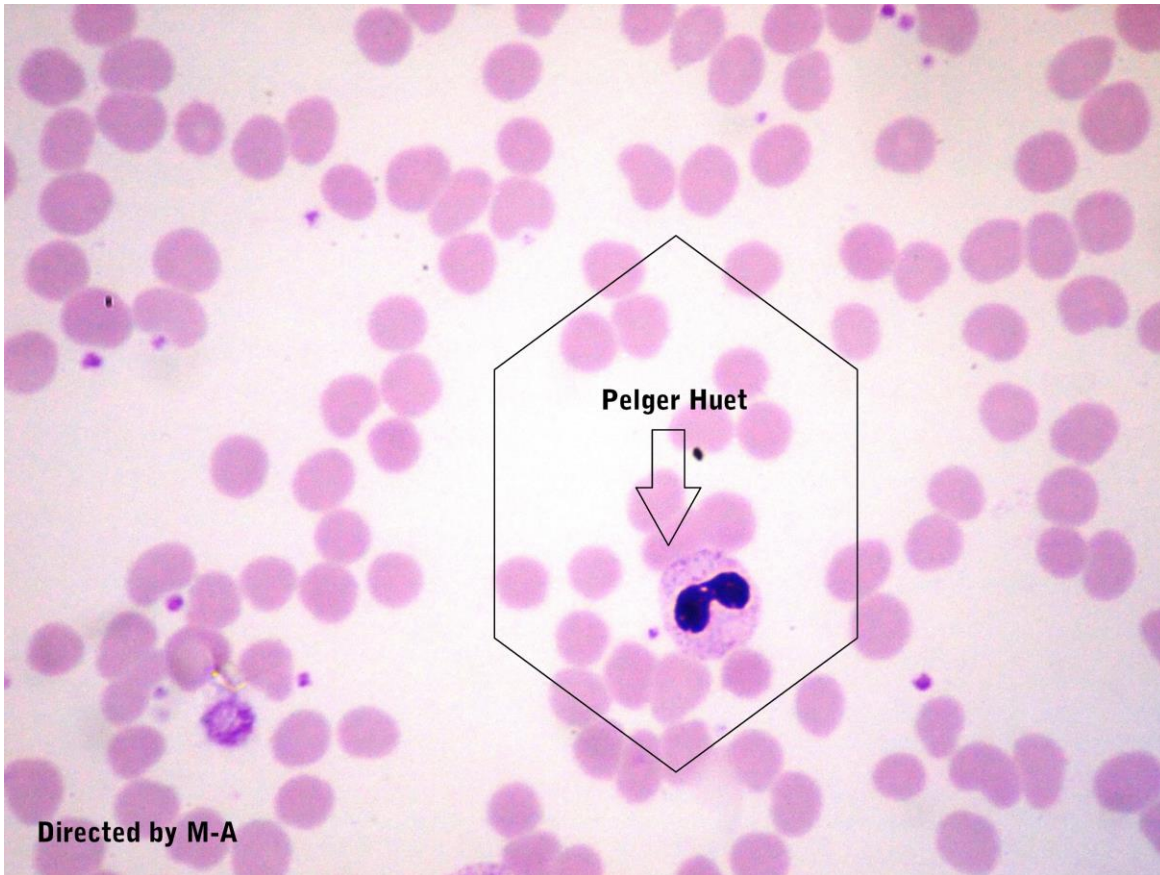

Peripheral blood with typic leptocytes

**Monocyte**



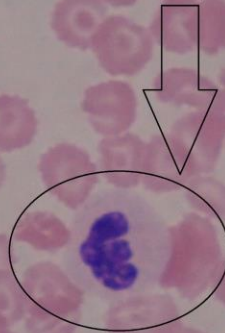

Directed by M-A







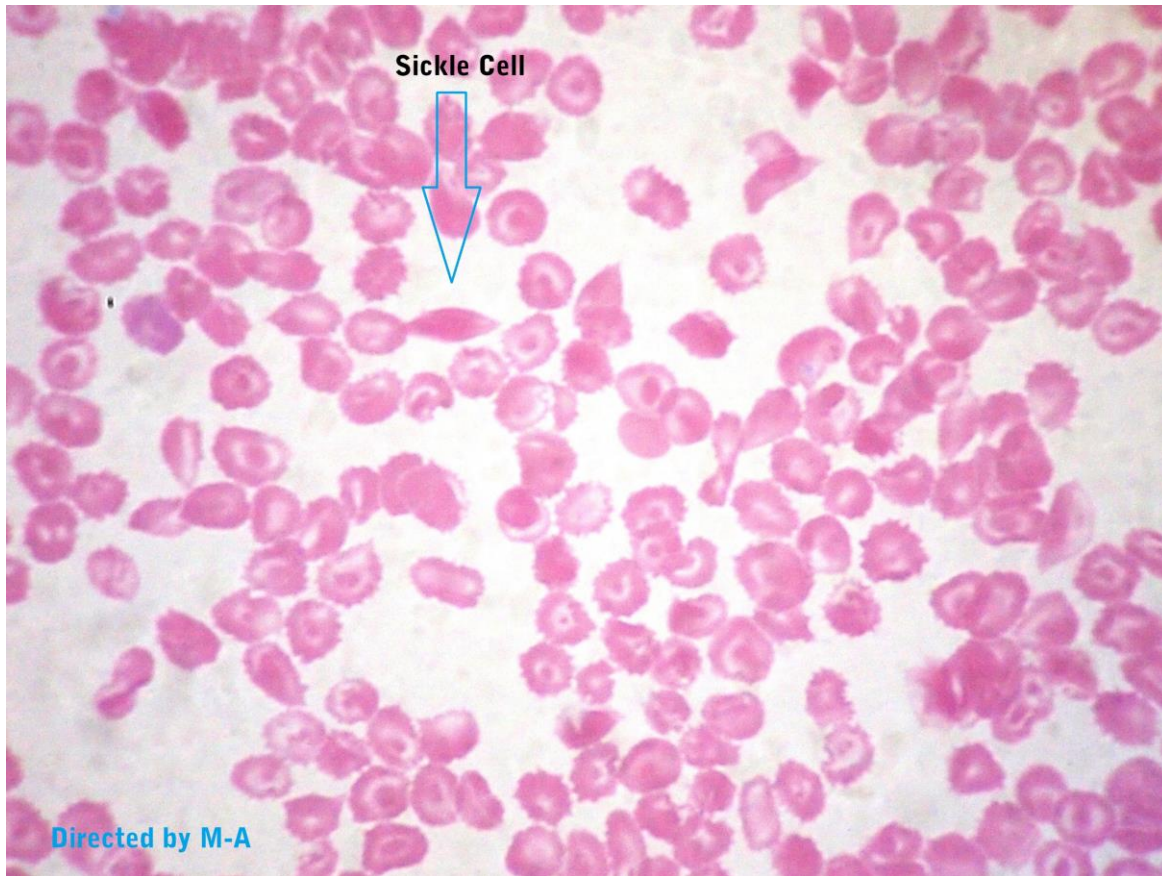

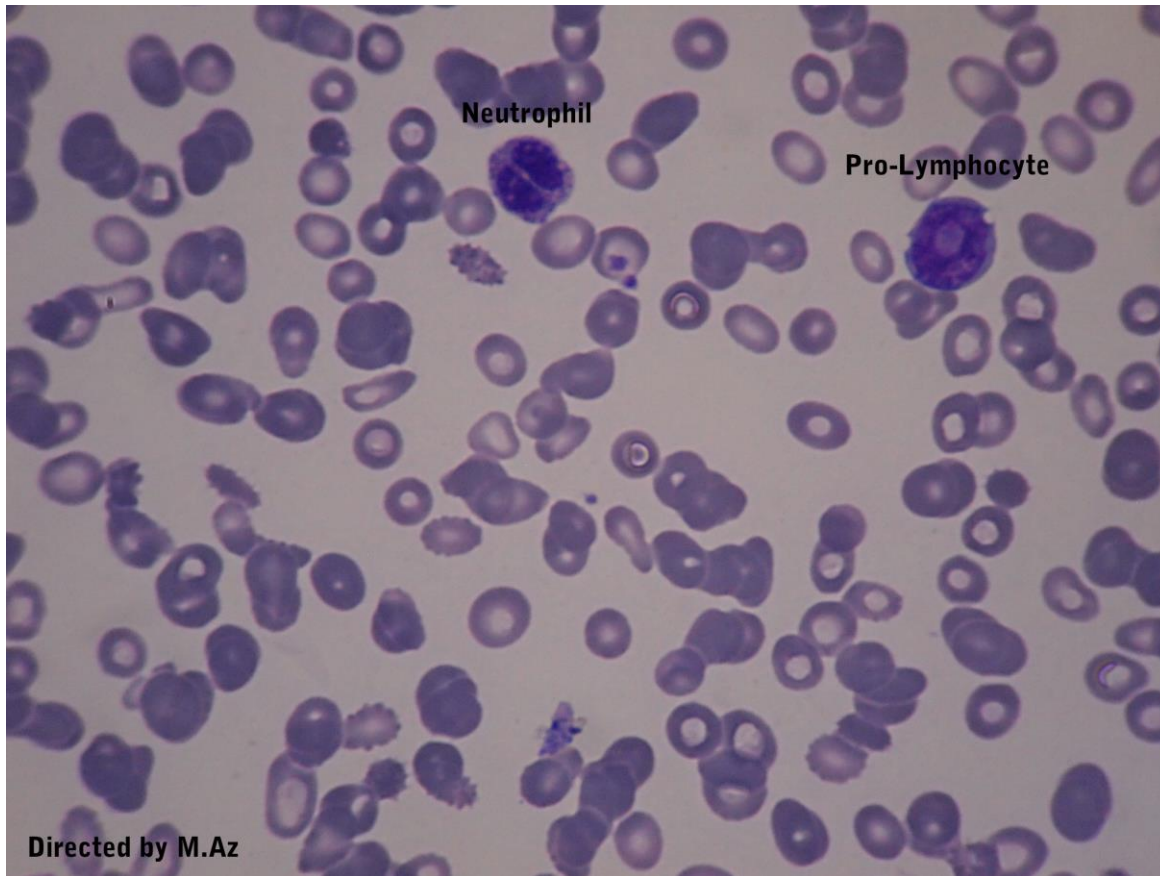

**Peripheral blood in IDA**  
**Anemia with Hypochrome Microcytic RBC**

**Directed by M-Az**

