

Part III

White Cell Disorders



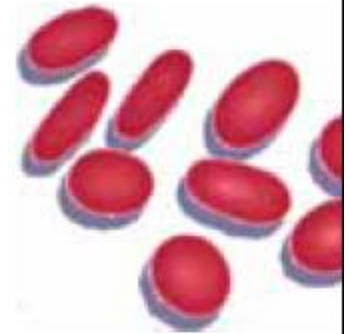

WORD KEY

Cervical • Relating to the neck

Inguinal • Relating to the groin area

Subclavian • Situated beneath the clavicle or collarbone

Thoracic • Relating to the chest

Humoral • When relating to immunity it means antibody formation

Thymus • Ductless gland located above the heart that plays a role in immunity

Albinism • Partial or total absence of pigment in the hair, skin, and eyes

Convalescence • Period of recovery after a disease or surgery

Photophobia • Unusual intolerance of light

Prognostic • Prediction of the chance for recovery

Pyknosis • Shrinkage of cells through degeneration

Rhinorrhea • Excessive watery discharge from nose

Sepsis • Systemic inflammatory response to infection that includes symptoms such as fever, hypothermia, tachycardia, and others

Auer rods • Elliptical, spindle-like inclusions composed of fused azurophilic granules that may be present in myeloblasts, monoblasts, or promyelocytes in the various AMLs

Cytochemistry • Special stains usually performed on bone marrow samples that are examined microscopically to identify enzymes, lipids, or other chemical constituents within the blast population of cells in acute leukemia

Dyspnea • Shortness of breath

Dysplasia • Abnormal maturation of cells in the bone marrow

Gingival hyperplasia • Swelling of the gingival tissues (gums); in leukemia, this is due to infiltration of the gum tissues with leukemic cells

Immunophenotyping • Process of using monoclonal antibodies directed against cell surface markers to identify antigens unique to the specific lineage and stage of maturation

Lineage • Referring to one specific cell line

Lymphoma • Neoplasm involving abnormal proliferation of cells arising in the lymph nodes; these tumor cells may also metastasize to involve extranodal sites

Meningeal leukemia • Leukemic cells proliferating in the central nervous system

Myelodysplasia • Abnormal maturation and/or differentiation of granulocytes, erythrocytes, monocytes, and platelets

Oncogene • Gene that is responsible for the development of cancer

WORD KEY

Clonal • Disease arising from a single cell

Deep vein thrombosis • Formation of a blood clot in the deep veins of the legs, arms, pelvis, etc.

Myelofibrosis • Increase in the reticulin or fibrotic tissue in the bone marrow.

Myeloproliferative • Disease that results in the uncontrolled overproduction of normal-appearing cells in the absence of an appropriate stimulus

Organomegaly • Enlargement of the organs

Osteosclerosis • Abnormal increase in the thickening or density of bone

Plethora • Excess blood volume

Pruritus • Itching

Therapeutic phlebotomy • Withdrawing blood for a medical purpose

Transient ischemic attack • Neurological defect, having a vascular cause, producing stroke symptoms that resolve in 24 hours

Trisomy • In genetics, having three homologous chromosomes instead of two

Alkylating agent • Agent that introduced an alkyl radical into the compound in place of a hydrogen atom; these agents interfere with cell metabolism and growth

Angiogenesis • Development of blood vessels

Organomegaly • Enlargement of any organ

Refractory • Resistant to ordinary treatment

Autoimmune hemolytic anemia • Process by which cells fail to recognize self and consequently make antibodies that destroy selected red cells

Direct antiglobulin test • Laboratory test for the presence of complement or antibodies bound to a patient's red blood cells

Erythroderma • Abnormal widespread redness and scaling of the skin, sometimes involving the entire body

Monosomy • Condition of having only one of a pair of chromosomes, as in Turner's syndrome, where there is only one X chromosome instead of two

Pathognomonic • Indicative of the disease

Raynaud's phenomenon • Intermittent attacks of pallor or cyanosis of the small arteries and arterioles of the fingers as a result of inadequate arterial blood supply

Plasmapheresis • Plasma exchange therapy, involving the removal of plasma from the cellular material that is then returned to the patient

Rouleaux • Group of red cells stuck together that look like a stack of coins

Translocations • Alteration of a chromosome through the transfer of a portion of it either to another chromosome or to another portion of the same chromosome

Table 10.1 • White Cell Terminology

- **Neutrophilia** Increase in segmented neutrophils
- **Leukocytosis** Increase in white cells
- **Left shift** Increase in bands and metamyelocytes in the peripheral smear; seen in response to infection
- **Leukemoid reaction** Exaggerated response to infection; resulting in high white count and increased numbers of metamyelocytes, bands, and possibly younger cells
- **Leukoerythroblastic picture** Immature white cells, immature red cells, and platelet abnormalities seen in the peripheral smear



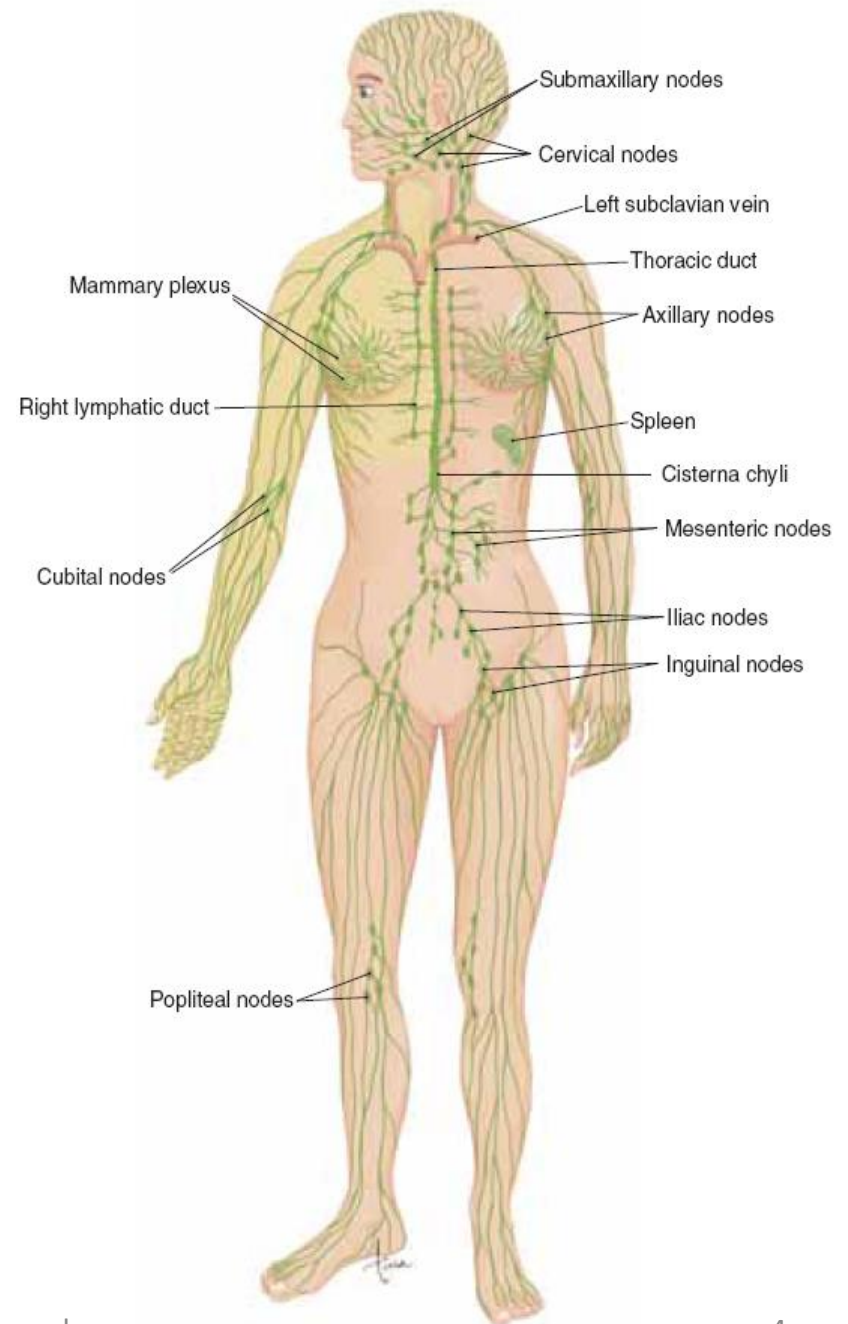

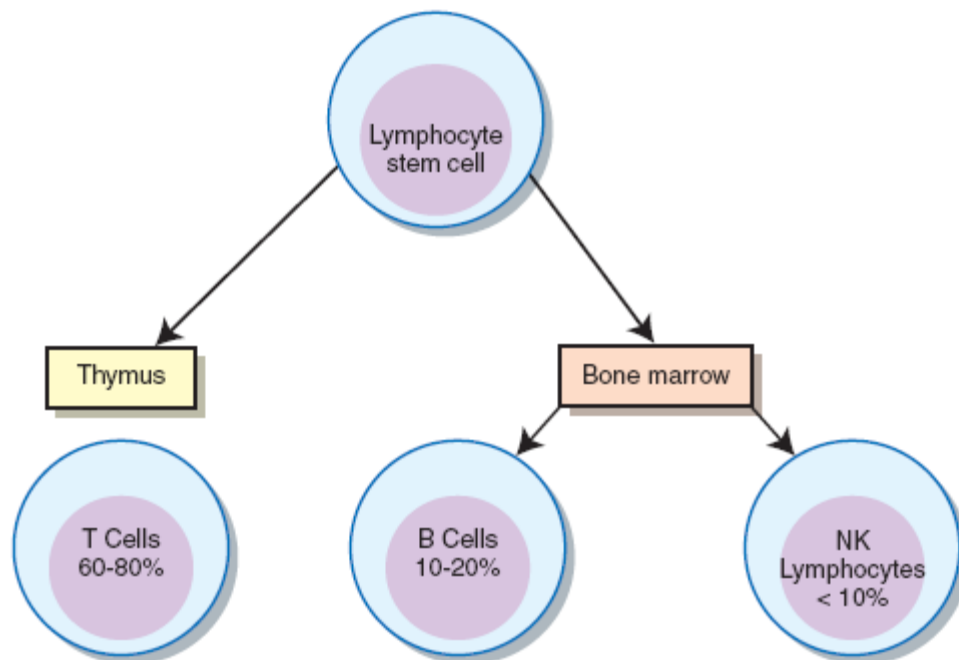

Figure 9.13 Subpopulations of lymphocytes.

Table 9.3 • Manual Differential Reference Ranges for Adults and Infants

	Adults	Up to 1 Year
Segmented neutrophils	50% to 70%	20% to 44%
Bands	2% to 6%	0% to 5%
Lymphocytes	20% to 44%	48% to 78%
Monocytes	2% to 9%	2% to 11%
Eosinophils	0% to 4%	1% to 4%
Basophils	0% to 2%	0% to 2%

Table 9.2 • Leukocyte Counts at Different Ages*

Age	Leukocyte Count
Birth	4 to 40
4 Years	5 to 15
Adult	4 to 11

*All values $\times 10^9/L$.

Table 32-2 Key Causes of Neutrophilia

Acute inflammatory — collagen vascular, vasculitis
Acute infectious — bacterial, some viral, fungal, parasitic
Drugs, toxins, metabolic — corticosteroids, growth factors, uremia, ketoacidosis
Tissue necrosis — burns, trauma, MI, RBC hemolysis
Physiologic — stress, exercise, smoking pregnancy
Neoplastic — carcinomas, sarcomas, myeloproliferative disorders

Table 32-3 Key Causes of Neutropenia (brief partial list)

Drugs — cancer chemotherapy, chloramphenicol, sulfas/other antibiotics, phenothiazines, benzodiazepine, antithyroids, anticonvulsants, quinine, quinidine, indometacin, procainamide, thiazides
Radiation
Toxins — alcohol, benzene compounds
Intrinsic defects — Fanconi's, Kostmann's, cyclic neutropenia, Chédiak-Higashi
Immune-mediated — collagen vascular disorders, RA, AIDS
Hematologic — megaloblastic anemia, myelodysplasia, marrow failure, marrow replacement
Infectious — any overwhelming infection
Others — starvation, hypersplenism

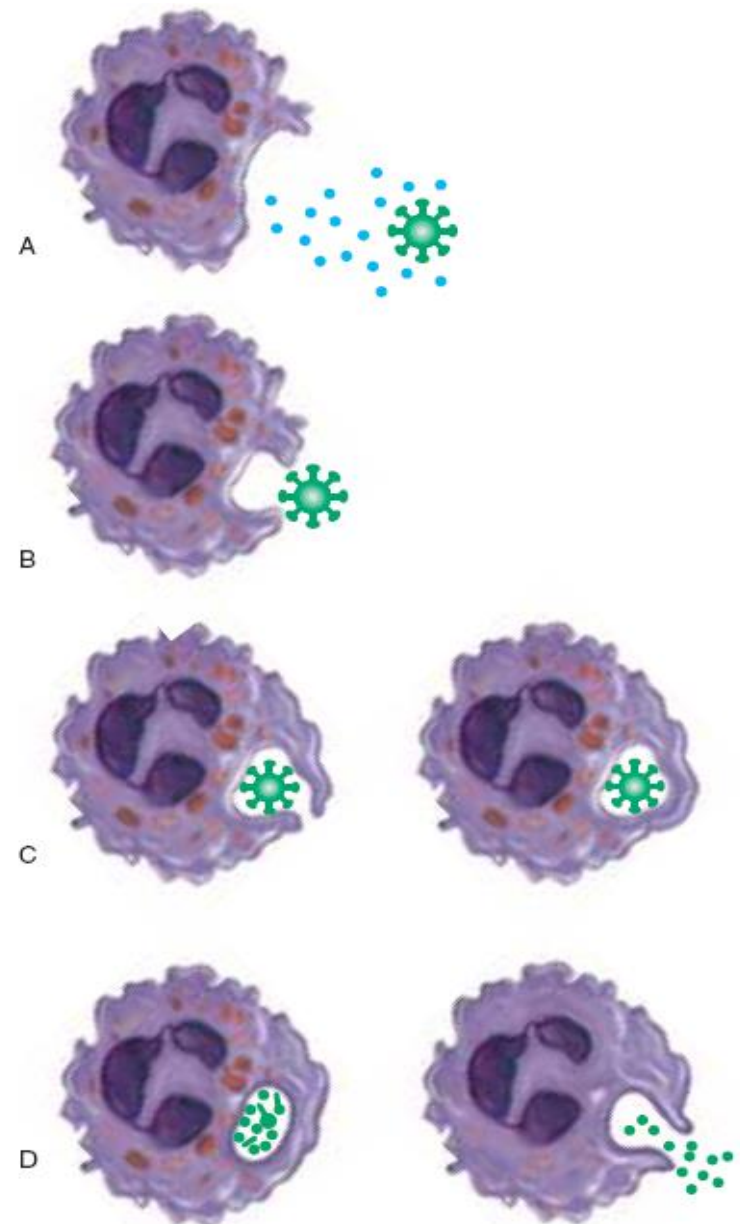

Figure 10.1 Mechanism of phagocytosis. Stages depicted are (A) chemotaxis and directed motility, (B) opsonization, (C) ingestion, (D) degranulation and digestion.

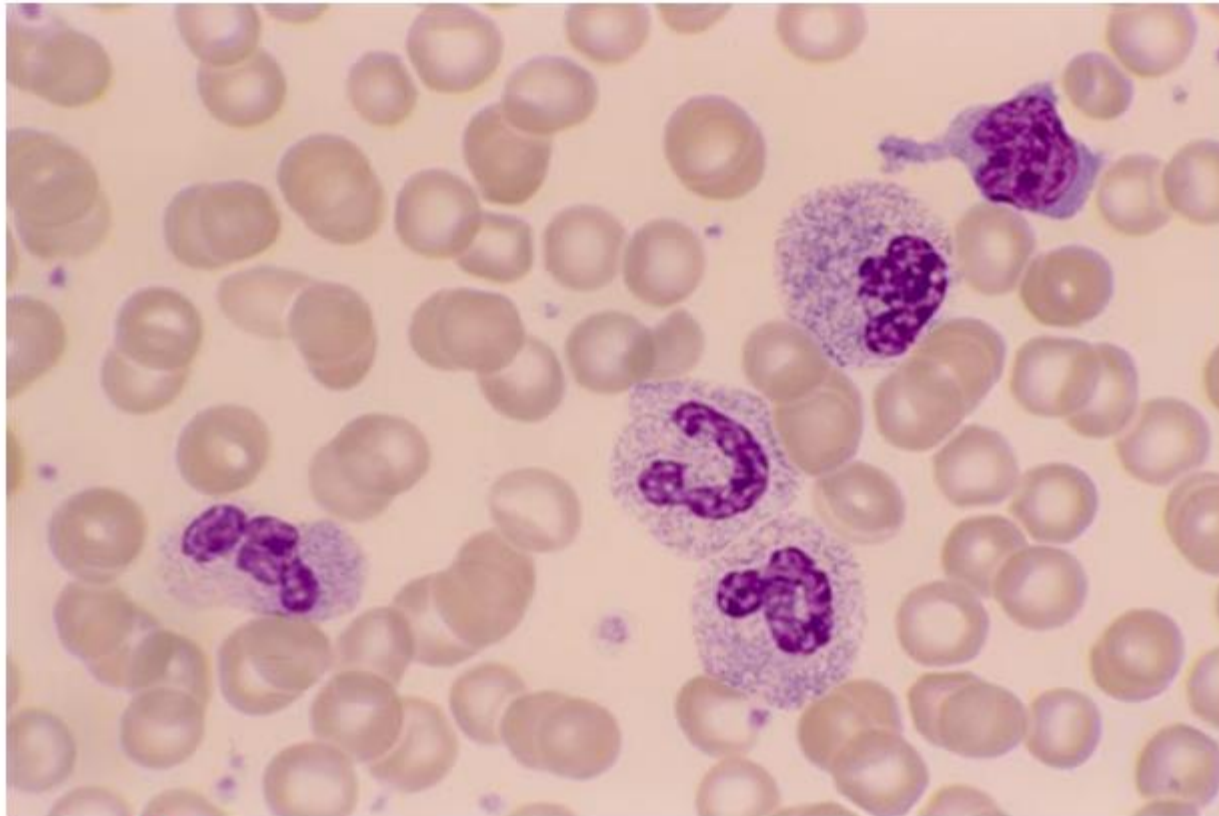

Figure 10–1 Neutrophilia. The neutrophils show heavy granular staining (“toxic granulation”).

Table 32-5 Key Causes of Eosinophilia

Allergic — urticaria, hay fever, asthma

Inflammatory — eosinophilic fasciitis, Churg–Strauss syndrome

Parasitic — trichinosis, filariasis, schistosomiasis

Nonparasitic infections — systemic fungal, scarlet fever, chlamydial pneumonia of infancy

Respiratory — pulmonary eosinophilic syndromes (Loeffler's, tropical pulmonary eosinophilia), Churg–Strauss syndrome

Neoplastic — CML, Hodgkin lymphoma, T cell lymphomas

Idiopathic hypereosinophilic syndromes — affecting heart, liver, spleen, CNS, other organs

Others — certain drugs, hematologic and visceral malignancies, GI inflammatory diseases, sarcoidosis, Wiskott–Aldrich

Table 32-6 Key Causes of Basophilia

Myeloproliferative disease

Allergic — food, drugs, foreign proteins

Infectious — variola, varicella

Chronic hemolytic anemia — especially post-splenectomy

Inflammatory — collagen vascular diseases, ulcerative colitis

Table 32-7 Key Causes of Monocytosis

Infectious — tuberculosis, subacute bacterial endocarditis, syphilis, protozoan, rickettsial

Recovery from neutropenia

Hematologic — leukemias, myeloproliferative disorders, lymphomas, multiple myeloma

Inflammatory — collagen vascular diseases, chronic ulcerative colitis, sprue, myositis, polyarteritis, temporal arteritis

Others — solid tumors, immune thrombocytopenic purpura, sarcoidosis

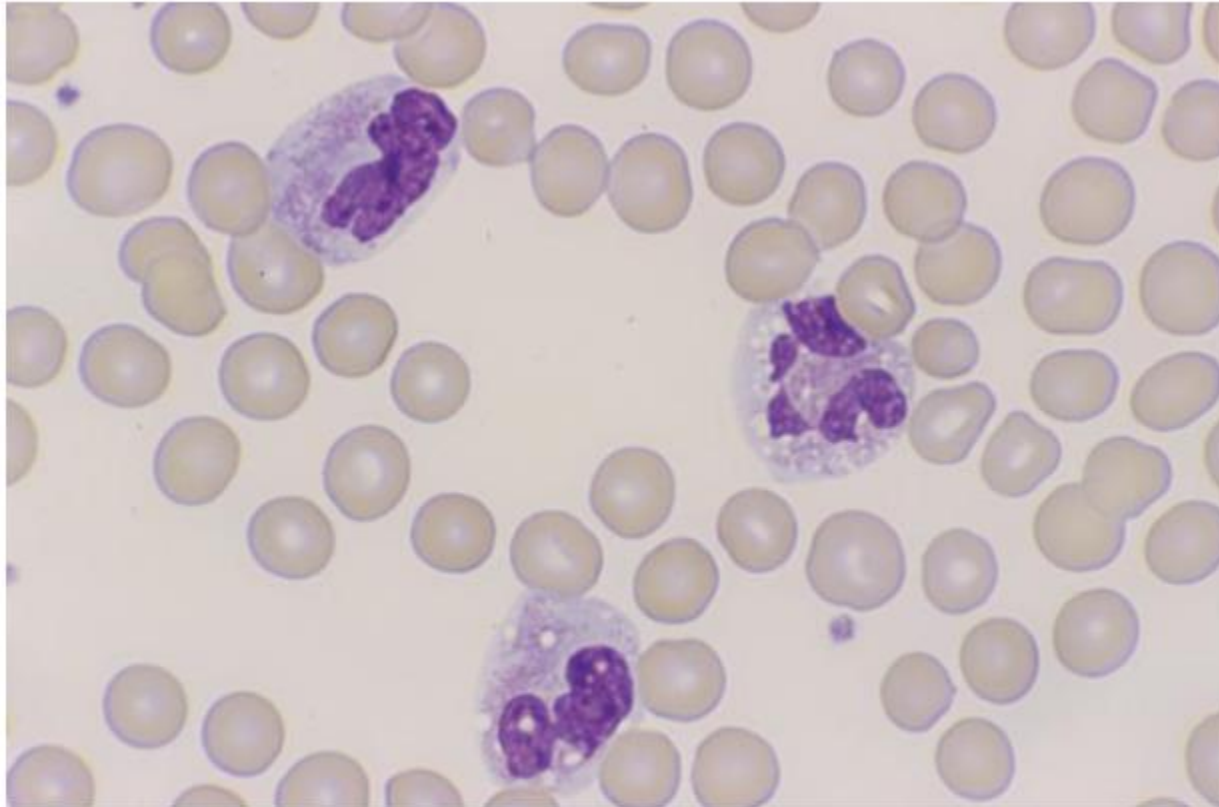

Figure 10–2 Eosinophilia. All three leukocytes in the field are eosinophils. The eosinophil count was 14,000 μL . The patient developed endomyocardial fibrosis. No cause was established.

Table 32-8 Key Causes of Lymphocytosis

Infectious — many viral, pertussis, tuberculosis, toxoplasmosis, rickettsial

Chronic inflammatory — ulcerative colitis, Crohn's

Immune mediated — drug sensitivity, vasculitis, graft rejection, Graves', Sjögren's

Hematologic — ALL, CLL, lymphoma

Stress — acute, transient

Table 32-10 Key Causes of Lymphopenia

Destructive — radiation, chemotherapy, corticosteroids

Debilitative — starvation, aplastic anemia, terminal cancer, collagen vascular disease, renal failure

Infectious — viral hepatitis, influenza, typhoid fever, TB

AIDS associated — HIV cytopathic effect, nutritional imbalance, drug effect

Congenital immunodeficiency — Wiskott-Aldrich

Abnormal lymphatic circulation — intestinal lymphangiectasia, obstruction, thoracic duct drainage/rupture, CHF

Table 32-11 Key Causes of Plasmacytosis

Viral — infectious mononucleosis, measles, rubella, HIV

Bacterial — tuberculosis, syphilis, streptococcus, staphylococcus

Parasitic — malaria, trichinosis

Inflammatory — SLE, RA, inflammatory bowel disease, alcoholic liver disease

Neoplastic — plasma cell leukemia, myeloma, CLL

Immune stimulation — immune complex disease (serum sickness), drug sensitivity, transfusion

Trauma

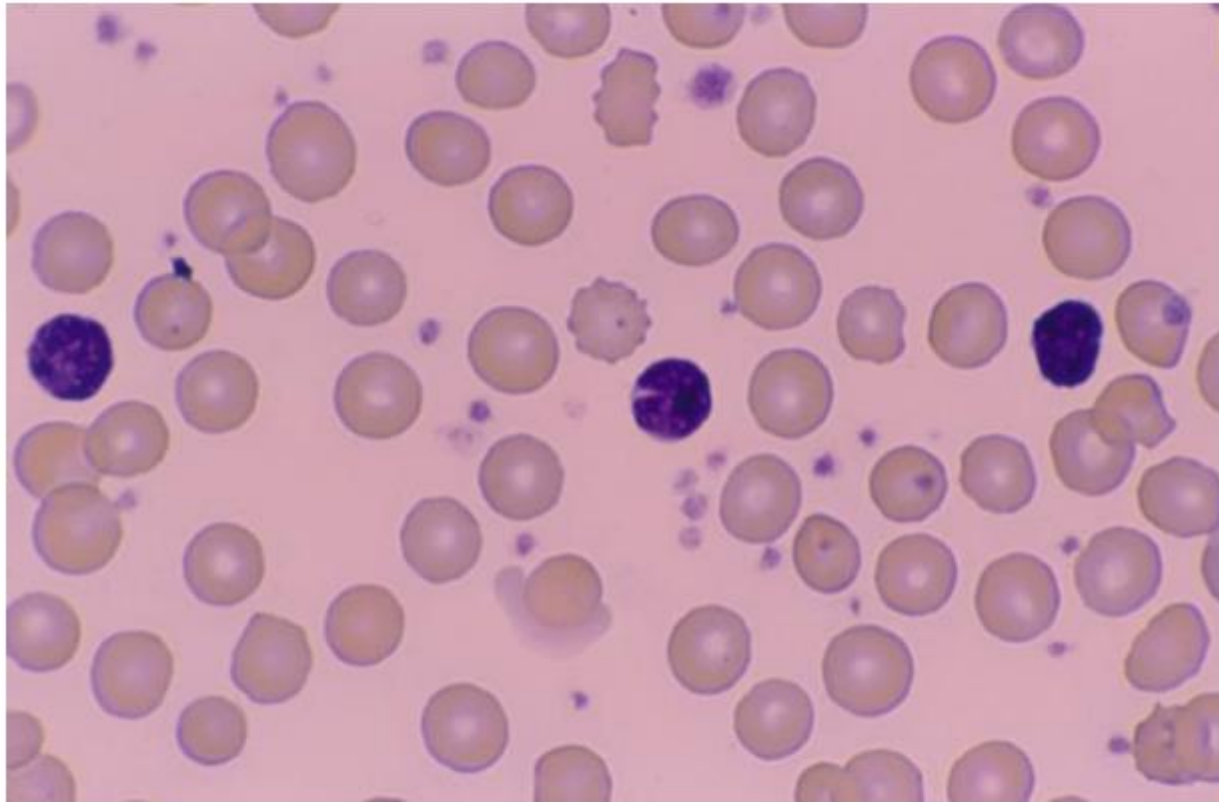

Figure 10–3 Lymphocytosis (*Bordetella pertussis*). Lymphocytosis of small mature lymphocytes with prominent nuclear grooves ("buttock cells") in a 3-month-old child with respiratory distress. Immunofluorescent stain on a nasopharyngeal swab demonstrated *Bordetella pertussis*.

Table 10.1 • White Cell Terminology

- **Neutrophilia** Increase in segmented neutrophils
- **Leukocytosis** Increase in white cells
- **Left shift** Increase in bands and metamyelocytes in the peripheral smear; seen in response to infection
- **Leukemoid reaction** Exaggerated response to infection; resulting in high white count and increased numbers of metamyelocytes, bands, and possibly younger cells
- **Leukoerythroblastic picture** Immature white cells, immature red cells, and platelet abnormalities seen in the peripheral smear

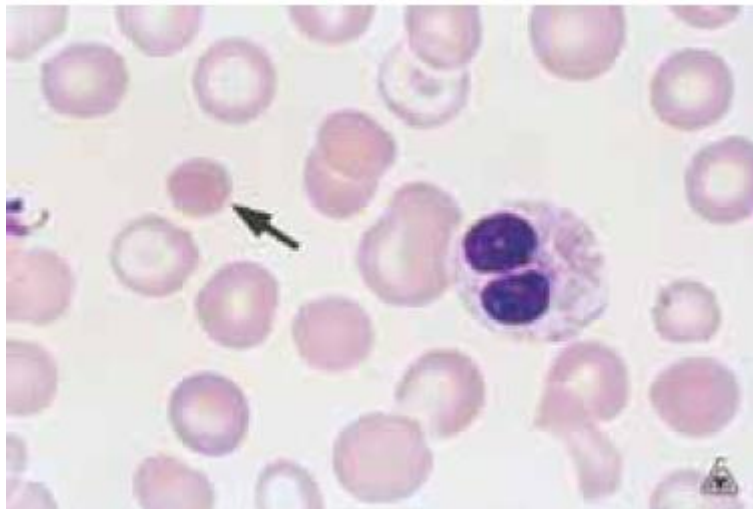

Figure 10.9 Pelger-Huët. Note spherocyte (at arrow) and the typical bilobed appearance of Pelger-Huët cells.

Table 32-4 Morphologic Alterations in Neutrophils

- Toxic granulation** — azurophilic cytoplasmic granules seen in severe infections, other toxic conditions and reactive conditions
- Cytoplasmic vacuoles** — seen in infection, indicating phagocytosis
- Döhle bodies** — pale blue, oval cytoplasmic remnants of ribosomes seen in infections and other toxic conditions
- May-Hegglin anomaly** — rare autosomal dominant condition with pale blue cytoplasmic ribosomal inclusions *resembling* Döhle bodies
- Alder-Reilly anomaly** — prominent azurophilic granulation not related to infection
- Pelger-Huët anomaly** — bilobed or rounded nuclei with pince-nez shape
- Chédiak-Higashi syndrome** — autosomal recessive disorder with giant granules, likely representing giant fused lysosomes, and abnormal leukocyte function

Table 10.3 • Significant Alterations in Neutrophils in Peripheral Smears

- Döhle bodies
- Toxic granulation
- Toxic vacuolization
- Hyposegmentation
- Hypersegmentation
- Bacteria (intracellular or extracellular)
- Platelet satellitism
- Chediak-Higashi granules

Congenital Disorders of Neutrophil Function

Disorder	Deficiency	Inheritance	Manifestations
Chronic granulomatous disease (CGD)	NADPH oxidase; cytochrome <i>b</i> subunit	Majority X-linked (~75%); remainder autosomal recessive	Recurrent infections with catalase-positive organisms; granulomatous inflammation at site of infections
Myeloperoxidase (MPO) deficiency	Myeloperoxidase	Autosomal recessive	May have disseminated <i>Candida</i> or other fungal infections, particularly in diabetics; majority of patients have no increase in infections
Leukocyte adhesion deficiency type 1	β_2 integrin chain (CD18)	Autosomal recessive	Recurrent pyogenic infections (gingivitis, periodontitis) without neutrophil response; persistent neutrophilia
Chédiak-Higashi syndrome	Granule fusion	Autosomal recessive	Partial oculocutaneous albinism; large lysosomal granules in PMNs, monocytes, melanocytes and other cells; increased susceptibility to pyogenic infections; may terminate as lymphoma-like accelerated phase
Specific granule deficiency	Absence of secondary granules	Autosomal recessive	Recurrent skin and sinus infections, predominantly with staphylococci
Alder-Reilly anomaly	Incomplete degradation of mucopolysaccharides	Autosomal recessive	Large purple granules in PMNs, lymphocytes, and monocytes; normal neutrophil function, with no increased susceptibility to infection; associated with mucopolysaccharidoses (Hunter's and Hurler's syndromes)
May-Hegglin anomaly		Autosomal dominant	Large pale blue granules in PMNs resembling Döhle's bodies; thrombocytopenia with giant platelets; defects in platelet function; no increase in infections
Pelger-Huët anomaly		Autosomal dominant	Majority of PMNs have bilobed nuclei ("pince nez" cells), with a few trilobed nuclei; coarse nuclear chromatin; no increase in susceptibility to infection

Table 10–4

Acquired Neutrophil Dysfunction

Defects in Chemotaxis	Decreased Phagocytosis due to Impaired Opsonization
Autoimmune disorders: SLE, rheumatoid arthritis, polymyositis	Multiple myeloma
Diabetes mellitus	Acquired hypogammaglobulinemia
Sarcoidosis	Asplenism
Leprosy	
Hodgkin's disease	
Severe malnutrition	
Hemodialysis	
Severe hypophosphatemia	
Graft-versus-host disease	
Treatment with antithymocyte globulin (ATG)	

Table 10–5

Laboratory Evaluation of Possible Neutrophil Disorder

Complete blood count and differential
Review of blood smear
Nitroblue tetrazolium test and stain for myeloperoxidase
Expression of CD18, CD11a, CD11b, or CD11c by flow cytometry

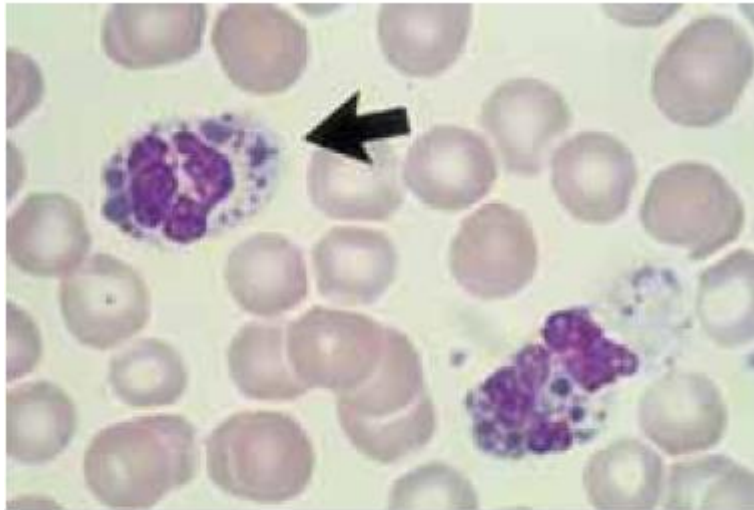

Figure 10.10 Chediak-Higashi anomaly. Note large gray-green granules in the cytoplasm.

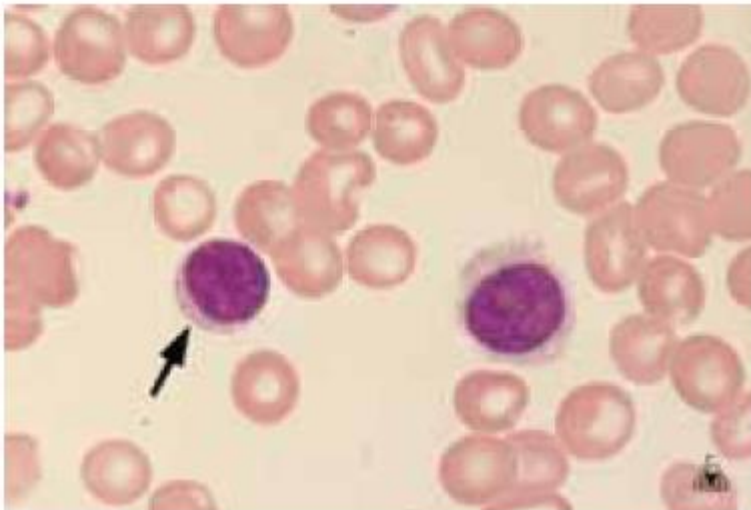

Figure 10.11 Normal lymphocyte.

Table 10.4 • Lymphocyte Morphologies

	Reactive Lymphocyte	Resting Small Lymphocyte
Size	Large (9 to 30 μm)	Small (8 to 12 μm)
N:C ratio	Low to moderate	High to moderate
Cytoplasm	Abundant, colorless to dark blue	Scant, colorless to light blue
Nucleus	Round to irregular	Round
Chromatin	Coarse to moderately fine	Coarse
Nucleoli	Absent to distinct	Absent
Typing	Polyclonal	Polyclonal

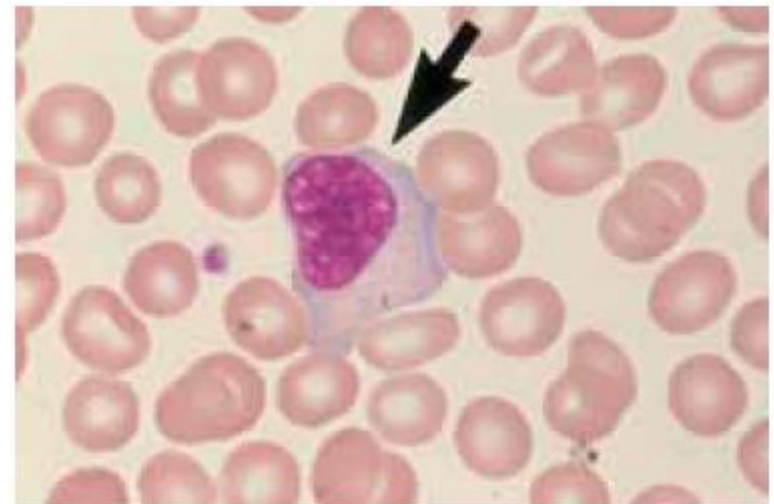

Figure 10.12 Reactive lymphocytes.

Table 10–6

Features That Distinguish Leukemoid Reactions from Leukemia

Feature	Leukemoid Reaction	Leukemia
WBC count	Usually $\leq 75,000/\mu\text{L}$	Often $\geq 75,000/\mu\text{L}$
Immature cells	Usually absent	Often present
Nucleated RBCs	Usually absent	Sometimes present
Thrombocytopenia	Usually absent	Often present
Lymphadenopathy, splenomegaly	Usually absent	May be present
Serum cobalamin (vitamin B ₁₂) level	Normal	Often increased in chronic myelogenous leukemia (CML) and other myeloproliferative disorders
Cytogenetic abnormalities	Absent	Often present
Leukocyte alkaline phosphatase (LAP) score	Increased	Decreased in CML; may be increased in other chronic myeloproliferative disorders

Table 10.5 • Enzyme Deficiencies in Specific Lipid Storage Diseases

Disease	Missing Enzyme
Gaucher's disease	β -Glucocerebrosidase
Niemann-Pick disease	Sphingomyelinase
Tay-Sachs disease	Hexosaminidase A

Table 11.1 • Comparison of Characteristics of Acute and Chronic Leukemia

Characteristic	Acute Leukemia	Chronic Leukemia
Onset	Abrupt	Subtle
Morbidity	Months	Years
Age	All	Adults
WBC	Variable	Elevated
Predominant cells	Blasts and other immature white cells	Mature
Anemia, thrombocytopenia	Present	Variable
Neutropenia	Present	Variable
Organomegaly	Mild	Marked

Table 11.5 • Immunophenotypic Classification

Lineage	Marker
Hematopoietic precursor	CD117 (HLA-DR), CD34
Myeloid	CD11b, CD13, CD33, CD15
T-lineage	CD1, CD2, CD3, CD4, CD5, CD7, CD8, TdT
B-lineage	CD10, CD19, CD20, CD21A, CD22, CD23, CD24, CD79a, TdT
Erythroid	Glycophorin A
Monocytic	CD14, CD4, CD11b, CD11c, CD36, CD64
Megakaryocytic	CD41, CD42, CD61

Evaluation of Elevated WBC or Abnormal Cells on Blood Smear

Repeat; Review Blood Smear

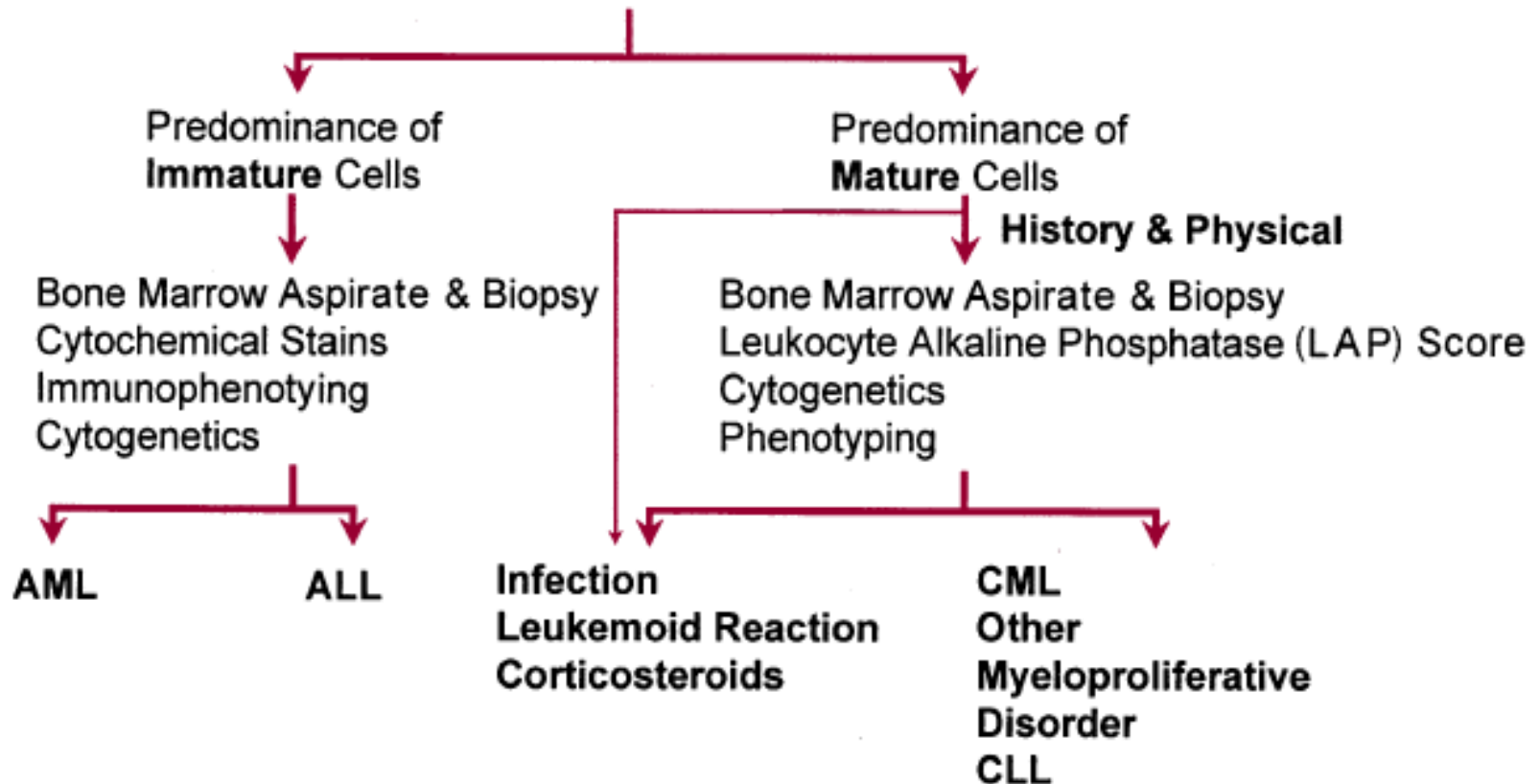

Figure 10–4 Evaluation of elevated WBC or abnormal cells on blood smear.

(a) Pathogenesis of haematological malignancy.

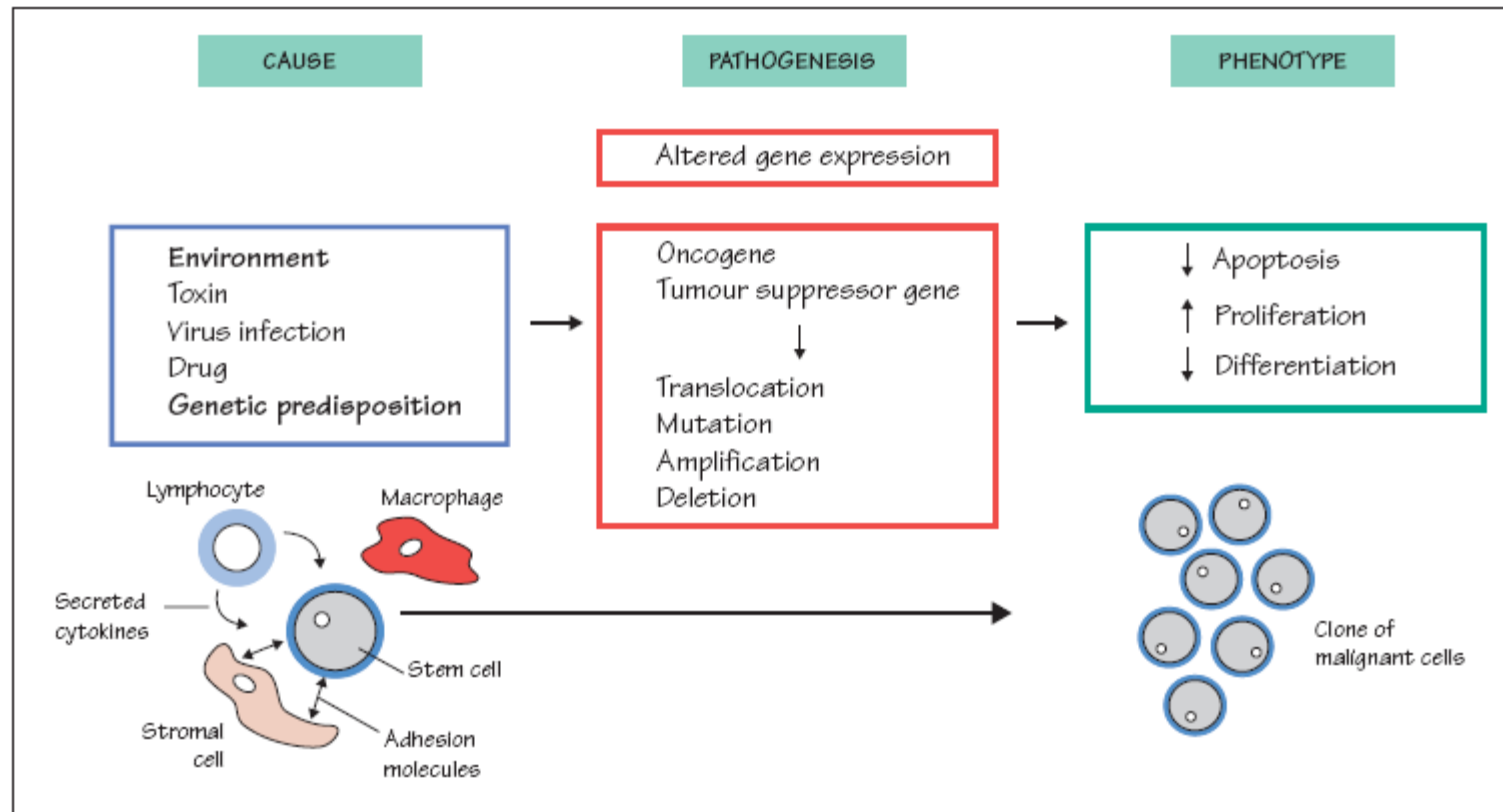

Table 20.1 Classification of haematological malignancies.

	Acute	Chronic
Lymphoid	Acute lymphoblastic leukaemia (ALL) and subtypes	Chronic lymphocytic leukaemia Non-Hodgkin lymphoma (NHL) Hodgkin lymphoma (HL) Multiple myeloma and variants
Myeloid	Acute myeloid leukaemia (AML) and subtypes	Chronic myeloid leukaemia (CML) Myelodysplasia (MDS) Myeloproliferative disorders

Table 12–2

Classification Systems for Hematopoietic Diseases

	Older Classification Systems	Newer Classification Systems
Non-Hodgkin's Lymphomas	<ul style="list-style-type: none"> • Rappaport • Working Formulation • Updated Kiel 	<ul style="list-style-type: none"> • Revised European American Lymphoid Classification (REAL) • WHO*
Hodgkin's Lymphoma	<ul style="list-style-type: none"> • Rye 	<ul style="list-style-type: none"> • WHO
Acute Leukemias (AML & ALL)	<ul style="list-style-type: none"> • French-American-British (FAB) 	<ul style="list-style-type: none"> • WHO
Chronic Leukemias	<ul style="list-style-type: none"> • French-American-British (FAB) • Polycythemia Vera Study Group 	<ul style="list-style-type: none"> • WHO

*World Health Organization.

Table 11.2 • Conditions and Disorders With Increased Risk for Development of Acute Leukemia

Congenital Defects	Acquired Diseases	Environmental Factors
Down syndrome	Aplastic anemia	Ionizing radiation
Klinefelter syndrome	Myeloma	Alkalating agents
Turner syndrome	Sideroblastic anemia	Cytotoxic drugs
Monosomy 7 syndrome	Acquired genetic changes	Pesticide exposure
Fanconi's anemia	Translocations	Solvents
Wiskott-Aldrich syndrome	Inversions	
Neurofibromatosis	Deletions	
Familial aplastic anemia	Point mutations	
Fraternal twins and nonidentical siblings	Paroxysmal nocturnal hemoglobinuria	
Combined immunodeficiency syndrome	Transition from other hematopoietic diseases (myeloproliferative disorders)	
Blackfan-Diamond syndrome		

Table 11.3 • Clinical Findings in Acute Leukemia

Pathogenesis	Signs and Symptoms
<i>Bone Marrow Infiltration</i>	
Neutropenia	Fever, infection
Anemia	Pallor, dyspnea, lethargy
Thrombocytopenia	Bleeding, petechiae, ecchymosis, intracranial hematoma and gastrointestinal or conjunctival hemorrhage (rare)
<i>Medullary Infiltration</i>	
Marrow	Bone pain and tenderness, limp, arthralgia
<i>Extramedullary Infiltration</i>	
Liver, spleen, lymph nodes, thymus	Organomegaly
Central nervous system	Neurological complications including dizziness, headache, vomiting, alteration of mental function
Gums, mouth	Gingival bleeding and hypertrophy
Skin	Lesions or granulocytic sarcoma

Table 23.3 Immunophenotypes of acute leukaemia.

Disease	Immunophenotype
AML	CD33, CD13, CD117 Monocytic cells: CD14, CD61 Megakaryoblasts: CD41, CD61 Erythroid: glycophorin, transferrin receptor (CD71)
ALL	
Early B-precursors (Pro-B)	CD19, TdT
Common ALL	CD10, CD19, cyt CD22, TdT
Pre B-ALL	cyIg, CD19, cyt CD22, TdT
B-ALL	sMIg, CD19, CD20
T-ALL	CD7, cytCD3, TdT

CD34 is a marker of haemopoietic stem cells and may be positive in both AML and ALL.

ALL, acute lymphoblastic leukaemia; AML, acute myeloid leukaemia; B-ALL, B cell ALL; CyIg, cytoplasmic immunoglobulin; sMIg, surface membrane immunoglobulin; T-ALL, T cell ALL; TdT, terminal deoxynucleotidyl transferase.

Table 11.4 • Cytochemical Reactions in Acute Leukemia

Cytochemical Reaction	Cellular Element Stained	Blasts Identified
Myeloperoxidase (MPO)	Neutrophil primary granules	Myeloblasts strong positive; monoblasts faint positive
Sudan Black B (SBB)	Phospholipids	Myeloblasts strong positive; monoblasts faint positive
Specific esterase	Cellular enzyme	Myeloblasts strong positive
Nonspecific esterase (NSE)	Cellular enzyme	Monoblasts strong positive
Terminal deoxynucleotidyl transferase (TdT)	Intranuclear enzyme	Lymphoblasts positive
Periodic acid-Schiff	Glycogen	Variable, coarse or block-like positivity often seen in lymphoblasts and pronormoblasts, myeloblasts usually negative although faint diffuse reaction may occasionally be seen

Table 11.8 • Chromosomal Alterations*

Chromosome Abnormality	Clinical Correlation
AML	t(8;21)(q22;q22) 11q23 Trisomy 7, 8, 13
AML with abnormal bone marrow eosinophils	inv(16)(p13q22) t(16;16)(p13;q22)
APL	t(15;17)(q22;q12)
AMML	t(8;16)(p11;p13)
AMonoL	t(9;11)(p22;q23)
B-ALL	Hyperdiploid >50 t(1;19)(q23;p13.3) t(12;21)(p13;q22)
T-ALL	t(1;14)(p32;q11.2) t(1;7)(q32;q35)

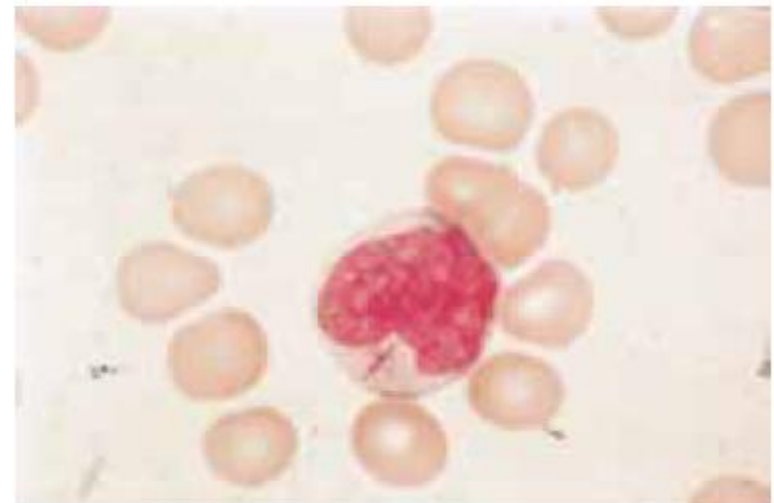

**Figure 11.2** Acute myeloid leukemia with t(8;21)(q22;q22). Note Auer rod in myeloblast.

Table 11.6 • FAB Classification of Acute Leukemia

Designation	Descriptive Name
M0	Acute myeloblastic leukemia, minimally differentiated
M1	Acute myeloblastic leukemia without maturation
M2	Acute myeloblastic leukemia with maturation
M3	Acute promyelocytic leukemia, hypergranular
M3v	Acute promyelocytic leukemia, microgranular
M4	Acute myelomonocytic leukemia
M4Eo	Acute myelomonocytic leukemia with eosinophilia
M5a	Acute monoblastic leukemia, poorly differentiated
M5b	Acute monoblastic leukemia, with differentiation
M6	Erythroleukemia
M7	Acute megakaryoblastic leukemia
L1*	Acute lymphoblastic leukemia
L2*	Acute lymphoblastic leukemia
L3*	Acute lymphoblastic leukemia, leukemic phase of Burkitt's lymphoma

*Based on blast morphology.

Table 11.7 • World Health Organization Classification of Acute Myeloid Leukemias

Acute myeloid leukemia with recurrent genetic abnormalities

- Acute myeloid leukemia with t(8;21)(q22;q22)
- Acute myeloid leukemia with abnormal bone marrow eosinophils
- inv(16)(p13q22) or t(16;16)(p13;q22)
- Acute promyelocytic leukemia (AML with t(15;17)(q22;q12))
- Acute myeloid leukemia with 11q23

Acute myeloid leukemia with multilineage dysplasia

Acute myeloid leukemia and myelodysplastic syndromes, therapy-related

Acute myeloid leukemia not otherwise categorized

- Acute myeloid leukemia minimally differentiated
- Acute myeloid leukemia without maturation
- Acute myeloid leukemia with maturation
- Acute myelomonocytic leukemia
- Acute monoblastic and monocytic leukemia
- Acute erythroid leukemia
- Acute megakaryoblastic leukemia
- Acute basophilic leukemia
- Acute panmyelosis with myelofibrosis
- Myeloid sarcoma

Acute leukemia of ambiguous lineage

- Undifferentiated acute leukemia
- Bilineal acute leukemia
- Biphenotypic acute leukemia

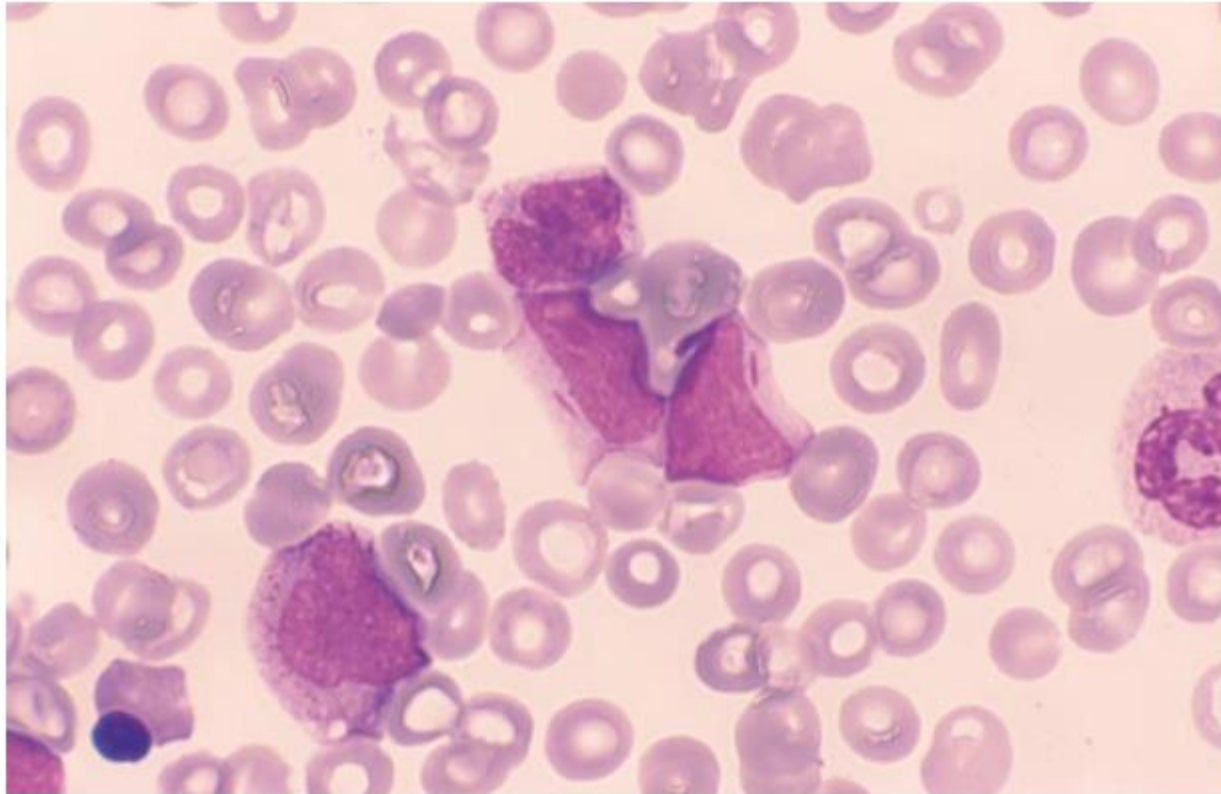

Figure 13–4 Acute myelogenous leukemia (AML) blood smear. The two cells in the center contain Auer rods.

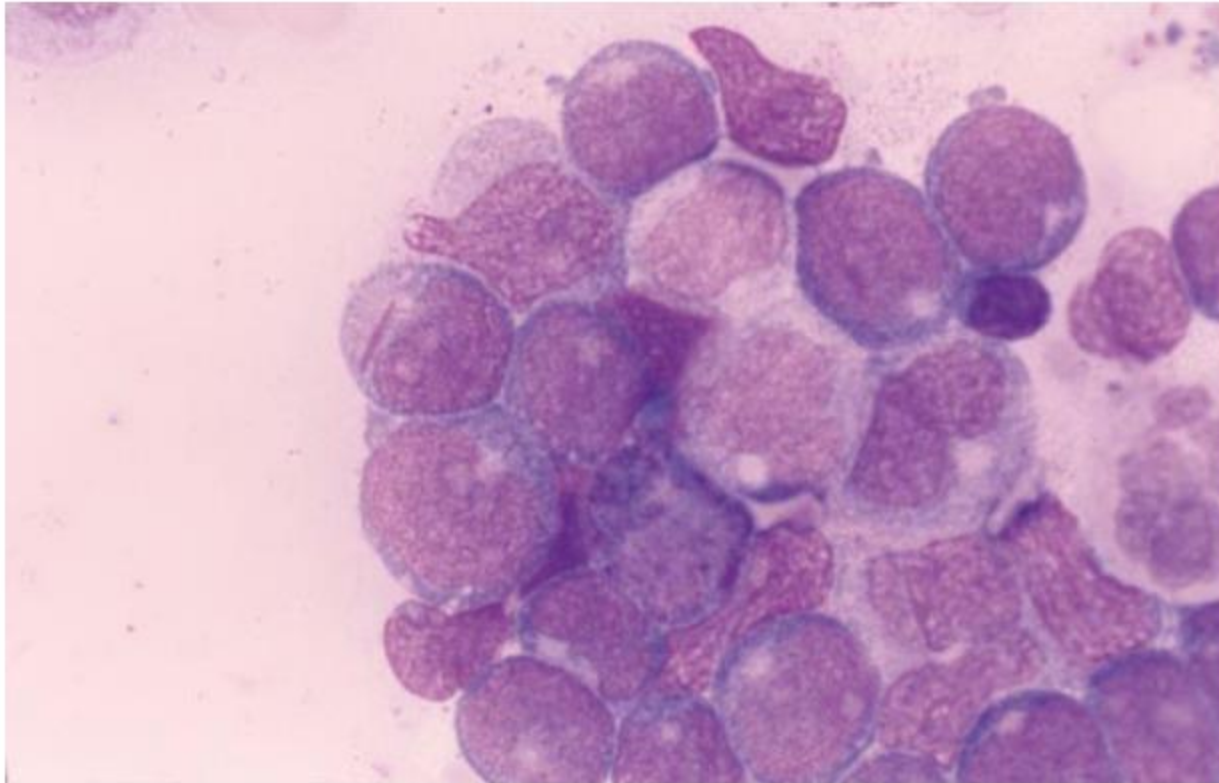

Figure 13–5 Acute myelogenous leukemia (AML) bone marrow aspirate. Note the prominent Auer rod in the cell on the edge of the cluster.

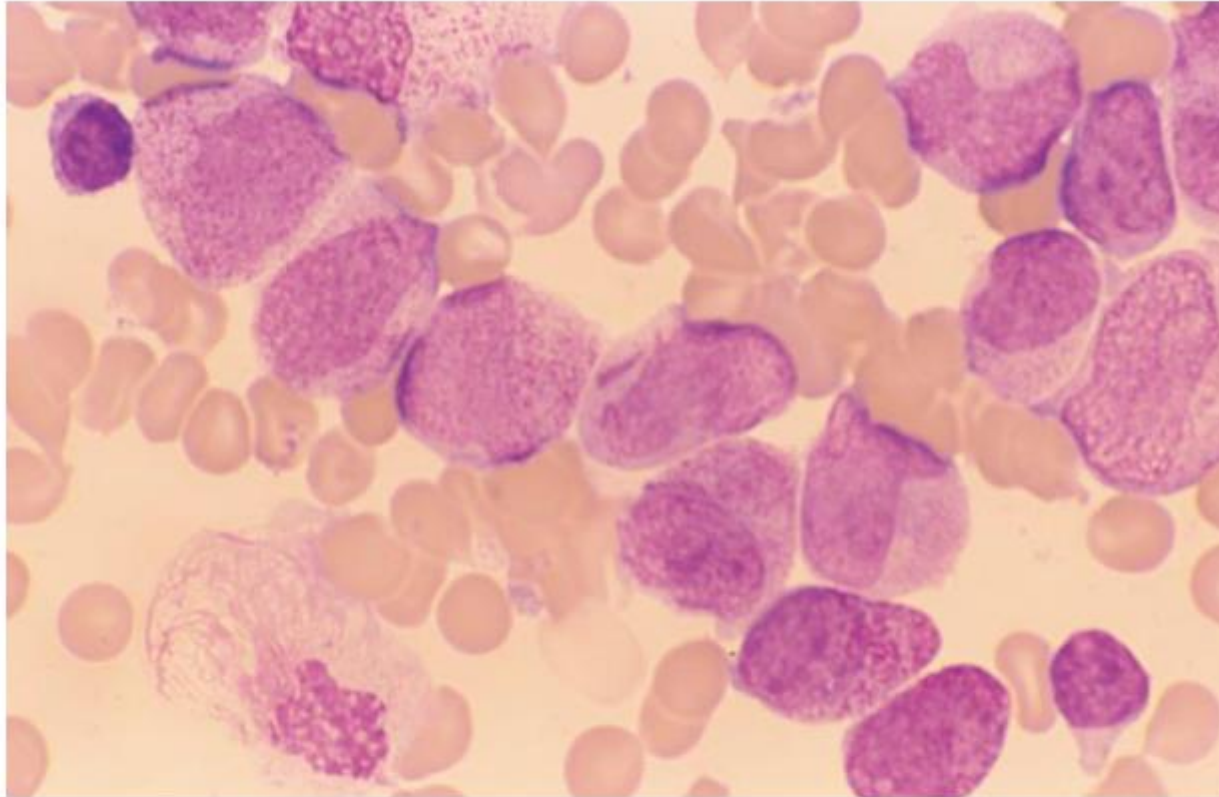

Figure 13–7 Acute promyelocytic leukemia (FAB AML-M3) bone marrow aspirate. Note the prominent Auer rod in the center cell.

Table 32–15 Key Features of the Major Acute Myeloid Leukemias (AML)

Category	Cell morphology	Cell surface markers	Cytogenetics	Prognosis
AML with t(8;21)	Large blasts, with abundant basophilic cytoplasm, Auer rods, dysplasia, abnormal granules, maturing granulocytes	CD 13, 33, 117, CD19, CD34	t(8;21)(q22;q22) <i>AML1/ETO</i>	More favorable than AML without recurrent genetic abnormality
AML with inv(16)	Blasts with both monocytic and neutrophilic differentiation, increased eosinophils/immature eosinophils	CD 13, 33, 14, 4, 64	inv(16)(p13;q22) or t(16;16)(p13;q22)	Superior to other AML
Acute promyelocytic leukemia	Promyelocytes with azurophilic granules, Auer rods	CD 13, 33 CD2±, DR–	t(15;17)(q22;q12) <i>PML/RARα</i> Variants all involve 17q12	Good if responsive to ATRA
AML with 11q23	Variable. Monocytic differentiation seen in t(9;11)	CD 13, 33, 34, ± 56, 57. CD 14, 4, 36 with monocytic differentiation	t(9;11)(p22;q23), others	Less favorable than other AML
AML, therapy related	Multilineage dysplasia, RS, increased basophils	CD 13, 33, 34, ± 56, 57	11q23 abnormality seen with topoisomerase II inhibitor-associated AML	Median survival < 3 years
AML, not otherwise categorized				
AML, minimally differentiated	M0 in FAB. Myeloblasts, < 3% positive for SBB, MPO or ANA	CD 13, 33, 117 in ≥ 20% of blasts	Nonspecific/not available	Poor
AML without maturation	M1 in FAB. Myeloblasts ≥ 90% of nonerythroids in BM, ≥ 3% positive for SBB or MPO	CD 13, 33, 117	Nonspecific/not available	Poor
AML with maturation	M2 in FAB. Same as for AML with t(8;21)	CD 13, 33, 117	Nonspecific/not available	Variable. Less favorable than AML with t(8;21)
Acute myelomonocytic leukemia	M4 in FAB. Monocytic cells 20–79%, granulocytic 30–80% of nonerythroids	CD 13, 33, 14, 4, 11b, 11c, 64, 36, 68	Nonspecific/not available	Variable. Less favorable than AML with inv(16)
Acute monoblastic/monocytic	M5 in FAB. ≥ 80% of nonerythroids are monoblasts (M5a) or show monocytic diff (M5b)	CD 13, 33, 117, 14, 4, 11b, 11c, 64, 68, 36	t(8;16)(p11; p13) seen in some acute monocytic leukemia cases Nonspecific/not available	Poor
Erythroleukemia	M6 in FAB. ≥ 50% erythroblasts and ≥ 20% myeloblasts in nonerythroids. Pure erythroleukemia without myeloid blasts is rare	Glycophorin A, Hb A in erythroid blasts; CD 13, 33, 117 in myeloblasts	Nonspecific	Poor
Acute megakaryoblastic leukemia	Polymorphic megakaryoblasts, may simulate lymphoblasts. PB may show megakaryocytic fragments	CD 41, 61, 36, often CD 13, 33	Nonspecific in adults. Infants may show t(1;22)(p13;q13)	Poor, especially with t(1;22)

Table 11.9 • FAB Morphological Classification of Acute Lymphoblastic Leukemia

Feature	L1	L2	L3
Cell size	Small, regular	Large, mixed sizes	Large
Nuclear chromatin	Fine or condensed	Fine or condensed	Fine
Nuclear shape	Regular, cleft or indentation possible	Irregular, cleft or indentation more common	Regular, round or oval
Nucleoli	Indistinct	1 to 2, prominent	1 to 2, prominent
Cytoplasm	Scant	Variable, often moderately abundant	Deeply basophilic, vacuolated

Table 11.10 • Prognostic Factors in Acute Lymphoblastic Leukemia

Risk Factors	Favorable	Unfavorable
WBC Count	$<10 \times 10^9/L$	$>50 \times 10^9/L$
Hemoglobin	$<10 \text{ g/dL}$	$>7 \text{ g/dL}$
Age	2 to 9 years	<2 and >10 years
Race	White	Black
Sex	Female	Male
Response to treatment	<14 days	>28 days
CNS leukemia	Absent	Present
Immunophenotype	Precursor B-cell	Precursor T-cell or mixed lineage
Cytogenetic	Hyperploidy >50 $t(12;21)(p13;q22)$	Hypoploidy Translocations, especially $t(9;22)(q34;q11.2)$ $t(1;19)(q23;p13.3)$ $t(4;11)(q21;q23)$

Table 13–2

WHO Classification of ALL

Precursor B-cell ALL:

Cytogenetic subgroups (with oncogenes involved):

t(9;22)(q34;q11); *BCR/ABL* (the *Philadelphia chromosome*)

t(v;11q23); *MLL* rearranged (*MLL* = *myeloid-lymphoid leukemia gene*)

t(1;19)(q23;p13); *E2A/PBX1*

t(12;21)(p12;q22); *TEL/AML1*

Precursor T-cell ALL

Burkitt-cell leukemia

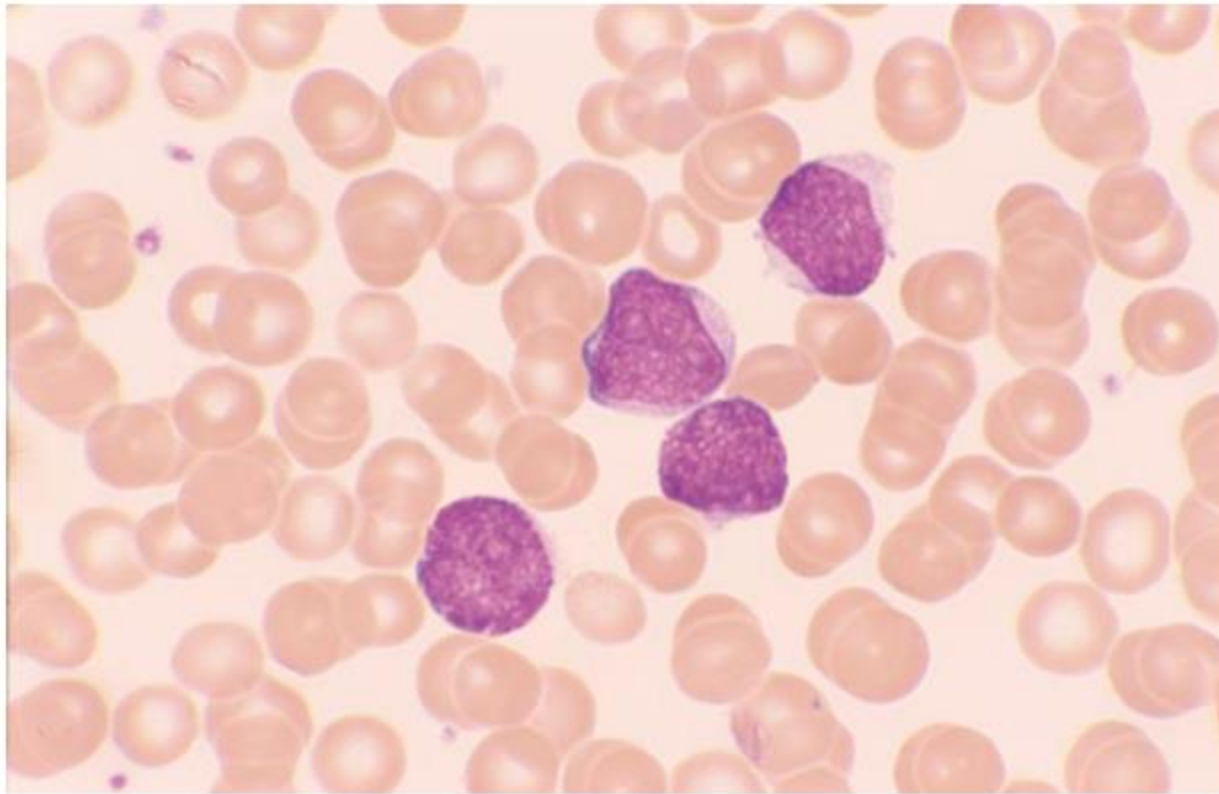

Figure 13–1 Acute lymphoblastic leukemia (ALL) blood smear.

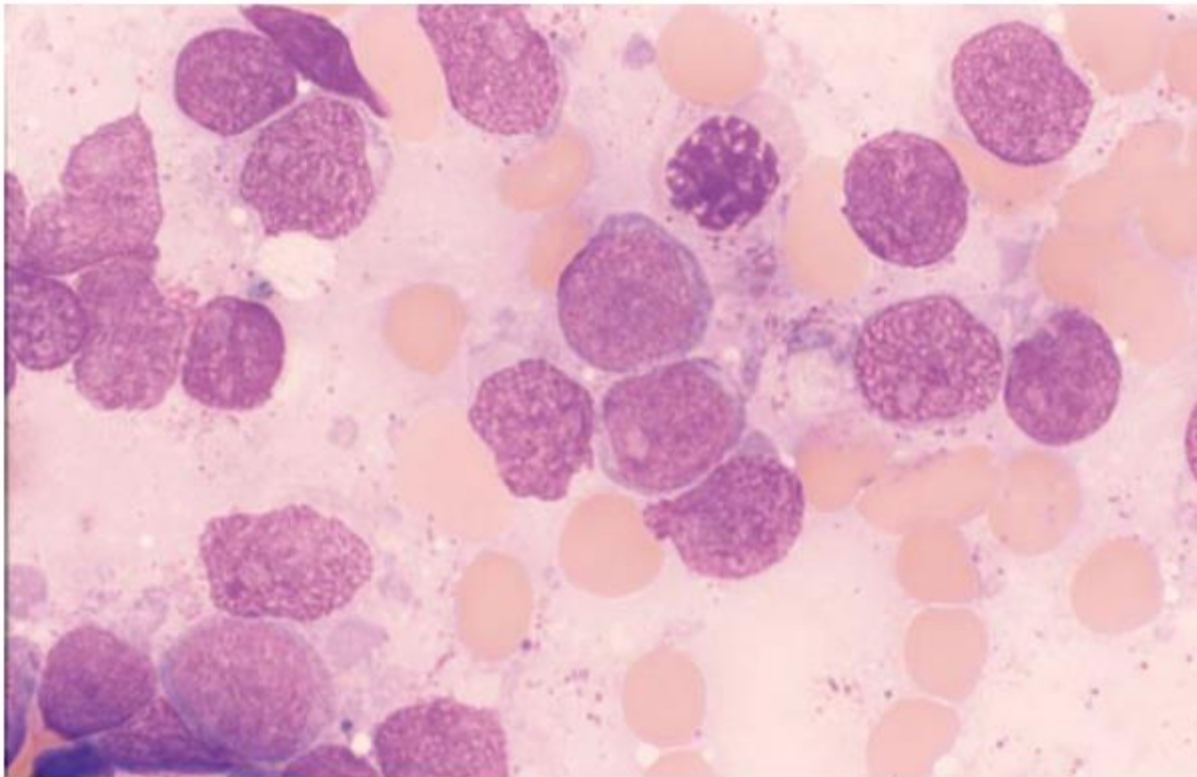

Figure 13–2 Acute lymphoblastic leukemia (ALL) bone marrow aspirate.

Important Chromosomal Aberrations in Acute Lymphoblastic Leukemia

<i>Translocation</i>	<i>Genes involved</i>		<i>Function</i>	<i>Frequency</i>
t(9;22) (q34;q11)	<i>BCR</i> <i>ABL</i>	↓	Unknown Tyrosine kinase	Adults 20–30% Children 5%
t(1;19) (q23;p13)	<i>E2A</i> <i>PBX1</i>		bHLH transcription factor Homeotic	Adults 2% Children 5%
t(11;v)	<i>MLL</i>	↓	Trithorax-like	3–7% (75% in infants)
(q23;v)	Variable		Variable	
t(12;21) (p13;q22)	<i>TEL</i> <i>AML1</i>	↑	Ets-like transcription factor Runt-like transcription factor	Adults 3% Children 25%
t(17;19) (q22;p13)	<i>E2A</i> <i>HLF</i>		bHLH transcription factor bZIP transcription factor	<1%
t(8;14) (q24;q32)	<i>MYC</i> <i>IgH</i>		bHLH transcription factor Immunoglobulin enhancer	2–5%
t(8;14) (q24;q11)	<i>MYC</i> <i>TCRα</i>	↑	bHLH transcription factor T-cell receptor enhancer	<1%
t(1;14) (p32;q11)	<i>TAL1/SCL</i> <i>TCRδ</i>	↑	bHLH transcription factor T-cell receptor enhancer	<1%
t(11;14) (p15;q11)	<i>TTG2</i> <i>TCRδ</i>	↑	LIM protein T-cell receptor enhancer	1%
t(7;9) (q34;q34)	<i>TANI</i> <i>TCRβ</i>		Notch-like T-cell receptor enhancer	<1%

↑, Prognostically favorable; ↓, prognostically unfavorable.

bHLH, basic helix-loop-helix; bZIP, basic leucine zipper.

Modified from Sallan et al. Educational brochure, American Society of Hematology, 1997.

Immunological Classification of Acute Lymphoblastic Leukemias (ALLs)

<i>Type of ALL</i>	<i>HLA-DR</i>	<i>TdT</i>	<i>CD10</i>	<i>CD19^a</i>	<i>CyIg</i>	<i>SIg</i>	<i>CD7</i>	<i>CyCD3</i>	<i>Frequency</i>	
									<i>Adults</i>	<i>Children</i>
Pro-B-ALL	+	+	0	+	0	0	0	0	4–10%	7%
Common ALL	+	+	+	+	0	0	0	0	50–60%	70%
Pre-B-ALL	+	+	+	+	+	0	0	0	≈10%	≈15%
B-ALL	+	0	+/-	+	+/-	++	0	0	3–4%	2–3%
Early T-ALL	0	+	0/+	0	0	0	+	+	7–10%	≈1%
T-ALL ^b	0	+	0/+	0	0	0	+	+	15–20%	≈10%

(+CD1a, CD2,
CD3)

CD, cluster of differentiation (*see* Appendix 2); CyIg, cytoplasmic immunoglobulin; SIg, surface immunoglobulin; CyCD3, cytoplasmic CD3.

^aAs accessory markers for B-lineage, CD79a and/or CD22 are useful.

^bThe subtype of thymic (cortical) ALL is characterized by the CD1a and has a better prognosis in adult patients

Table 12.1 • WHO Classification of Chronic Myeloproliferative Diseases

Chronic myelogenous leukemia [Ph chromosome, t(9;22) (q34;q11). *BCR-ABL* positive]

Chronic neutrophilic leukemia

Chronic eosinophilic leukemia (hypereosinophilic syndrome)

Polycythemia vera

Chronic idiopathic myelofibrosis

Essential thrombocythemia

Chronic myeloproliferative disease unclassifiable

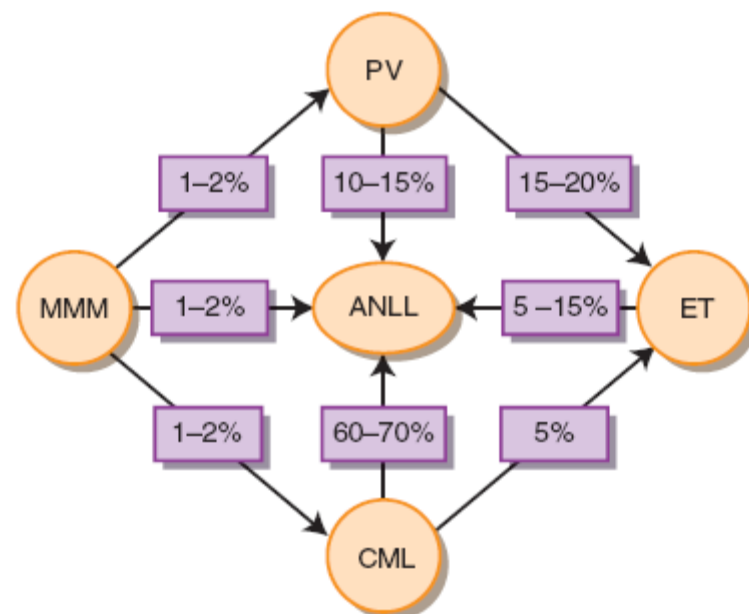

Figure 12.1 Interrelationships of the CMPDs.

Table 12.2 • Characteristics of Chronic Myeloproliferative Disorders

CMPD	Cell Line	WBC	Bone Marrow Fibrosis	Philadelphia Chromosome (Ph ¹)	Organ Involvement
Chronic myelogenous leukemia (CML)	Myeloid	Increased	Variable	Present	Splenomegaly Hepatomegaly
Polycythemia vera (PV)	Erythroid, myeloid megakaryocyte	Increased	None	Absent	Splenomegaly Hepatomegaly
Myelofibrosis with myeloid metaplasia (MMM)	Teardrop, erythrocytes Fibroblasts	Variable	Increased	Absent	Splenomegaly Hepatomegaly
Essential thrombocythemia (ET)	Megakaryocyte	Normal	None	Absent	Splenomegaly

- (a) The Philadelphia chromosome is an abnormal chromosome 22 caused by translocation of part of long arm (q) of chromosome 22 to chromosome 9, and reciprocal translocation of part of chromosome 9, including the ABL oncogene, to a specific breakpoint cluster region (BCR) of chromosome 22. A fusion gene results on the derived chromosome 22 which leads to the synthesis of an abnormal protein with tyrosine protein kinase activity that is much greater than that of the normal ABL protein.



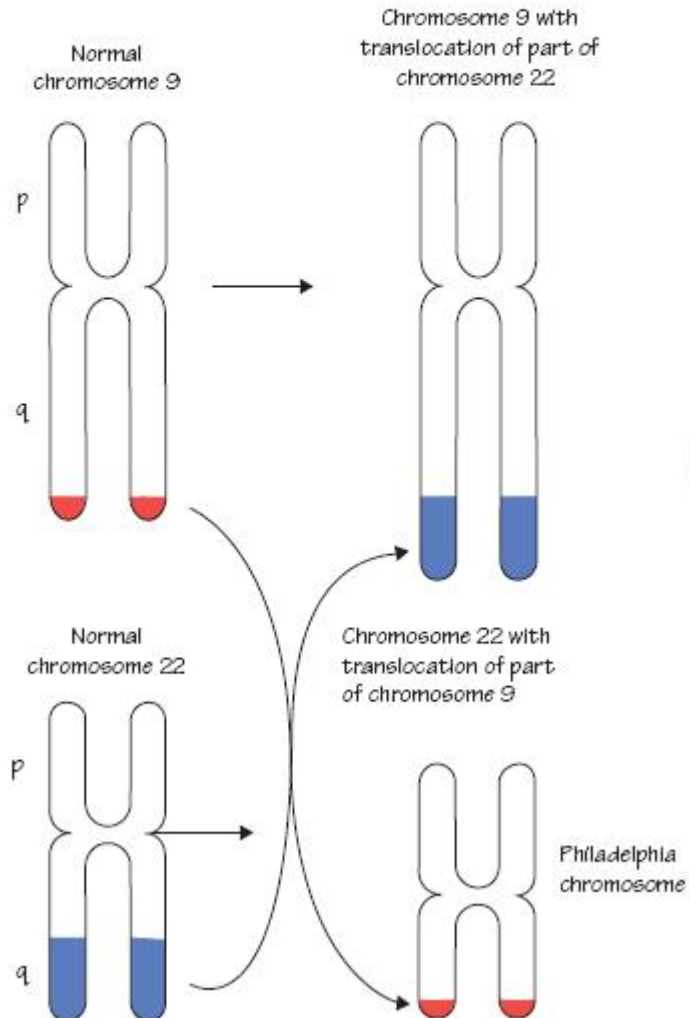

- (b) Chronic myeloid leukaemia (chronic phase): peripheral blood film, showing immature granulocytes (myelocytes, metamyelocytes) in the peripheral blood.



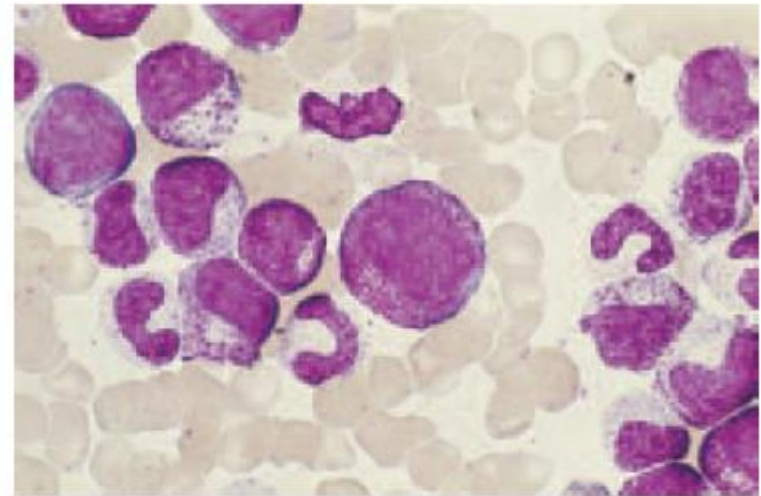

- (c) Chronic myeloid leukaemia: blast transformation. There is replacement by homogeneous blast cells.



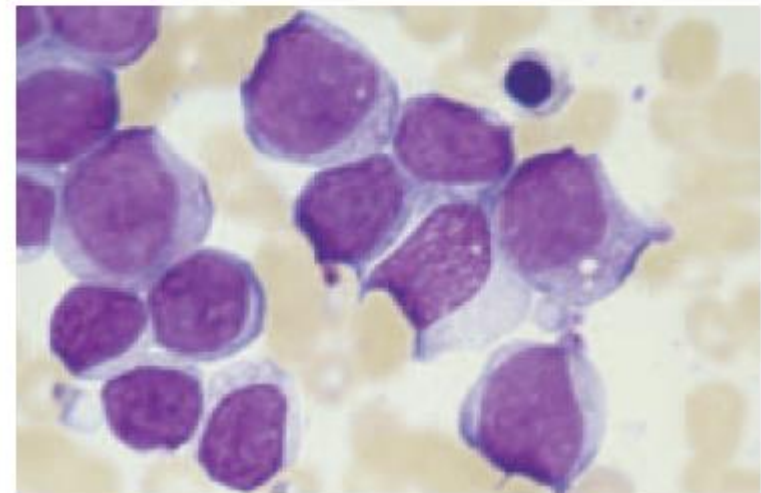

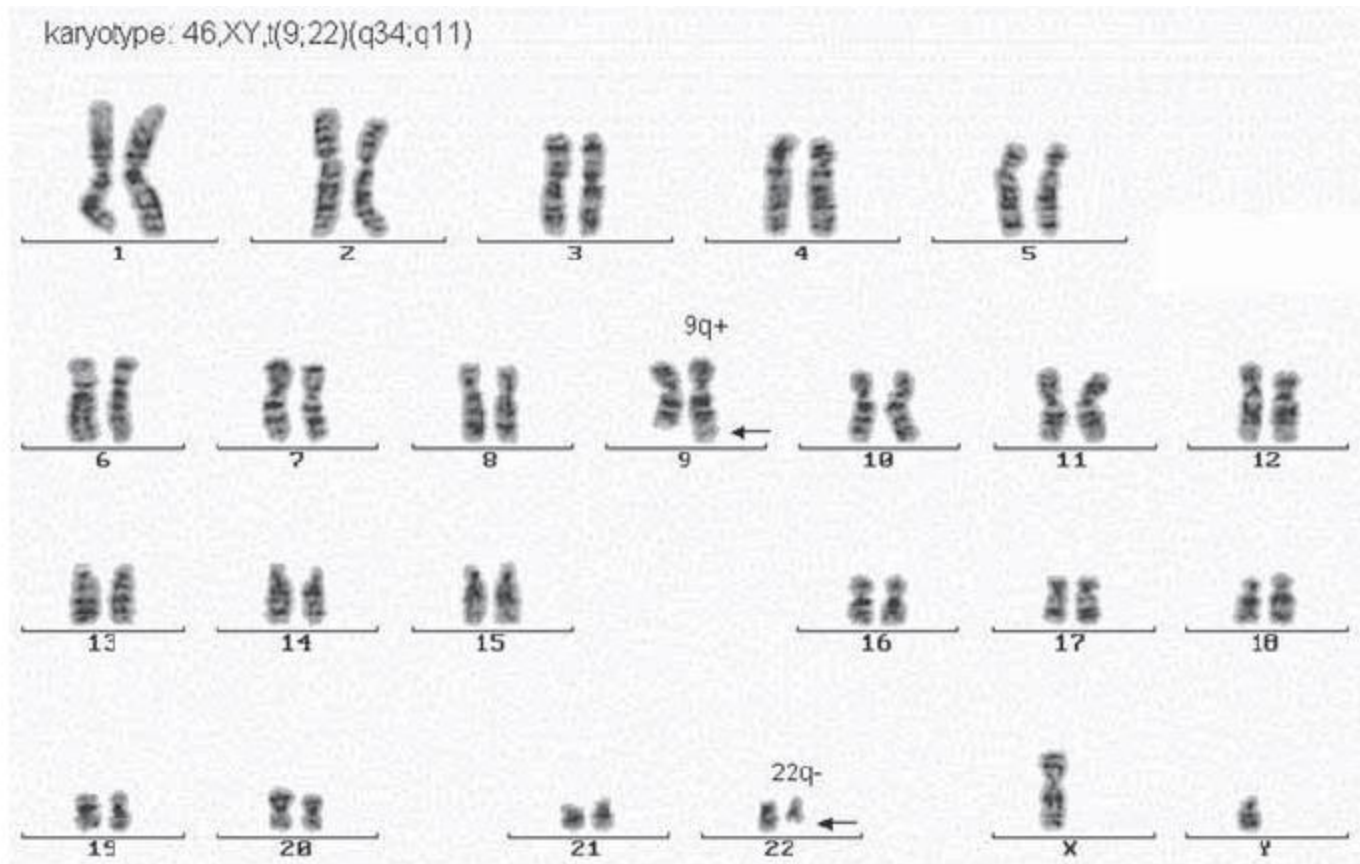

Fig. 8.1. Chronic myelogenous leukemia. Karyotype showing t(9;22).

Table 12.3 • Key Facts of CML

- Clonal stem cell disorder
- Marked leukocytosis with all stages of granulocyte maturation
- Hepatosplenomegaly
- Thrombocytosis is common in chronic phase
- Three phases: chronic, accelerated, blast
- Philadelphia chromosome
- *BCR-ABL* fusion gene
- LAP score <10

Table 12.6 • Key Facts of Polycythemia Vera

- Increase in all three cell lines
- Absolute increase in RCM
- Normal oxygen saturation
- Splenomegaly
- Recommended treatment is phlebotomy
- Thrombosis and hemorrhage

Table 12.4 • Peripheral Blood and Bone Marrow Findings in the Three Phases of CML

	Chronic Phase	Accelerated Phase	Blast Phase
<i>Peripheral blood</i>	Leukocytosis with the presence of neutrophils in all stages of maturation Blasts >2% Increased basophils Increased eosinophils Thrombocytosis Mild anemia NRBs	Increase in promyelocytes Blasts increased Basophils >20% Increase in circulation NRBs Erythrocytes Persistent thrombocytopenia Anemia	Blasts >20% Increase in promyelocytes Increase in basophils and eosinophils Thrombocytopenia
<i>Bone marrow</i>	Hyperplasia myeloid Blasts <5% M:E ratio 10:1 Increased immature forms of basophils Reduced erythrocytes Increased megakaryocytes	Dysplasia Blasts >5% <20 Left shift of mature neutrophils Increased basophils Megakaryocytic proliferation in sheets and clusters Fibrosis	Blasts >20% Large clusters of blasts Increased fibrosis Marked dysplasia of all three cell lines

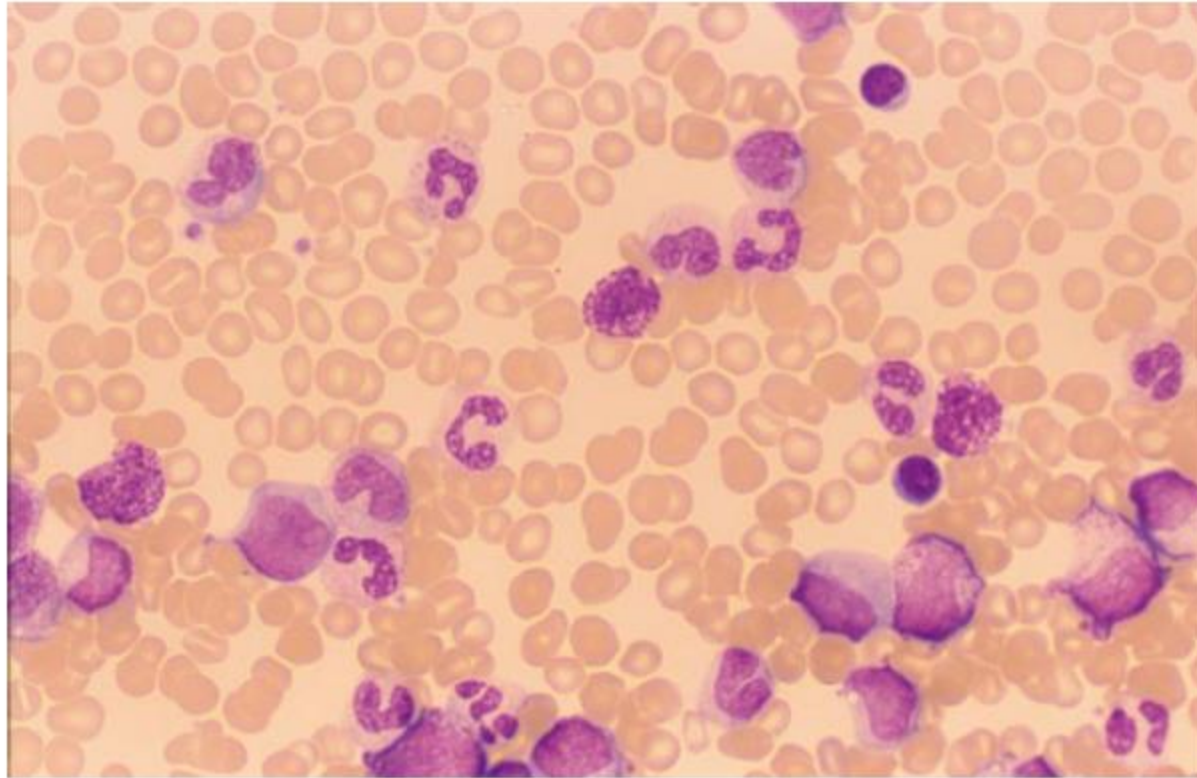

Figure 14–1 Chronic myelogenous leukemia blood smear. All stages of granulocyte maturation are present, with a predominance of mature forms; several basophils are present.

Characteristics of Atypical Chronic Myelogenous Leukemia

Median age: 60s

Slight male predominance

Monocytosis: 3–10% of WBC

Dysplastic changes

No basophilia

Anemia and thrombocytopenia common

Splenomegaly mild or absent

No Philadelphia chromosome or *bcr/abl* rearrangement

Short survival

Characteristics of Juvenile Myelomonocytic Leukemia

Age below 4 years

Slight male predominance

Fever

Hepatosplenomegaly and lymphadenopathy

Skin rashes

Leukocytosis 20,000–30,000/ μ L with monocytosis $>1,000/\mu$ L

Anemia and thrombocytopenia

Fetal erythropoiesis: increased Hb F, decreased Hb A₂

Associated with neurofibromatosis type 1

Characteristics of Chronic Myelomonocytic Leukemia

Older age group (median ~60–70 years)
Males > females
Monocytosis >1,000/ μ L in blood; >5% monocytes in bone marrow
Myelodysplastic changes
Variable WBC count: decreased to increased
Hepatosplenomegaly in ~25%
Variable clinical course
Transformation to AML in ~15%

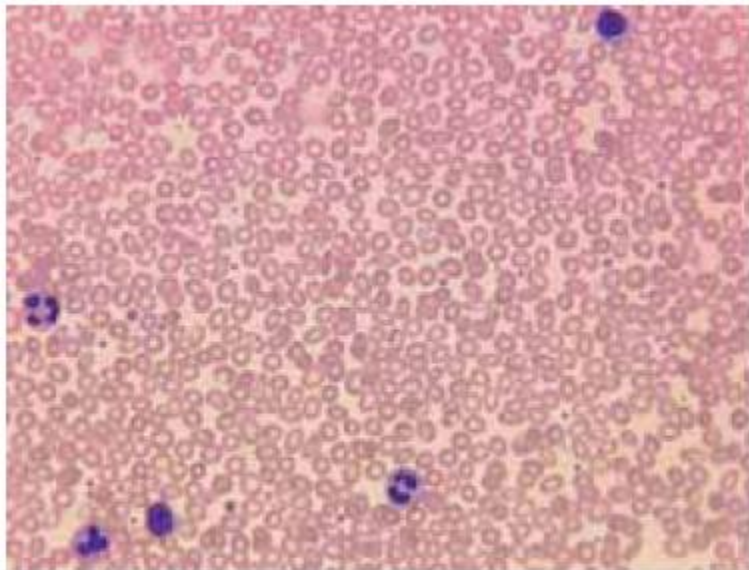

Figure 12.3 Increased RBCs in PV.

Table 12.7 • Causes of Secondary Erythrocytosis

- Hypertension
- Arterial hypoxemia
- Impaired tissue oxygen delivery
- Smoking
- Renal lesions
- Renal disease
- Endocrine lesions
- Drugs
- Alcohol
- Hepatic lesions

Table 14–8

Causes of Bone Marrow Fibrosis

Neoplastic Causes	Non-neoplastic Causes
Chronic myeloproliferative disorders: <ul style="list-style-type: none">• Idiopathic myelofibrosis (IM)• Chronic myelogenous leukemia (CML)• Polycythemia vera (p. vera)	Granulomatous diseases: <ul style="list-style-type: none">• Mycobacterial infections• Fungal infections• Sarcoidosis
Acute megakaryoblastic leukemia (FAB-M7)	Paget's disease of bone
Myelodysplasia with myelofibrosis	Hypoparathyroidism
Hairy cell leukemia	Hyperparathyroidism
Acute lymphoblastic leukemia	Renal osteodystrophy
Multiple myeloma	Osteoporosis
Metastatic carcinoma	Vitamin D deficiency
Systemic mastocytosis	Autoimmune diseases: <ul style="list-style-type: none">• Systemic lupus erythematosus (SLE)• Systemic sclerosis

Adapted from Lee RG, Foerster J, Lukons J, et al, editors. Wintrobe's clinical hematology, 10th ed. Baltimore: Williams & Wilkins, 1999. p. 2391.

Table 12.8 • Diagnostic Criteria for Polycythemia Vera

A1	Elevated RCM >25% above mean normal predicated Hgb >18.5 g/dL in men or 16.5 g/dL in women
A2	No cause or absence of secondary erythrocytosis
A3	Splenomegaly
A4	Presence of JAK2 V617 F mutation or other cytogenetic abnormalities in hemopoietic cells
A5	Endogenous erythroid colony formation in vitro
B1	Thrombocytosis $>400 \times 10^9/L$
B2	WBC $>12 \times 10^9/L$
B3	Bone marrow biopsy presenting with panmyelosis with prominent and megakaryocytic proliferation
B4	Low serum erythropoietin levels

Table 12.9 • Key Facts of Myelofibrosis

- Leukoerythroblastosis
- Extramedullary hematopoiesis
- Fibrosis of the bone marrow/reticulin silver stain
- Teardrop RBCs
- Absence of the Philadelphia chromosome
- Hepatosplenomegaly

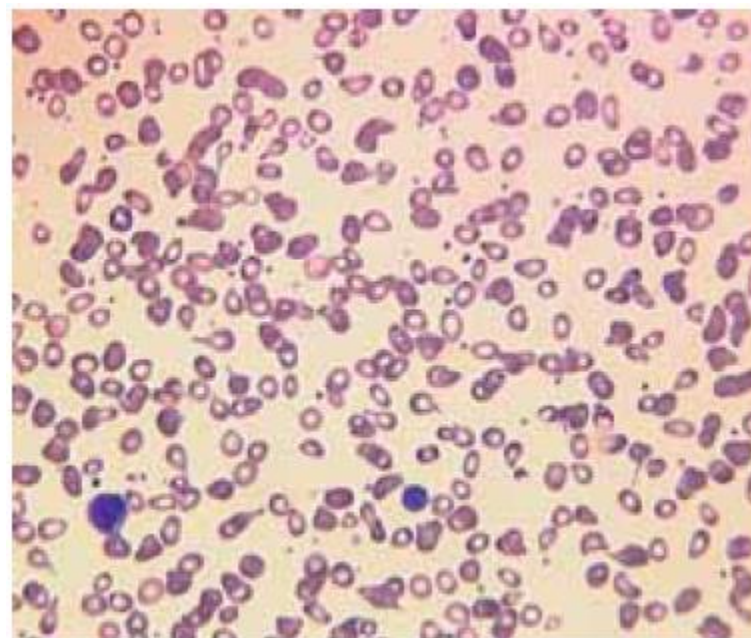

Figure 12.4 Teardrop RBCs in MMM.

Table 12.10 • Diagnostic Criteria for Myelofibrosis

Clinical Criteria

A1	No preceding or allied subtype of CMPDs
A2	Early clinical stages Normal hemoglobin Slight or moderate splenomegaly Thrombocythemia platelets $>400 \times 10^9/L$
A3	Intermediate clinical stage Anemia Definitive leukoerythroblastic blood picture/teardrop RBCs Splenomegaly No advance signs
A4	Advanced clinical stage Anemia One or more adverse signs

Pathological Criteria

B1	Megakaryocytic and granulocytic proliferation Reduction RBC precursors Abnormal giant-sized megakaryocytes
----	--

Table 12.11 • Key Facts for Essential Thrombocythemia

- Marked thrombocytosis (platelet count $>600 \times 10^9/L$)
- Usually no fibrosis
- Neurological manifestations
- Abnormal platelet function
- Megakaryocyte fragments in both peripheral blood and bone marrow
- Absent Philadelphia chromosome

Table 12.13 • Diagnostic Criteria for Essential Thrombocythemia

I.	Platelet count $>600 \times 10^9/L$
II.	Hematocrit <40 or normal RBC mass (males <36 mL/kg, females <32 mL/kg)
III.	Stainable iron in marrow or normal serum ferritin or normal RBC mean corpuscular volume
IV.	Absent Philadelphia chromosome or <i>BCR-ABL</i> gene rearrangement
V.	Collagen fibrosis of marrow A. Absent or B. $<1/3$ of biopsy involved and neither marked splenomegaly nor a leukoerythroblastic reaction
VI.	No cytogenetic or morphological evidence for a myelodysplastic syndrome
VII.	No cause for reactive thrombocytosis

Table 12.14 • Differentiation of Myeloproliferative Disorders

Laboratory Findings	Chronic Myelogenous Leukemia	Myelofibrosis With Myeloid Metaplasia	Polycythemia Vera	Essential Thrombocythemia
Hematocrit	Normal/decreased	Decreased	Marked increased	Normal/decreased
WBC	Marked neutrophilia with a shift to the left Basophilia and eosinophilia	Increased Left shift with myeloblasts (occ) Basophilia and eosinophilia	Normal/increased Leukocytosis with neutrophilia and basophilia	Normal/increased Leukocytosis usually mild
RBC	Normal Few nRBCs	Teardrop reticulocytosis nRBCs	Normal morphology as disease progresses; iron deficiency	Normal morphology and maturation
Immature granulocytes	Increased	Increased	Absent or shift	Rare
LAP	Decreased	Normal/increased	Increased	Normal

Laboratory Findings	Chronic Myelogenous Leukemia	Myelofibrosis With Myeloid Metaplasia	Polycythemia Vera	Essential Thrombocythemia
Platelets	Normal/increased Enlarged and fragments	Normal/decreased/ increased Giant and abnormal megakaryocytes present	Increased	Increased Platelet count >600,000/ μ L Giant size Bizarre shapes Micromegakaryocytes and megakaryocytic fragments
Ph chromosome	Present	Absent	Absent	Absent
Spleen	Normal/increased	Increased	Increased	Normal/increased
Bone marrow	Hypercellular predominantly granulocytic decreased iron stores	Increased fibrosis Megakaryocytic hyperplasia RBCs and WBCs usually normal Bone marrow aspirate DRY TAP	Hypercellular moderate to severe All three lines increased with normal maturation Decreased iron stores	Hypercellular mild to moderate Megakaryocytic hyperplasia Clusters and sheets of megakaryocytes Some marrow fibrosis
Diagnostic criteria	Complete rainbow of all stages of neutrophil maturation Less than 5% blasts in peripheral blood Ph chromosome present in 90% to 95% of cases Three clinical phases: Chronic Accelerated Blast	Leukoerythroblastic picture with tear-drop RBCs Fibrotic marrow as disease progresses Enlarged spleen	Excessive RBC production Increased red cell volume, normal O_2 saturation, all three lines increased Enlarged spleen	Platelet count greater than 600,000/ μ L with no known cause for reactive thrombocytosis Complications of thrombosis and hemorrhage

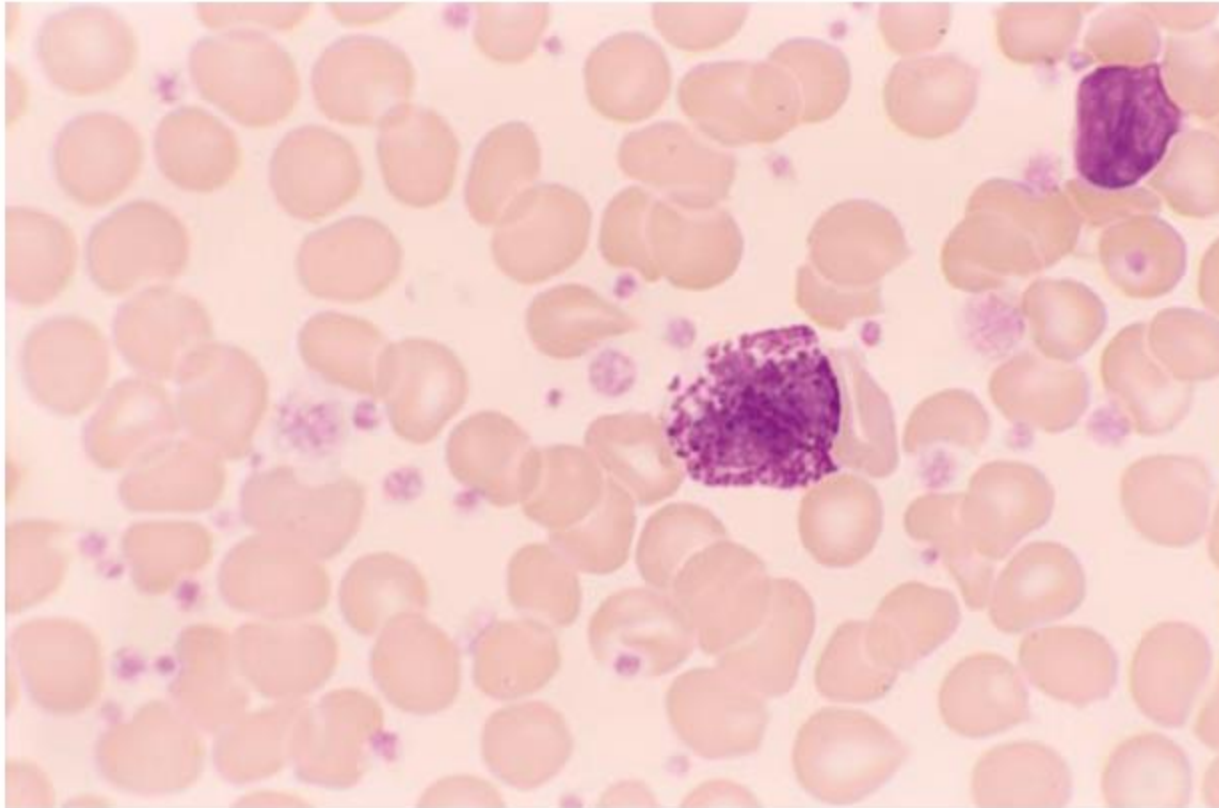

Figure 14-2 Primary thrombocythemia blood smear. Platelets are markedly increased; a basophils is present in the center. The cell in the top right is a megakaryocyte nuclear fragment.

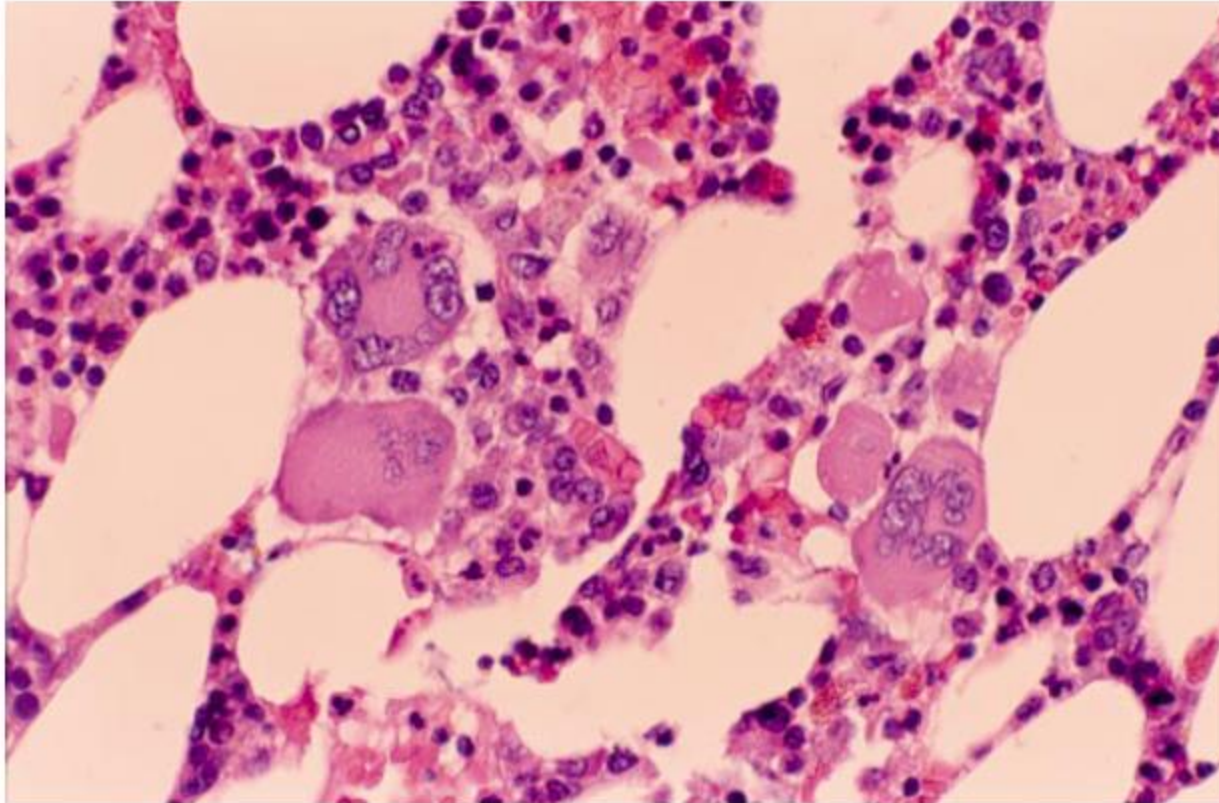

Figure 14–3 Primary thrombocythemia bone marrow biopsy. A cluster of megakaryocytes is present.

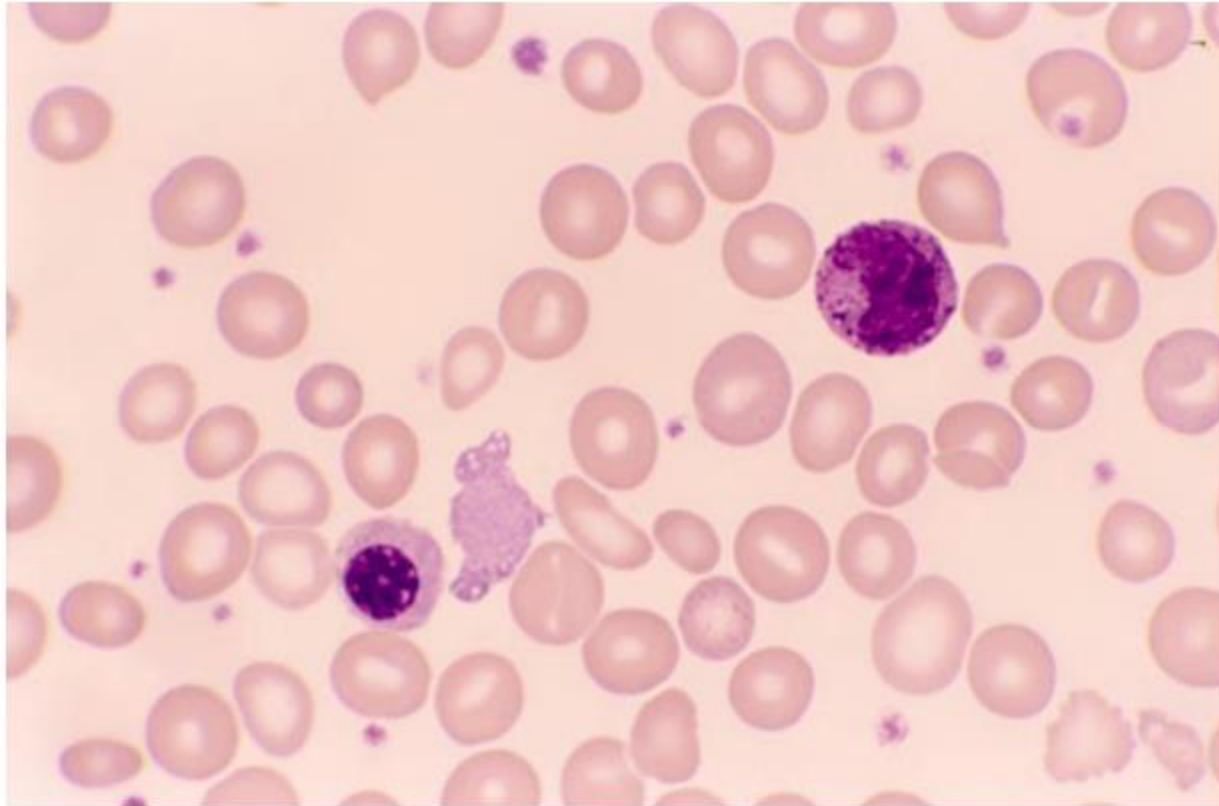

Figure 14–4 Idiopathic myelofibrosis blood smear. Nucleated erythrocyte, bizarre platelet, and basophil are seen.

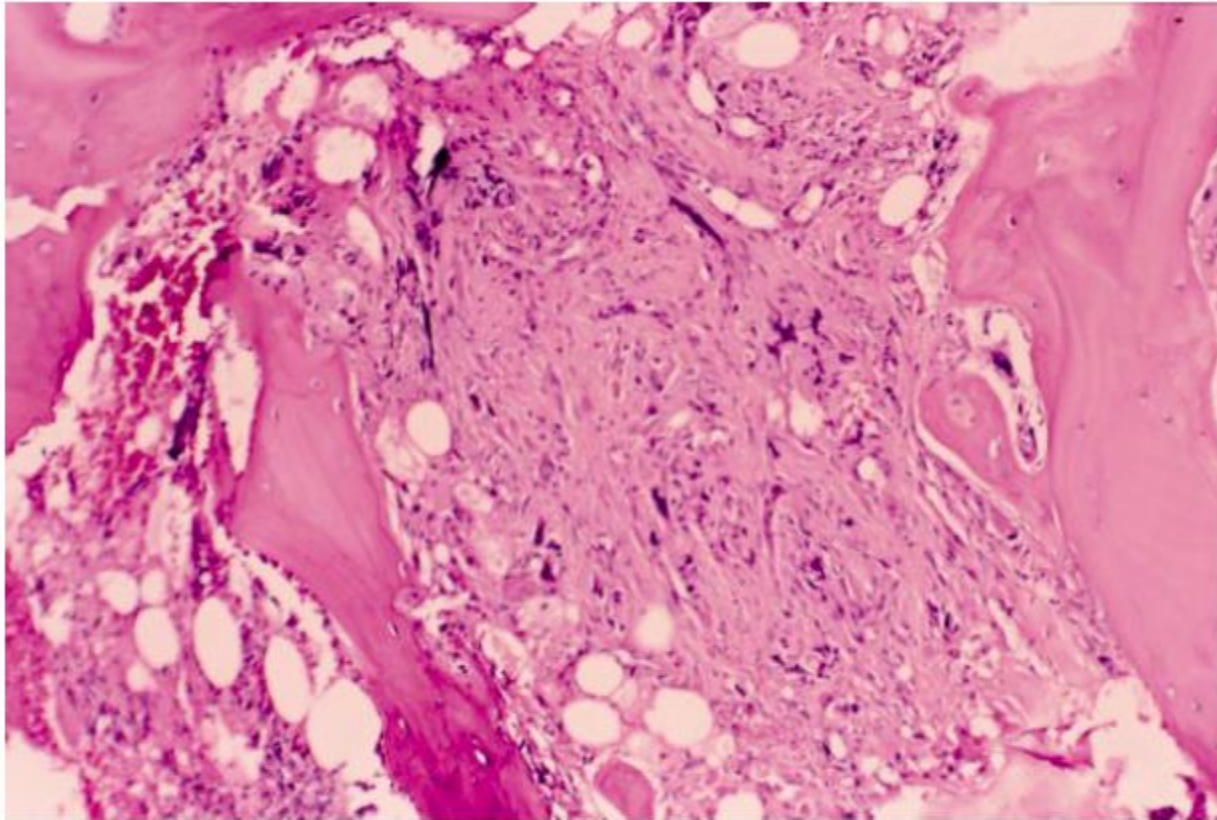

Figure 14-5 Idiopathic myelofibrosis bone marrow biopsy (hematoxylin and eosin stain). The solid pink area represents dense fibrosis.

The chronic lymphocytic leukemias are a heterogeneous group of conditions characterized by an *increased number of small, mature-appearing lymphocytes in the blood*. By far the most common is a proliferation of small B cells that express the T cell–associated antigen CD5; the term chronic lymphocytic leukemia (CLL) refers to this entity unless specified otherwise. This type of CLL is closely related to B-cell *diffuse small lymphocytic lymphoma* (SLL). Less common B-cell CLLs include *hairy cell leukemia* (HCL) and B-cell *prolymphocytic leukemia* (B-PLL). Patients with non-Hodgkin's lymphomas may develop lymphocytosis, and occasionally lymphocytosis is the presenting feature of the lymphoma.

Mature T-cell lymphoproliferations occur, but these are rare. They include *T-prolymphocytic leukemia* (T-PLL) and *large granular lymphocytic leukemia* (T- γ lymphocytosis). A form of T-cell proliferation designated *adult T-cell leukemia/lymphoma* (ATL/L) has been linked to the human T-cell lymphocytotropic virus I (HTLV-I). It is common in parts of the Far East, but rare in the United States. *Sézary syndrome* (SS) is a proliferation of T helper cells, related to a cutaneous T-cell lymphoma (mycosis fungoides).

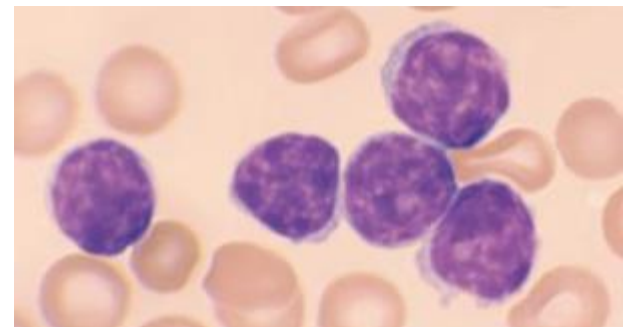

Table 13.1 • Modified Rai Staging for Chronic Lymphocytic Leukemia

Staging	Lymphocytes	Lymph Nodes	Spleen	Platelet Count	Survival
0	Increased				12.5 years
I	Increased	Enlarged			8.5 years
II	Increased	Enlarged/some	Enlarged		6 years
III	Increased	Enlarged/some	Enlarged		1.5 years
IV	Increased			Decreased	1.5 years

Binet Staging System for CLL

Stage	≥3 Lymphoid Sites	Hemoglobin <10 g/dL +/- Platelets <100,000/ μ L
A	—	—
B	+	—
C	+/-	+

A = lowest stage; B = intermediate; C = highest.

Table 25.1 Prognostic features of CLL.

	Favourable	Unfavourable
Sex	Female	Male
Stage	A	B,C
Lymphocyte doubling time	>1 year	<6 months
ZAP-70	Negative	Positive
Somatic mutation	Mutated	Germline
Cytogenetics	13q deletions	Trisomy 12, p53 deletions

Table 16–6

Features of Hairy Cell Leukemia

Circulating lymphocytes with filamentous cytoplasmic projections (hairy cells)
Splenomegaly with or without hepatomegaly
Neutropenia and monocytopenia
Positive tartrate-resistant acid phosphatase (**TRAP**) stain
Expression of CD11c, CD25, and CD103; absence of CD5

Table 13.2 • CD Markers in Hairy Cell Leukemia

- CD19
- CD20
- CD22
- CD11c—membrane adhesion
- CD25
- CD103

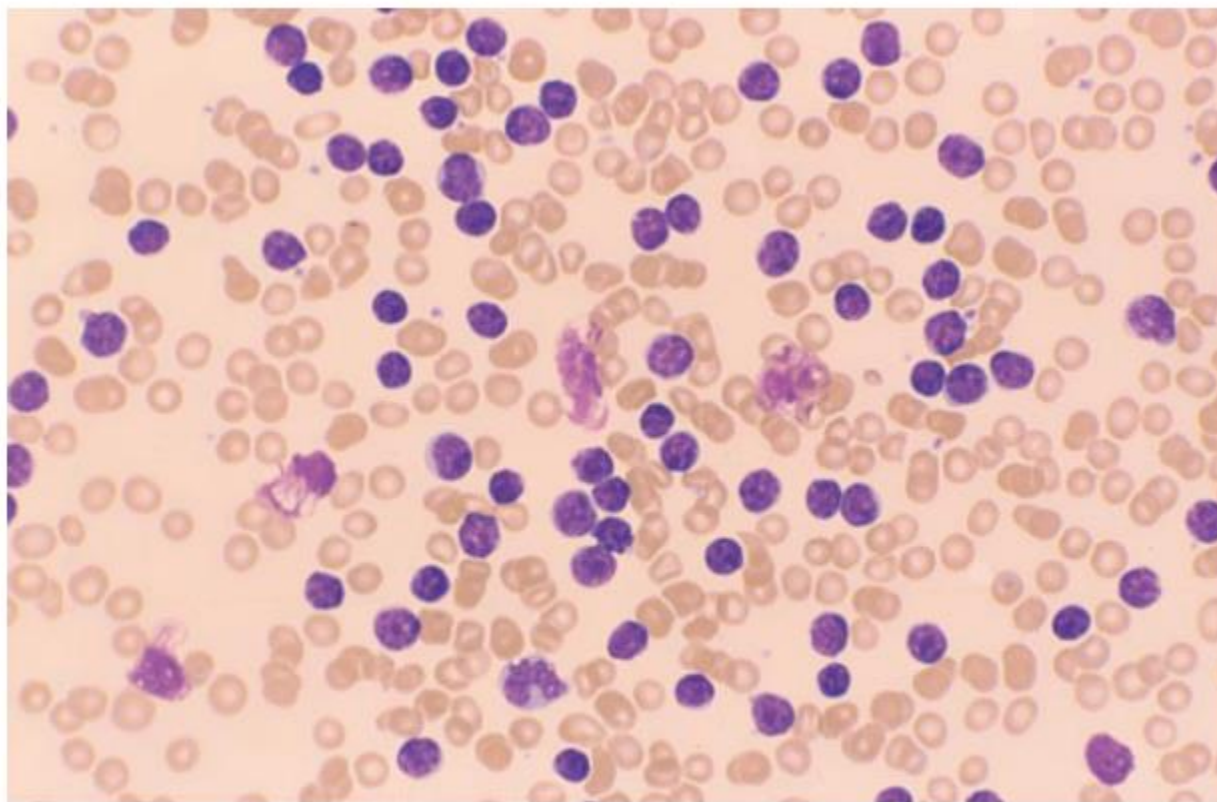

Figure 16–1 B-cell chronic lymphocytic leukemia, low power. Lymphocytosis of small mature-appearing lymphocytes. Numerous "smudge" cells are present.

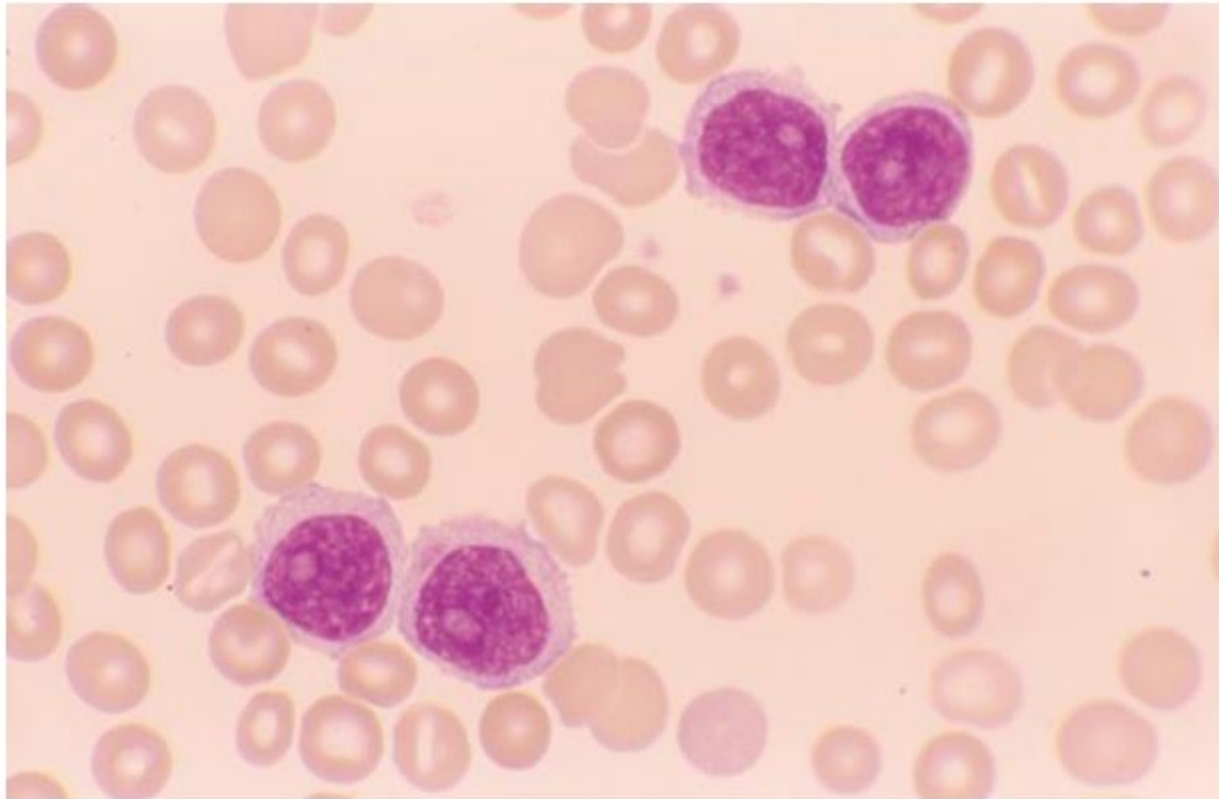

Figure 16–5 Prolymphocytic leukemia.

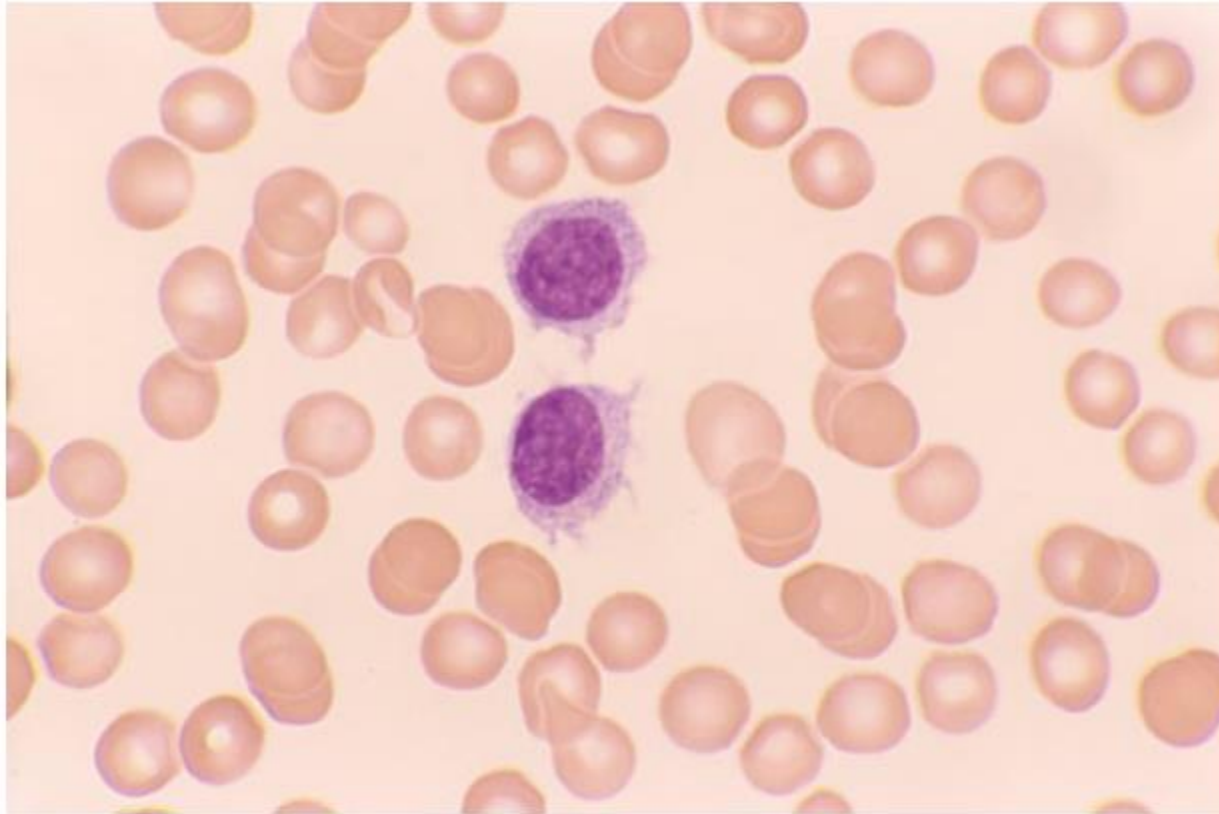

Figure 16–3 Hairy cell leukemia. Lymphocytes with filamentous cytoplasmic projections.

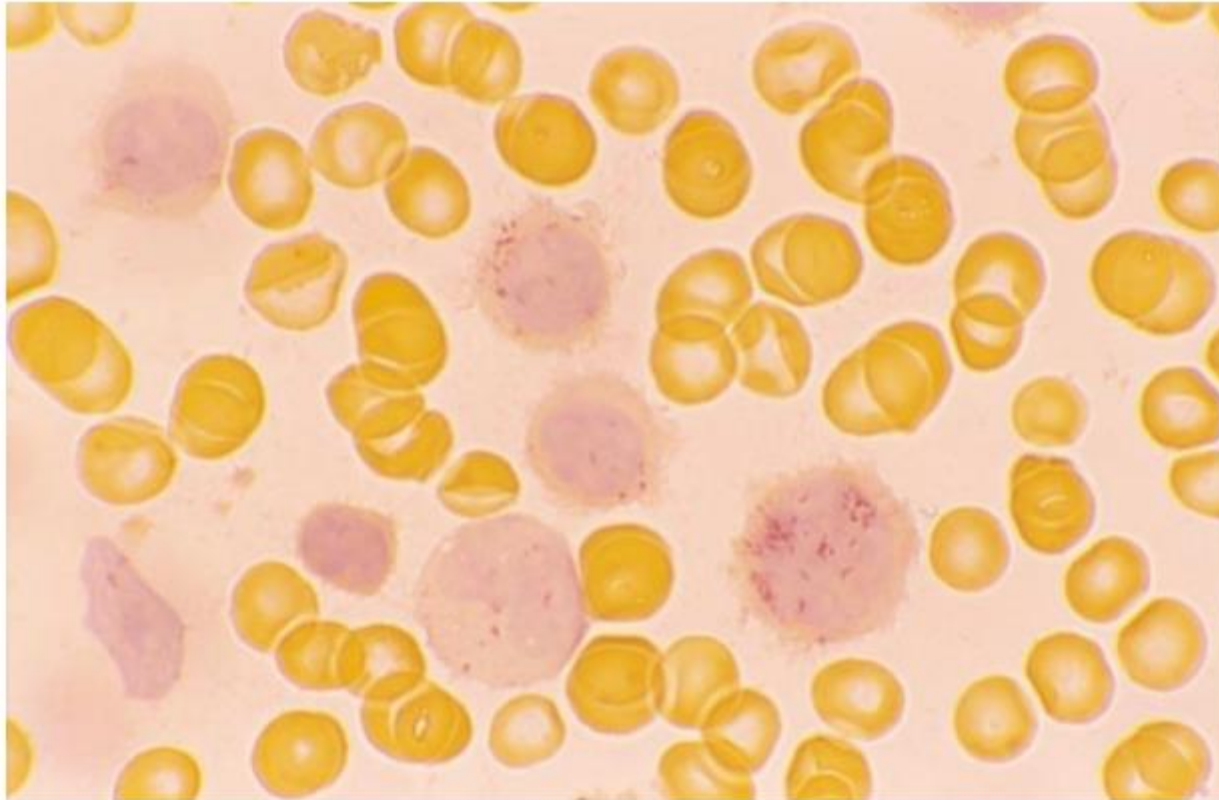

Figure 16–4 Hairy cell leukemia, TRAP stain. Acid phosphatase reaction after incubation with tartaric acid. Granular staining is seen in the lymphocytes.

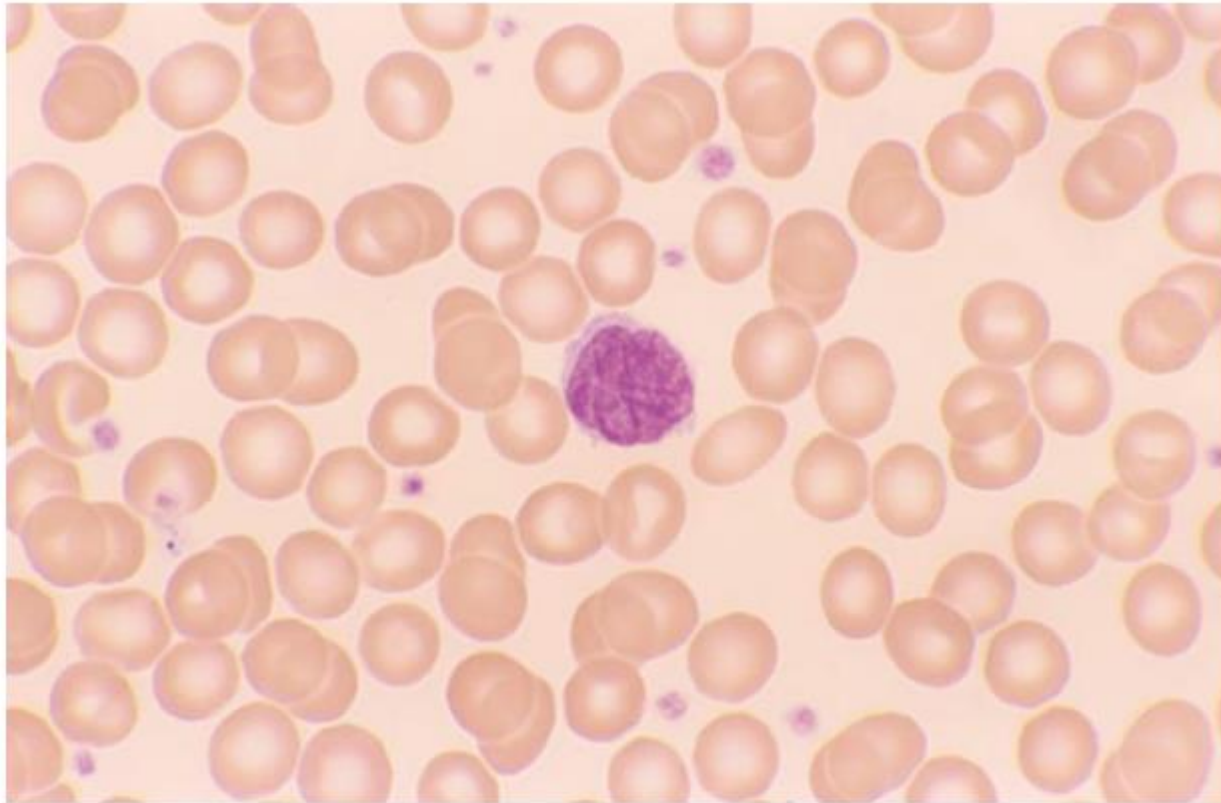

Figure 16–6 Sézary cell. Note the prominent nuclear grooves.

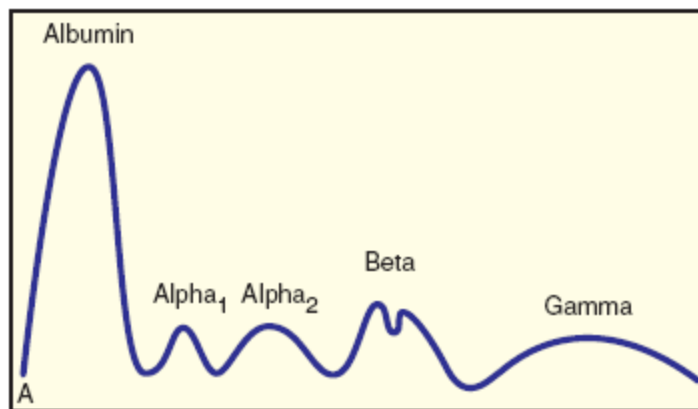

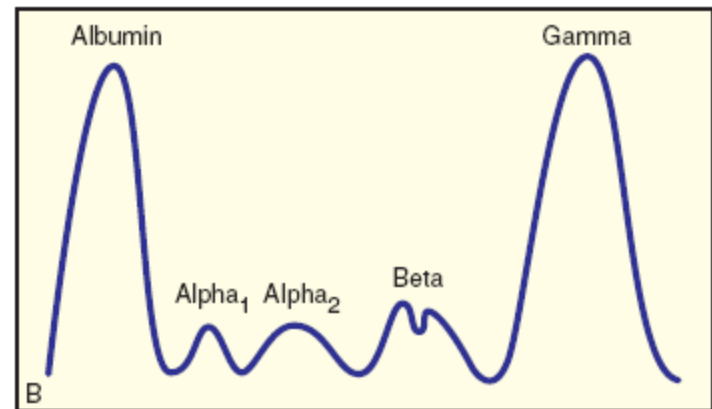

Figure 13.6 Serum protein electrophoresis showing patterns of (A) normal serum and (B) serum from patient with multiple myeloma; note the monoclonal spike in the gamma

Pathophysiology in Multiple Myeloma

Disease and clinical symptoms in multiple myeloma follow along three distinct pathways:

1. Acceleration of plasma cells in the bone marrow
2. Activation of bone resorption factors or osteoclasts
3. Production of an abnormal monoclonal protein

Table 13.5 • A Simplified list of Chromosomal Aberrations in Multiple Myeloma

- 13q14 deletions
- 14q32
- t(11:14)(q13:q32)
- t(4:14)

Table 13.6 • Laboratory Findings of Multiple Myeloma

- Pancytopenia
- N/N anemia
- ↑ ESR
- ↑ Calcium
- ↑ Urine protein
- ↑ Uric acid
- Abnormal serum electrophoresis



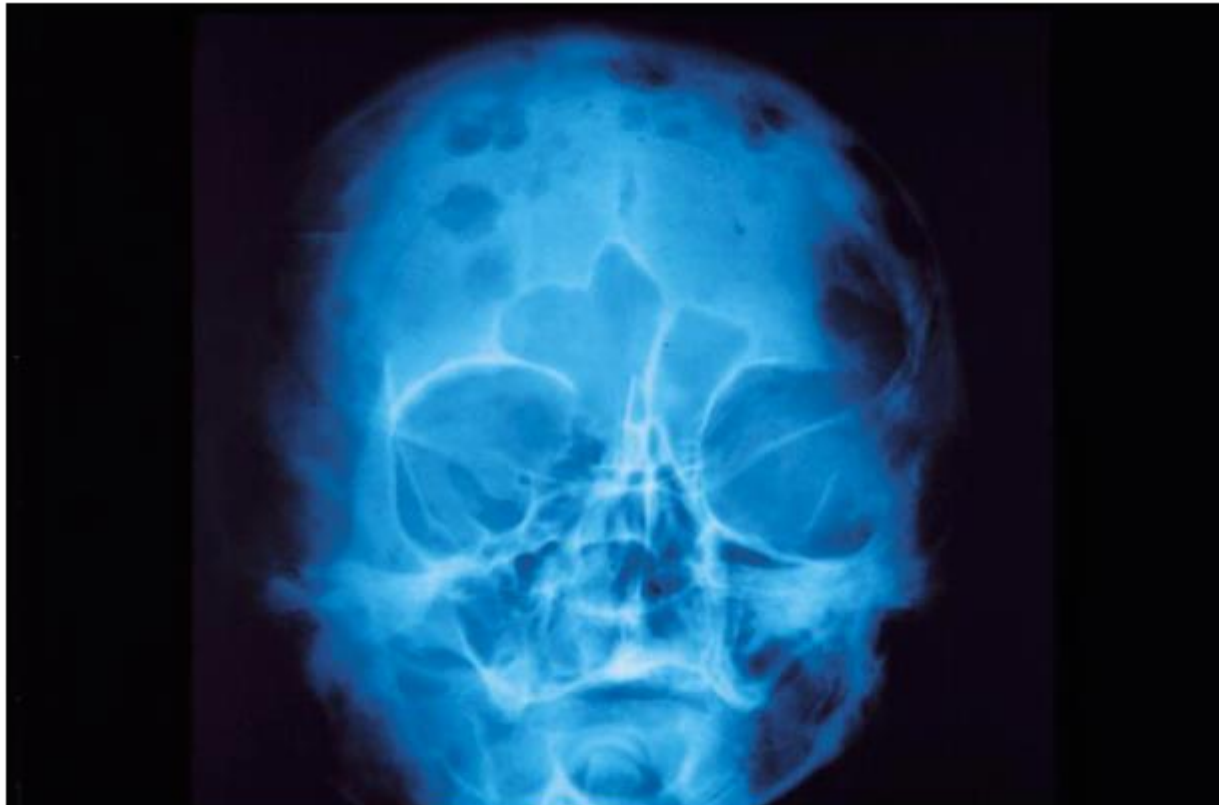

Figure 18–1 Multiple myeloma skull radiograph. Multiple osteolytic lesions are present.

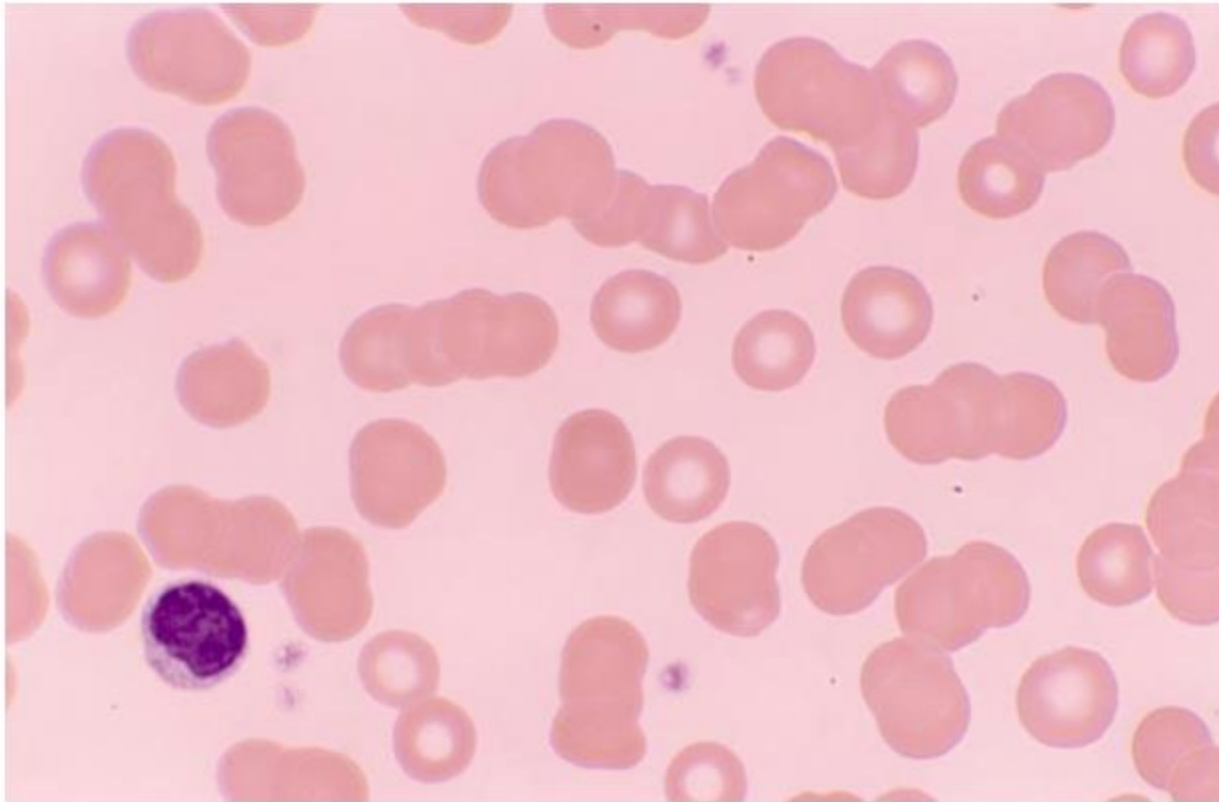

Figure 18-4 Multiple myeloma blood smear. Rouleaux formation.

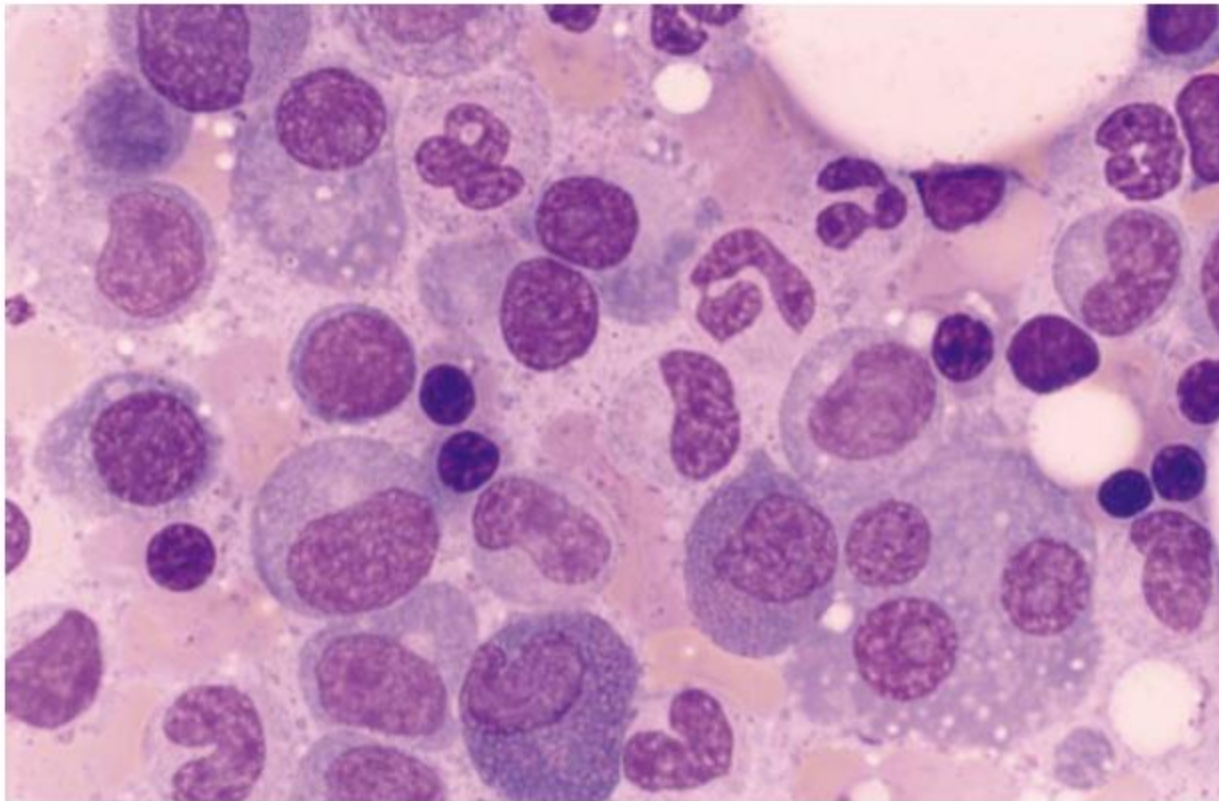

Figure 18–3 Multiple myeloma bone marrow aspirate. Numerous plasma cells, many of which have prominent nucleoli (normal plasma cells lack nucleoli), are present.

Table 32-18 Diagnostic Criteria for Plasma Cell Myeloma and for Monoclonal Gammopathy of Undetermined Significance (MGUS), Indolent and Smoldering Myeloma

Major criteria for plasma cell myeloma	Minor criteria for plasma cell myeloma
A. Marrow plasmacytosis (> 30%)	1. Marrow plasmacytosis (10–30%)
B. Plasmacytoma on biopsy	2. M-component: present but less than for C
C. M-component Serum: IgG > 3.5 g/dL, IgA > 2 g/dL Urine: > 1 g/24 h of Bence-Jones (BJ) protein	3. Lytic bone lesions 4. Reduced normal immunoglobulins (< 50% normal): IgG < 600 mg/dL, IgA < 100 mg/dL, IgM < 50 mg/dL

Myeloma

One major and one minor criterion or three minor criteria which must include 1 and 2, in symptomatic patient

MGUS

M-component present, but less than myeloma levels

Marrow plasmacytosis < 10%

No lytic bone lesions

No myeloma-related symptoms

Smoldering myeloma

Same as MGUS except:

Serum M-component at myelomas levels

Marrow plasmacytosis 10–30%

Indolent myelomas

Same as myeloma except:

M-component: IgG < 7 g/dL, IgA < 5 g/dL

Rare bone lesions (≤ 3 lytic lesions), without compression fractures

Normal hemoglobin, serum calcium and creatinine

No infections

Table 13.7 • Overview of Major Malignant Lymphoproliferative Disorders

	CLL	HCL	HL	NHL	MM	WM
Predominant cell type*	Mature lymphocyte	Hairy cell	Reed-Sternberg cell (in node)	Lymphocyte Lymphocyte variations	Plasma cells in marrow	Plasmacytoid lymphs
Main symptoms	Fatigue Weight loss	Infections Bleeding	Enlarged lymph node	Painless, enlarged lymph node	Bone pain, thirst, fatigue	Bleeding, lymphadenopathy Dizziness, blurred vision
Significant lab findings	↑↑↑ WBC Peripheral smear shows 90% lymphs	TRAP + Pancytopenia	Variable presentations	Variable presentations	↑↑ Calcium, hyperviscosity (↑ ESR), monoclonal gammopathy (IgG-M spike), rouleaux	Monoclonal gammopathy (Ig M), hyperviscosity (ESR ↑) Rouleaux
Organ involvement	Enlarged lymph nodes	↑↑↑ Spleen	Possibly extranodal sites	Possible extranodal sites	Kidneys Bone marrow	Kidneys Bone marrow
Survival rate	Variable	Good	Good	Poor	Variable	Poor
Immunological markers	CD15, CD19, CD20, CD22	CD19, CD20, CD22, CD11c, D25, CD103	CD15	None	CD38	CD19, CD20, CD22

Table 14.3 • Factors Indicating Progression to Leukemia in MDS

- Disease is stable if there is little increase in marrow blast count and the original karyotype is unchanged.
- Progressive rise in blast count usually indicates transition to acute leukemia.
- Sudden change in karyotype that may progress into acute leukemia.
- Abnormal karyotype develops without subsequent increase in blasts; acute leukemia may or may not develop.

Directed by m. azad

TABLE 12-4

MANIFESTATIONS OF DYSPLASIA IN MYELOYDYSPLASTIC SYNDROMES

<i>Cell Lineage</i>	<i>Bone Marrow</i>	<i>Peripheral Blood</i>
Erythroid	<ul style="list-style-type: none"> ● Prominent erythroblast nucleoli ● Irregular normoblast nuclear contour ● Multiple normoblast nuclei ● Cytoplasmic outpouches in normoblasts ● Normoblast cytoplasmic vacuoles ● Delayed normoblast hemoglobinization ● Ringed sideroblasts ● Karyorrhexis ● Excessive numbers of myeloblasts 	<ul style="list-style-type: none"> ● Basophilic stippling ● Nucleated red blood cells ● Macroerythrocytes ● Howell-Jolly bodies
Myeloid	<ul style="list-style-type: none"> ● Prominent nucleoli in myeloblasts and promyelocytes ● Irregular nuclear contour in myeloblasts and promyelocytes ● Few specific granules in metamyelocytes ● Mixed eosinophilic and basophilic granules in cells at the myelocyte and metamyelocyte stages ● Karyorrhexis 	<ul style="list-style-type: none"> ● Pseudo-Pelger-Huet cells ● Hypogranulated neutrophils
Megakaryocytic	<ul style="list-style-type: none"> ● Micro-megakaryocytes 	<ul style="list-style-type: none"> ● Giant platelets

Table 32-13 Key Features of the Major Myelodysplastic Syndromes

Disorder	Demographics	Laboratory features, morphology	Cytogenetics	Prognosis
Refractory anemia (RA)	Over age 50	PB with anemia, reticulocytopenia, blasts < 1%. BM with erythroid hyperplasia and/or dyspoiesis, < 5% blasts.	Rare abnormalities	Good, > 5 years; 6% progress to AML
Refractory anemia with ringed sideroblasts (RARS)	Over age 50	Similar to RA, ≥ 15% ringed sideroblasts in BM	Rare abnormalities	Good, > 5 years, with ≤ 2% to AML
Refractory cytopenia with multilineage dysplasia (RCMD)	Over age 50	PB with cytopenias of ≥ 2 cell lines, < 1% blasts, < 1 × 10 ⁹ /L monocytes. BM with dysplasia of ≥ 10% of precursors of ≥ 2 cell lines, < 5% blasts	+8, -7, del(7q), -5, others in up to 50%	33 months, 11% to AML
Refractory anemia with excess blasts (RAEB)	Over age 50	RAEB-1: PB with cytopenias of ≥ 2 cell lines, < 5% blasts, < 1 × 10 ⁹ /L monocytes. BM with hypercellularity, dyspoiesis, 5-9% blasts without Auer rods	+8, -5, del(5q), -7, del(7q), del(20q)	RAEB-1: < 2 years with 25% to AML
		RAEB-2: Similar to RAEB-1, but also PB with > 5% blasts, or 10-19% BM blasts, or Auer rods		RAEB-2: < 2 years with 33% to AML
5q- Syndrome	Middle-aged-older females	PB with thrombocytosis, < 5% blasts. BM with increased, hypolobated megakaryocytes, < 5% blasts	5q- is sole abnormality	Good

PB = peripheral blood; BM = bone marrow.

Cytogenetic Abnormalities in Myelodysplastic Syndromes

<i>Alteration</i>	<i>Prognostic significance^a</i>
5q ^{-b}	Favorable
-5, -7, or 7q-	Adverse
+8	Adverse
20q-	Neutral
11q-	Neutral
-Y	Neutral
-17 or 17p-	Adverse
Translocation of 3q26	Adverse
Translocation of 11q23	Adverse
Multiple	Adverse

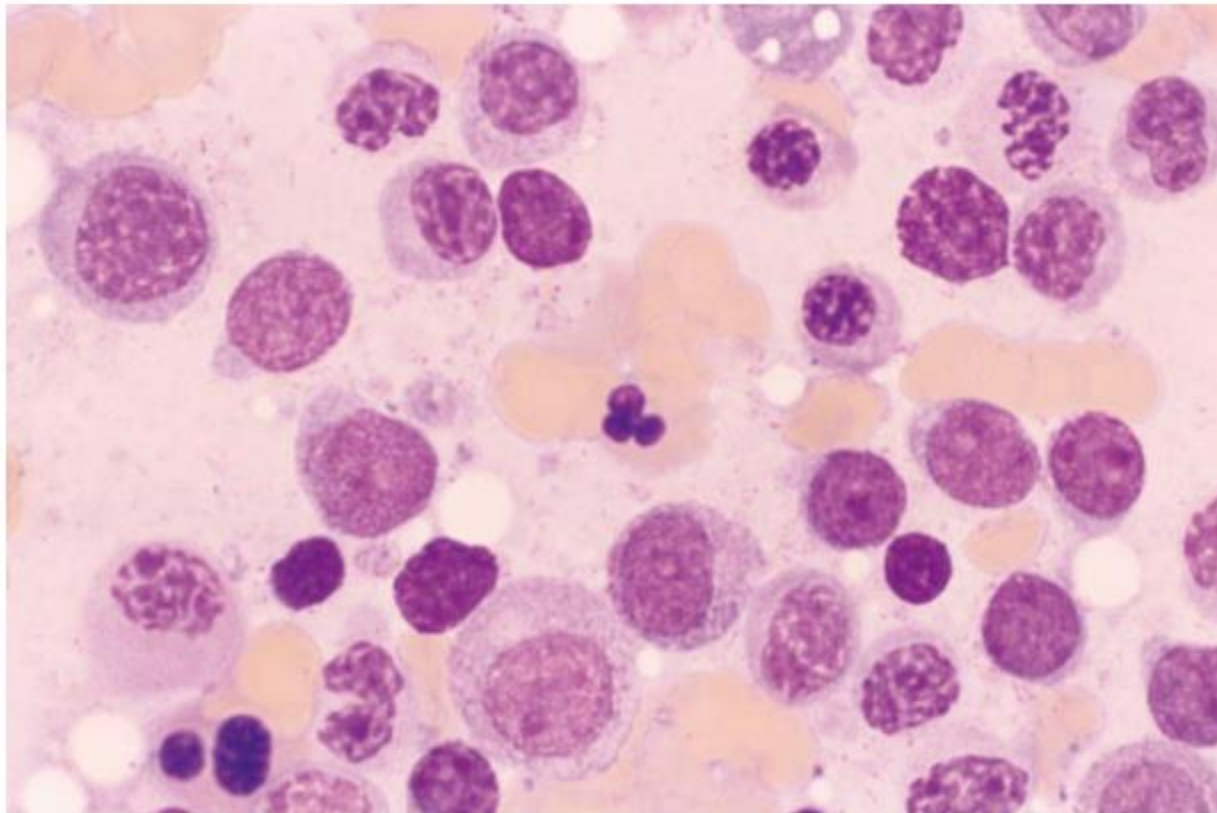

Figure 15-2 Myelodysplasia bone marrow aspirate. Abnormal erythroid precursor with multilobated nucleus.

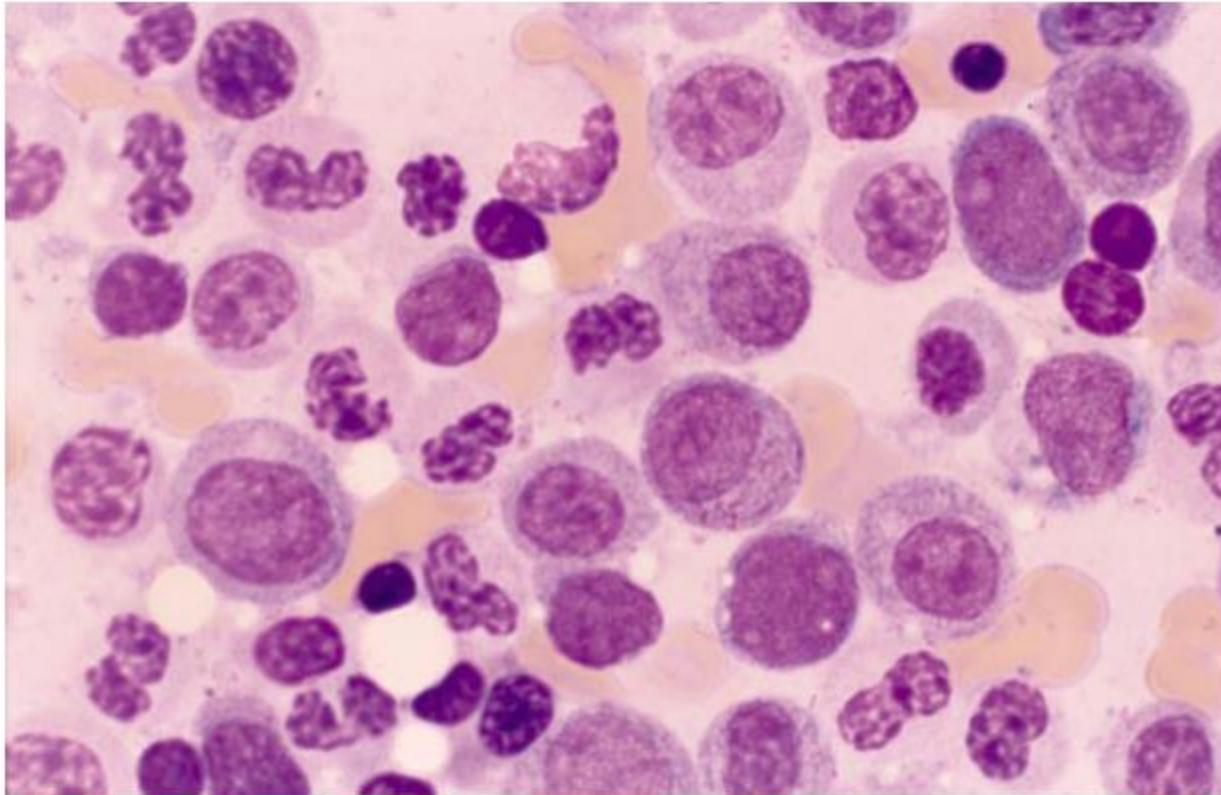

Figure 15-3 Myelodysplasia bone marrow aspirate. Hypogranular hyposegmented neutrophils.

Table 17-1

Hodgkin's Disease versus the Non-Hodgkin's Lymphomas

Hodgkin's Disease	Non-Hodgkin's Lymphomas
Orderly contiguous spread	Noncontiguous, widely disseminated spread
Predominant central and axial lymph node involvement; rare peripheral node involvement	Frequent involvement of both central and axial and peripheral lymph nodes
Mesenteric nodes and Waldeyer's ring involved seldom or late	Frequent involvement of mesenteric nodes and Waldeyer's ring
Extranodal presentation rare	Extranodal presentation not uncommon

Table 32–17 Key Features of the Major Mature B Cell Neoplasms

Lymphoma	Demographics, clinical and laboratory presentation	Morphology	Cell surface markers		Cytogenetics
			Positive	Negative	
CLL/SLL	M > F, over 60 years. Insidious onset of fatigue, lymphadenopathy, WBC > 30K, anemia, thrombocytopenia, occasionally AIHA	Monomorphic, small lymphocytes with slight–moderate cytoplasm, condensed chromatin	CD5, 19, 20, 23, 79a, dim slg	CD10, 22, Bcl-6	+12, del(13q14), del(11q22-23), Ig rearrangement
B cell PLL	M >> F, mean age 65 years. Massive splenomegaly, minimal lymphadenopathy, WBC > 100K	Prolymphocytes ≥ 55% with large vesicular nucleus, condensed chromatin, moderate cytoplasm	CD19, 20, bright slg	Often CD5, 23 negative	del(11q23), del(13q14), Ig rearrangement
Hairy cell leukemia	M > F, median age 50 years. Insidious onset with splenomegaly, monocytopenia	Medium-sized cells with round–oval nuclei, reticular chromatin, frayed cytoplasmic borders	CD 19, 20, 22, 79a, 103, 25, 11c	CD5, 10, 23	Ig rearrangement
Lymphoplasmacytic lymphoma	M = F, mean age 63. BM, nodal and splenic involvement, and frequent IgM paraprotein with hyperviscosity (WM) causing decreased visual acuity, risk for CVA, neuropathies	Plasmacytoid lymphocytes and plasma cells with PAS-positive inclusions (Dutcher bodies)	CD19, 20, 22, 38, 79a, bright slgM, clgM	CD5, 10, 23	t(9;14)(p13;q32)
Alpha heavy chain disease	Younger adults in poorer Mediterranean communities with malabsorption, diarrhea	Lymphoplasmacytic infiltrate of intestinal mucosa	NA	NA	NA
MALT lymphoma	F > M, median age 61. Indolent course involving stomach, other GI sites. Associated with antecedent autoimmune disease (SS, Hashimoto's) or <i>H. pylori</i> infection	Lymphoepithelial lesions with small lymphocytes, centrocytes, monocytoid lymphocytes and reactive germinal centers	CD19, 20, 22, 79a, slg, bcl-2	CD5, 10, 23, bcl-6	+3, t(11;18)(q21;q21)
Follicular lymphoma	F > M, median age 59 years. Peripheral lymphadenopathy dominates, with central adenopathy, BM and splenic involvement frequent	Follicle-like structures with small, cleaved lymphocytes and varying numbers of larger centroblasts which allow for cytologic grading	CD19, 20, 22, 23, 79a, 10, bcl-2, bcl-6	CD5, 43	t(14;18)(q32;q21)

Table 32–17 Key Features of the Major Mature B Cell Neoplasms

Lymphoma	Demographics, clinical and laboratory presentation	Morphology	Cell surface markers		Cytogenetics
			Positive	Negative	
Mantle cell lymphoma	M > F, median age 60 years. Lymphadenopathy, marked splenomegaly, BM involvement. Aggressive course	Atrophic germinal centers, prominent mantle zones, monomorphic cells with small–medium nuclei	CD19, 20, 22, 5, 43, bcl-2, cyclin D1	CD10, 23, bcl-6	t(11;14)(q13;q32)
Diffuse large B cell lymphoma	M > F, all ages, associated with HIV. Nodal and extranodal sites, CNS. Aggressive course	Diffuse infiltrate of variably large B cells, sometimes with centroblastic or <i>immunoblastic morphology</i>	CDCd19, 20, 22, 79a, slg. Occasionally CD30 (anaplastic variant)	CD5 (usually), 23	t(14;18) in 20–30%, 3q27 abnormality in up to 30%, complex abnormality
Mediastinal large B cell lymphoma	F > M, young–middle-aged adults. Airway compression, superior vena cava syndrome	Sclerotic lesions with clear, multilobated or RS-like cells	CD45, 19, 20	CD5, 10	Ig rearrangement
Primary effusion lymphoma	Rare, associated with HHV-8 in immunosuppressed, younger male homosexuals. Pleural effusion	Immunoblastic or anaplastic cells	CD19, 20, 79a, often CD30, 38, 138	slg, clg	Ig, occasionally TCR rearrangement
Burkitt lymphoma	1. Endemic: children in Africa, jaw mass, M > F 2. Sporadic: children–young adults, worldwide, M > F, abdominal organs 3. Immunodeficiency-associated: HIV patients	Uniform cells with round–oval nuclei, multiple nucleoli, high mitotic rate	CD19, 2, 20, 79a, slg, often CD10	TdT	t(8;14)(q24;q32)

WM = Waldenström's macroglobulinemia; PAS = periodic acid–Schiff; SS = Sjögren's syndrome; RS = Reed–Sternberg.

Table 32–20 Key Features of the Major Mature T and NK Cell Neoplasms

Lymphoma	Demographics, clinical and laboratory presentation	Morphology	Cell Surface Markers		Gene Rearrangements
			Positive	Negative	
T cell PLL	M > F, median age 69 years. Lymphocytosis $> 100 \times 10^3$, anemia, thrombocytopenia, HSM, skin lesions	Prolymphocyte with prominent nucleoli, perinuclear chromatin, abundant cytoplasm	CD7; CD4 (60%), CD4/8 (25%), CD8 (15%)		TCR α - β , inv(14)(q11;q32)
LGL leukemia	Median age 63. Neutropenia causing infections, anemia, mild lymphocytosis, LGL $> 2 \times 10^3$	Moderately sized cell with condensed chromatin, abundant pale blue cytoplasm, azurophilic granules	CD3, 8, 57, TCR α - β Some variants are CD4+ or CD4/8+ or CD4/8–	CD4	TCR γ , β
Aggressive NK cell leukemia	Asian teens–young adults. Constitutional symptoms, HSM, variable WBC	Variable, may resemble LGL cells or appear blastic	cCD3 ϵ , 2, 56	sCD3, 57	Clonal episomal EBV, del(6)(q21;q25)
Adult T cell leukemia-lymphoma	Associated with HTLV-1, frequent in Japan, Caribbean, central Africa. Acute variant with skin, lymph node involvement, hypercalcemia	Moderately large, blastic cells with convoluted nuclei (floret cells), agranular, basophilic cytoplasm	CD 2, 3, 5, 25, often CD30	CD4, 7	TCR genes
Extranodal NK/T cell lymphoma, nasal type	M > F, Latin America and Asia. Massive nasopharyngeal destruction. EBV associated	Polymorphic lymphoid cells, often angiocentric or angioinvasive, with mucosal ulceration	CD2, 56, cCD3 ϵ	CD4, 8, 5, 16, 56	Clonal episomal EBV
Mycosis fungoides/Sézary syndrome (SS)	M > F, middle-age–older. Dermatitis progressing to ulcerated lesions. PB blood involvement in SS	Dermal band-like infiltrates of lymphocytes with cerebriform nuclei, microabscesses	CD2, 3, 4	CD7, 8	TCR genes
Primary cutaneous CD30-positive	M > F, adults–elderly. Limited to skin lesions	Polymorphic lymphoid cells, some anaplastic	CD4, 30	Often CD2, 3, 5	TCR genes ALK-negative
Anaplastic large cell lymphoma	M \approx F, teens, young adults. Peripheral, abdominal adenopathy, extranodal and BM involvement, frequent B symptoms	Pleomorphic large cells, wreath-like nuclei, multiple nucleoli, abundant cytoplasm	CD30 (cytoplasmic and Golgi), CD2, 4	CD3, 5, 7, EBV	t(2;5)(p23;q35) Other variants involve 2p23

PLL = prolymphocytic leukemia; HSM = hepatosplenomegaly; LGL = large granular lymphocyte; EBV = Epstein–Barr virus; PB = peripheral blood; BM = bone marrow.

Table 32-21 Key Features of Hodgkin Lymphomas

Lymphoma	Demographics, clinical presentation	Morphology	Cell surface markers	Prognosis
Nodular, lymphocyte predominant	M > F, 30-50 years, with peripheral lymphadenopathy	L&H cells with large, convoluted nuclei, vesicular chromatin, prominent nucleoli (popcorn cells) loosely aggregated in nodules	CD45, 20, 22, 79a; bcl-6	Good for stages I, II, Poor for advanced-stage disease
Nodular sclerosis	M = F, < 30 years with mediastinal mass, occasionally spleen or lung involvement, 40% have B symptoms, Most patients present with stage II disease	Broad bands of collagen, nodules of lymphoid tissue with 'lacunar cells' showing abundant pale cytoplasm, Classic HRS cells rare	CD15, 30	Fair-good
Mixed cellularity	M > F, median age 37 years, Peripheral lymphadenopathy common, \pm spleen, BM, B symptoms common, Patients often stage III or IV	Classic HRS cells with large, mono-, bi- or multinucleation, prominent nucleoli found in mixture of lymphocytes, plasma cells, eosinophils, histiocytes	CD15, 30	Fair-good
Lymphocyte depletion	M > F, median age 37 years, May present as acute febrile illness with pancytopenia, BM, visceral organ involvement, B symptoms, advanced stage common, Associated with HIV	Classic HRS cells common with paucity of background lymphocytes, Pleomorphic HRS cells mimic a sarcoma	CD15, 30	Fair-good stage for stage when compared to other CHL, HIV patients have more aggressive course
Lymphocyte rich classical	M > F, older age, Peripheral lymphadenopathy, B symptoms rare, Most patients with stage I or II disease	Scattered classic HRS cells among numerous small lymphocytes, Nodular growth pattern	CD15, 30	Good

L&H = lymphocyte and histiocytic; HRS = Hodgkin Reed-Sternberg; BM = bone marrow; CHL = classical Hodgkin lymphoma.

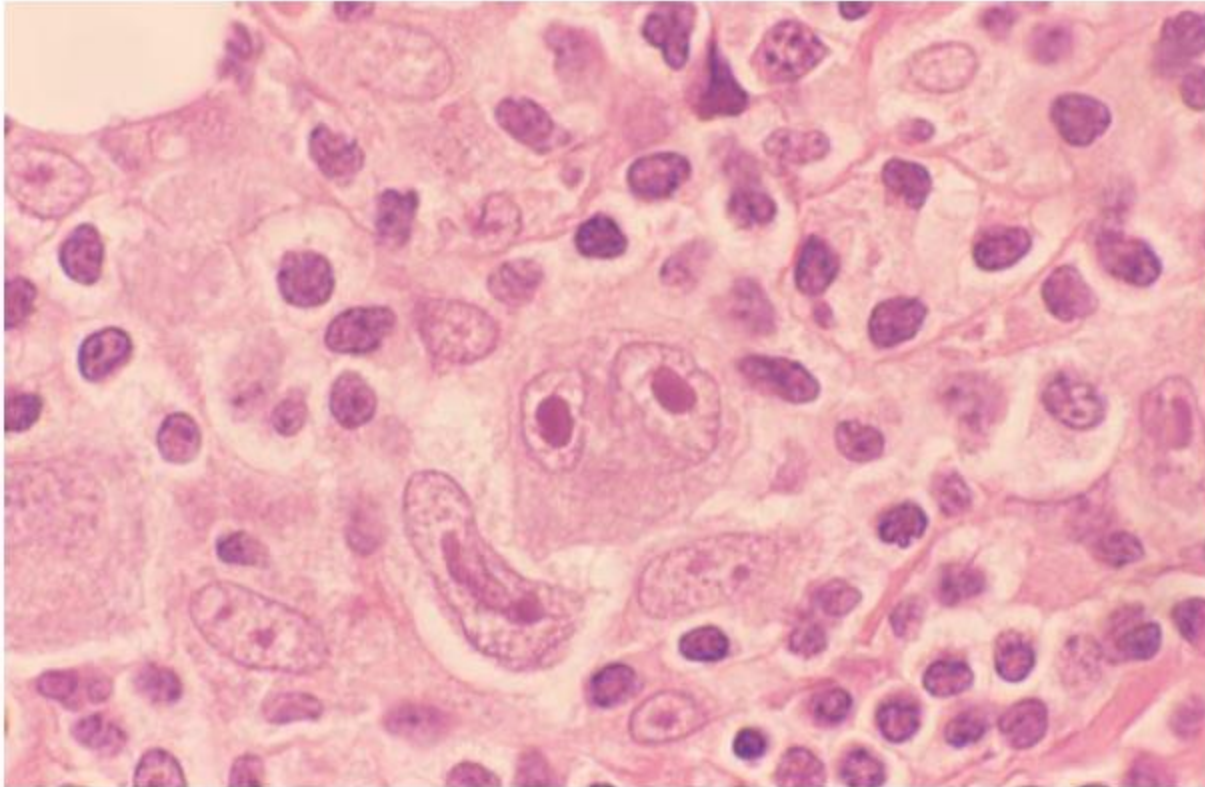

Figure 17-7 Hodgkin's disease: Reed-Sternberg cell. Large binucleate cell with prominent nucleoli in each nucleus.

Table 19–1

Hematologic Effects of HIV

Anemia

Leukopenia

Thrombocytopenia

Dysplastic changes in the bone marrow

Antiphospholipid antibodies

Thrombotic microangiopathy

(A) Stem cell transplantation. Harvested stem cells may be frozen and stored indefinitely. They may be 'processed', for example to concentrate CD34 cells or remove T cells. Procedures are available to 'purge' them of residual malignant cells (e.g. by use of monoclonal antibodies).

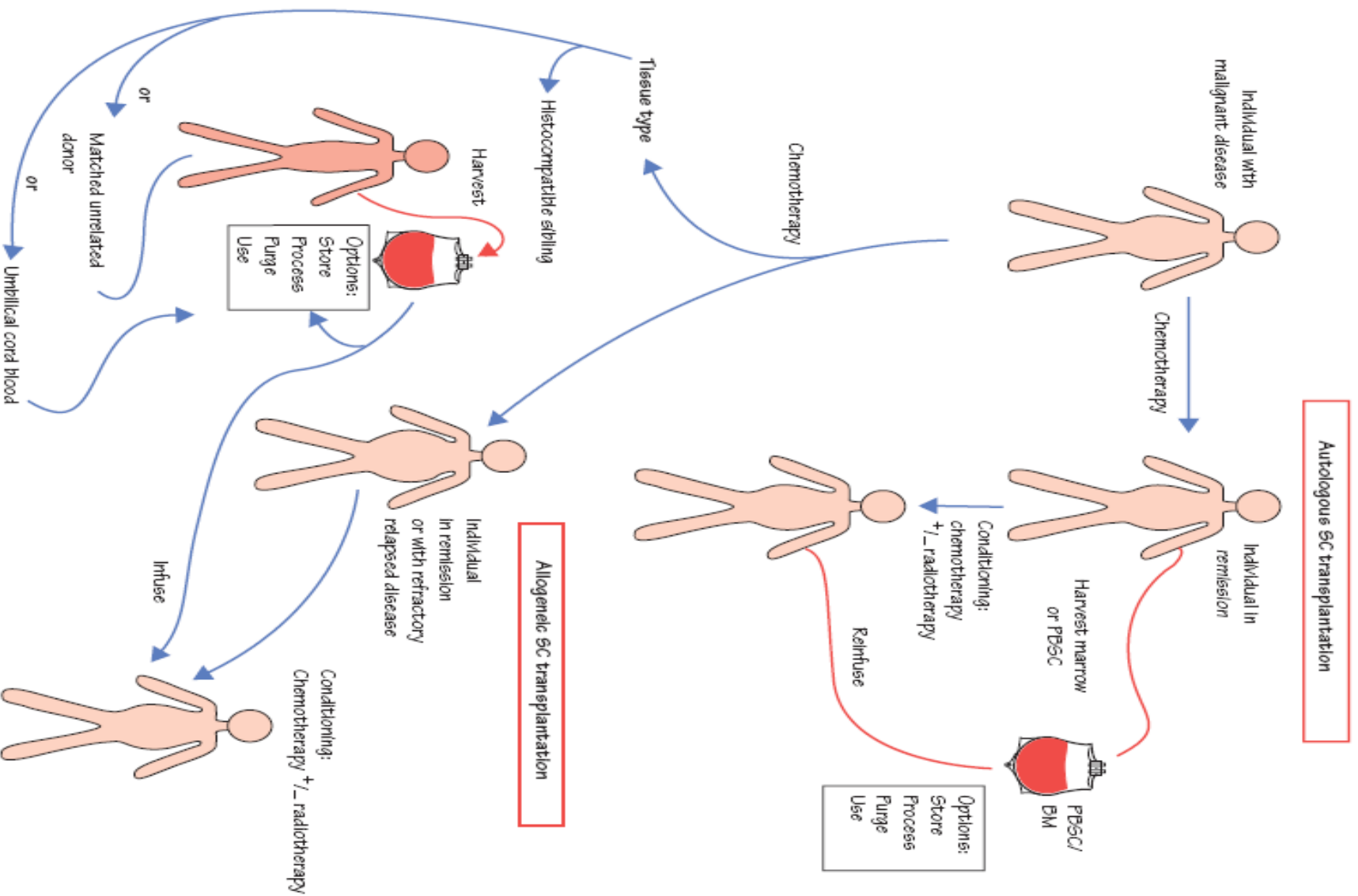

Table 42.1 Indications for stem cell transplantation.

Allogeneic	Autologous
Acute leukaemia	Selected patients
Standard/poor risk AML in first remission	Multiple myeloma
AML in second remission	Lymphoma
Poor risk childhood or adult ALL in first remission	Acute leukaemia
ALL in second remission	Autoimmune disease e.g. scleroderma
Chronic or accelerated phase CML	
Severe aplastic anaemia	
Selected patients	
Myelodysplasia	
Lymphoma	
Myeloma	
Chronic lymphocytic leukaemia	
Thalassaemia major, sickle cell disease	
Severe inherited metabolic diseases, e.g. adenosine deaminase deficiency, Hurler's syndrome	
ALL, acute lymphoblastic leukaemia; AML, acute myeloid leukaemia; CML, chronic myeloid leukaemia.	

Leukopoiesis and Leukopoietic Function

Summary Points

- The myeloid:erythroid ratio (M:E) is 4:1.
- Segmented neutrophils are held in the marginating pool for 7 to 10 days before release to circulation.
- The white cell series in order of least mature to most mature is myeloblast, promyelocyte, myelocyte, metamyelocyte, band, and segmented neutrophils.
- Cell identification is based on cell size, N:C ratio, presence or absence of granules, presence or absence of nucleoli, chromatin pattern, and texture of cytoplasm.
- The marginating pool designates those white cells located along the vessel endothelium.
- The circulating pool designates those white cells present in the bloodstream.
- Lymphocytes originate not only from the bone marrow but also from the thymus and the lymphatic system.
- The bone marrow and the thymus are the primary lymphoid organs.
- Spleen, lymph nodes, Peyer's patches, and the tonsils are the secondary lymphoid organs.
- The lymphatic system plays an important role in blood filtration, fluid balance, antibody generation, and lymphopoiesis.
- T cells represent 60% to 80% of the total lymphocyte count.
- B cells represent 10% to 20% of the total lymphocyte count.
- T helper and T cytotoxic/suppressor cells are essential in cell-mediated immunity.
- B cells support humoral immunity, which is antibody production by plasma cells.
- Absolute counts are derived from the total white counts multiplied by the relative percentage of a particular cell in the differential.

Abnormalities of White Cells: Quantitative, Qualitative, and the Lipid Storage Diseases

Summary Points

- Infections and inflammation will increase the number of neutrophils in the peripheral smear.
- Leukocytosis means an increase in white count.
- Eosinophils will be increased in skin diseases, parasitic infections, and transplant rejection.
- A left shift signifies that younger white cells will appear in the peripheral smear such as occasional metamyelocytes, many bands, and segmented neutrophils.
- Leukemoid reaction is an exaggerated response to infection or inflammation.
- In the leukoerythroblastic picture, young white cells, young red cells, and abnormal platelets will be seen.
- Phagocytosis is a process by which bacteria and other infectious agents are recognized and destroyed by neutrophils and monocytes.
- Toxic changes in white cells are observed as toxic granulation, toxic vacuolization, and Döhle bodies.
- Hereditary white cell disorders include May-Hegglin anomaly, Pelger-Huët anomaly, and Chediak-Higashi syndrome.
- Pelger-Huët anomaly is a hyposegmentation disorder in which the lobes of the segmented neutrophils are peanut shaped or bilobed.
- A hypersegmented nucleus, five lobes or more, is seen in megaloblastic disorders.
- Chediak-Higashi syndrome is a rare autosomal disorder of neutrophilic granules.
- Human ehrlichiosis represents a group of tick-borne diseases caused by *Rickettsia Ehrlichia chafeensis* and *Ehrlichia phagocytophilia*. Inclusions may be seen in the granulocytes and monocytes in the bone marrow.
- Reactive lymphocytes are lymphocytes transformed by viral infections or other disorders.
- Reactive lymphocytes are characterized by abundant basophilic cytoplasm, a lower N:C ratio, and clumped chromatin material.
- Infectious mononucleosis is caused by the Epstein-Barr virus, and patients show low-grade fever, sore throat, swollen glands, anorexia, and headache.
- Individuals with AIDS show a pancytopenia and a reversal in CD4 and CD8.
- Bacteria may appear intracellularly in neutrophils or may appear within the peripheral smear.
- Lipid storage diseases represent a group of inherited disorders in which a key metabolic enzyme is missing or inactive.
- Gaucher's disease and Niemann-Pick disease are lipid storage disorders showing large histiocytic-like cells in the bone marrow.

Acute Leukemias

Summary Points

- Leukemia is caused by the mutation of the bone marrow pluripotent stem cells.
- Individuals with acute leukemia will present with variable white counts, anemia, and platelet counts.
- When blasts cells accumulate in the bone marrow and peripheral smear, the leukemia is classified as acute.
- Hepatosplenomegaly or lymphadenopathy is more prominent in chronic leukemias than in acute leukemias.
- According to the WHO, the peripheral smear must contain 20% myeloblasts or greater for a diagnosis of acute leukemia.
- Skin infiltration is characteristic of monocytic leukemias; extramedullary hematopoiesis is common in monocytic or myelomonocytic leukemias.
- Headache, blindness, and other neurological complications are indicative of blast cells crossing the blood-brain barrier.
- Cytochemical staining can assist in the diagnosis of acute leukemias based on staining patterns.
- Auer rods are composed of fused primary granules and may be present in myeloblasts.
- Immunophenotyping can help to classify the clone of leukemic cells by using monoclonal antibodies in flow cytometry or immunohistochemistry procedures.

- Cytogenetic abnormalities such as translocation and deletion are an important prognostic feature of many acute leukemias.
- Acute promyelocytic leukemia is associated with disseminated intravascular coagulation.
- Treatment with cytotoxic chemotherapy and/or radiation therapy is associated with the development of acute leukemia and myelodysplastic syndrome.
- Acute myelocytic leukemia with maturation of the most common acute myelocytic leukemias.
- Acute lymphoblastic leukemia is the leukemia of childhood with highest incidence between the ages of 2 and 6 years.
- Acute lymphoblastic leukemia accounts for 76% of all leukemias diagnosed in children younger than 13 years.
- Children with Down syndrome have an increased risk of leukemia.
- Lymphoblasts will frequently cross the blood-brain barrier, causing neurological involvement.
- In the pediatric age group, children with acute lymphoblastic leukemia have an overall complete remission rate of close to 95%.

Chronic Myeloproliferative Disorders

Summary Points

- Chronic myeloproliferative disorders (CMPDs) are caused by abnormal stem cells that lead to unchecked autonomous proliferation of one or more cell lines.
- The most common CMPDs are chronic granulocytic leukemia, polycythemia vera (PV), myelofibrosis with myeloid metaplasia (MMM), and essential thrombocythemia (ET).
- The bone marrow in CMPDs may show hyperplasia or elements of fibrosis.
- Most of these disorders are seen in older adults and show a normochromic normocytic process.
- Individuals with chronic myelogenous leukemia (CML) show an extremely high white count, moderate anemia, and the entire spectrum of white cells in the peripheral smear.

- Ninety percent of CML individuals show the Philadelphia chromosome, which is a cytogenetic abnormality in which a small part of chromosome 9 is translocated to the broken arm of chromosome 22.
- A hybrid gene, *BCR-ABL*, is also manifested with Philadelphia chromosome, and this gene prevents natural cell death or apoptosis.
- In the accelerated phase of CML, a higher blast count may be present and eventually ends in blast crisis, all blasts in the bone marrow.
- PV is a clonal disorder of red cells in which the patient shows a pancytosis: high red count, high white count, and high platelet count.
- Patients with PV have symptoms related to hyperviscosity, including hypertension and vascular abnormalities.
- The leukocyte alkaline phosphatase score is usually elevated in PV and low in CML.
- Patients with PV must be distinguished from those with secondary or relative erythrocytosis.
- The major causes of death in patients with PV are hemorrhage and thrombosis.
- MMM is characterized by marrow fibrosis, extramedullary hematopoiesis, and the leukoerythroblastic blood smear.
- In patients with MMM, the accelerating fibrosis may contribute to leukopenia and thrombocytopenia.
- In 50% of patients with MMM, bone marrow aspirates are impossible because of increased fibrosis: the dry tap.
- MMM has the worst prognosis of all of the myeloproliferative disorders.
- ET is a clonal proliferation of megakaryocytes in the bone marrow.
- The peripheral count of patients with ET is extremely elevated, sometimes up to 1 million.
- The increased platelet count in ET can cause hemorrhagic and thrombotic episodes, including gastrointestinal bleeding, epistaxis, and transient ischemic attacks.
- Diagnosis for ET involves ruling out any other causes for reactive thrombocytosis other than the clonal proliferation of megakaryocytes.

Lymphoproliferative Disorders and Related Plasma Cell Disorders

Summary Points

- Lymphoproliferative disorders comprise the B and T lymphocytes in which there is a clonal malignant proliferation of either cell subset.
- Chronic lymphocytic leukemia (CLL) is a clonal proliferation of B lymphocytes that is seen in older patients and often discovered by accident.
- CLL shows an accumulation of mature lymphocytes in the bone marrow and eventually the lymph nodes, spleen, and peripheral blood.
- The white counts in CLL are extremely elevated and the M:E ratio is 10 to 20:1.
- Immune function is compromised in CLL, and 10% to 30% of individuals may experience autoimmune hemolytic anemia.
- Hairy cell leukemia (HCL) is a rare B-cell malignancy in which the cells have a lymphoid appearance but hair-like projections in the cytoplasm.
- Pancytopenia, splenomegaly, and dry tap are the key features of HCL.
- Sézary syndrome is the blood equivalent of cutaneous T-cell lymphoma that presents with a convoluted, cerebriform, ovoid nucleus.
- Multiple myeloma is a disorder of plasma cells that leads to a monoclonal gammopathy, bone involvement, and pancytopenia.
- Most of the abnormal proteins are an accumulation of IgG, which may lead to a hyperviscosity and rouleaux in the peripheral smear.
- Serum calcium is elevated in MM patients due to bone loss and increased distribution of calcium in the peripheral circulation.
- Bence-Jones protein may be seen in individuals with MM.
- Plasma cell leukemia is a complication of MM in which mature plasma cells are seen in increasing numbers in the peripheral circulation.
- Waldenstrom's macroglobulinemia is a rare disorder of plasma cells in which IgM is overproduced.
- Many of the symptoms of Waldenstrom's macroglobulinemia are related to hyperviscosity of the plasma, which accounts for coagulation abnormalities, rouleaux formation, and bleeding or thrombotic complications.
- Plasmapheresis, the therapeutic removal of plasma, may be used as a treatment to decrease the amount of abnormal IgM protein.

The Myelodysplastic Syndromes

Summary Points

- The myelodysplastic disorders (MDSs) are a group of clonal disorders characterized by refractory anemias and cytopenias of one or more cell lines. changes, nuclear bridging, macrocytes, and dimorphism.
- Dysgranulopoietic changes include abnormal granulation of mature cells, hypersegmentation, hyposegmentation, or complete lack of granulation.
- Dysthrombopoietic changes include micro-
- The bone marrow and peripheral smear will show dysplastic changes in white cells, red cells, and platelets over time.
- Dyserythropoietic changes include multinuclear red cell precursors, bizarre nuclear megakaryocytes, abnormal granulation, no granulation, and giant platelets.
- The blast count in the MDS is less than 20%.
- Weakness, infections, and easy bruising are some of the symptoms that patients with MDS may manifest.
- According to the World Health Organization, there are six classifications of MDSs.